Rytm zatokowy, bradykardia

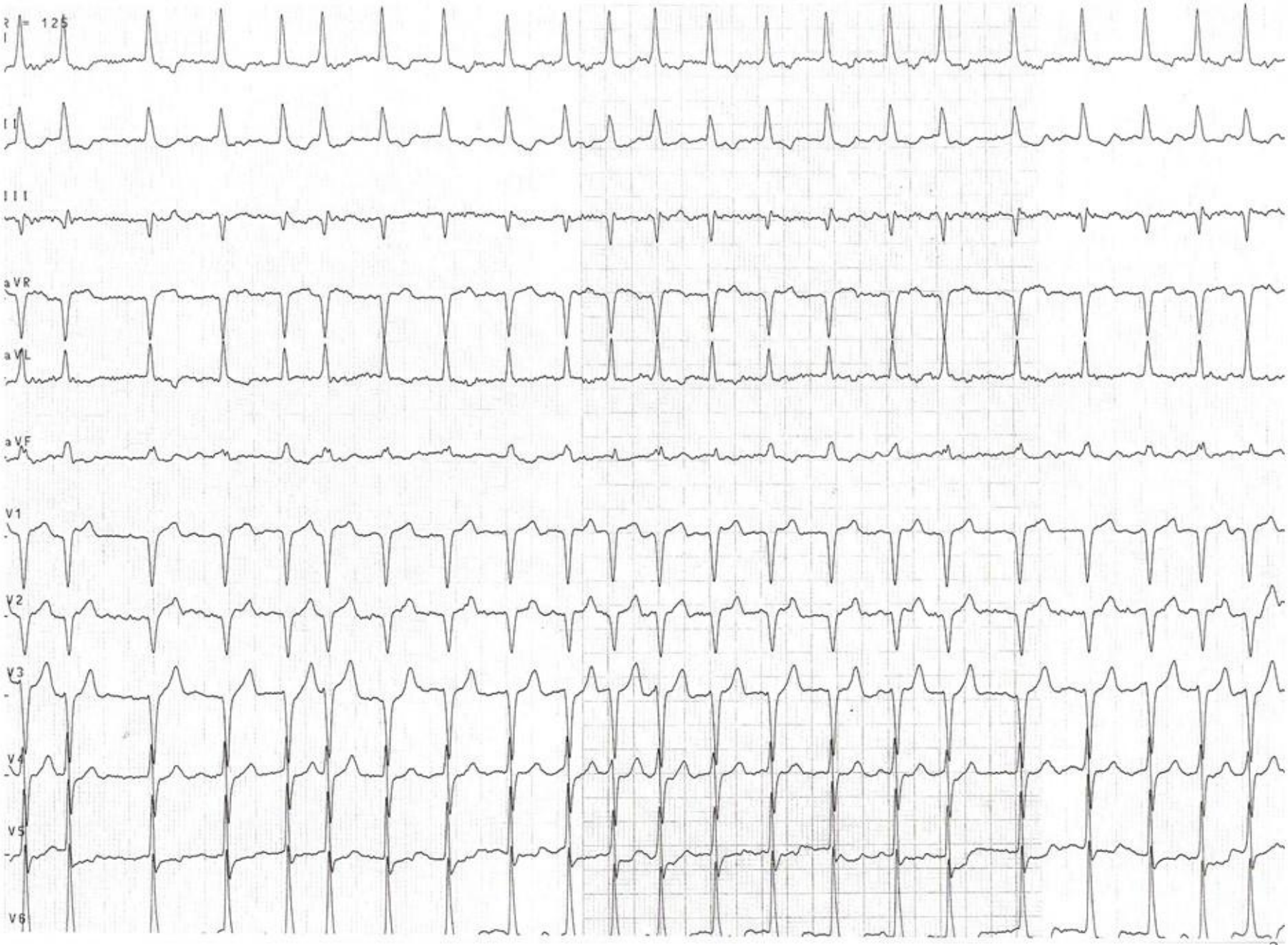

Migotanie przedsionków, niedokrwienie

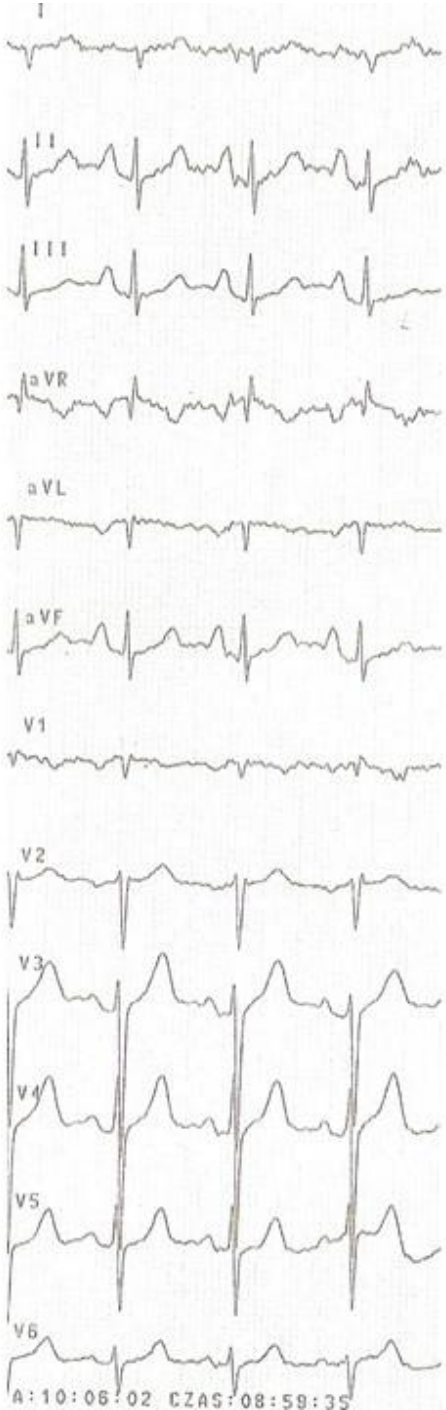

Rytm zatokowy, P pulmonale

Rytm z łącza p-k +
bradykardia wg prelekcji!

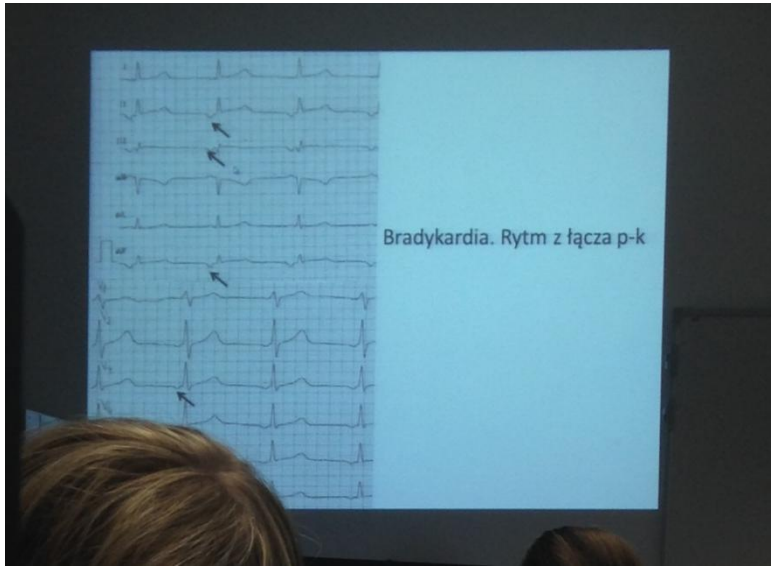

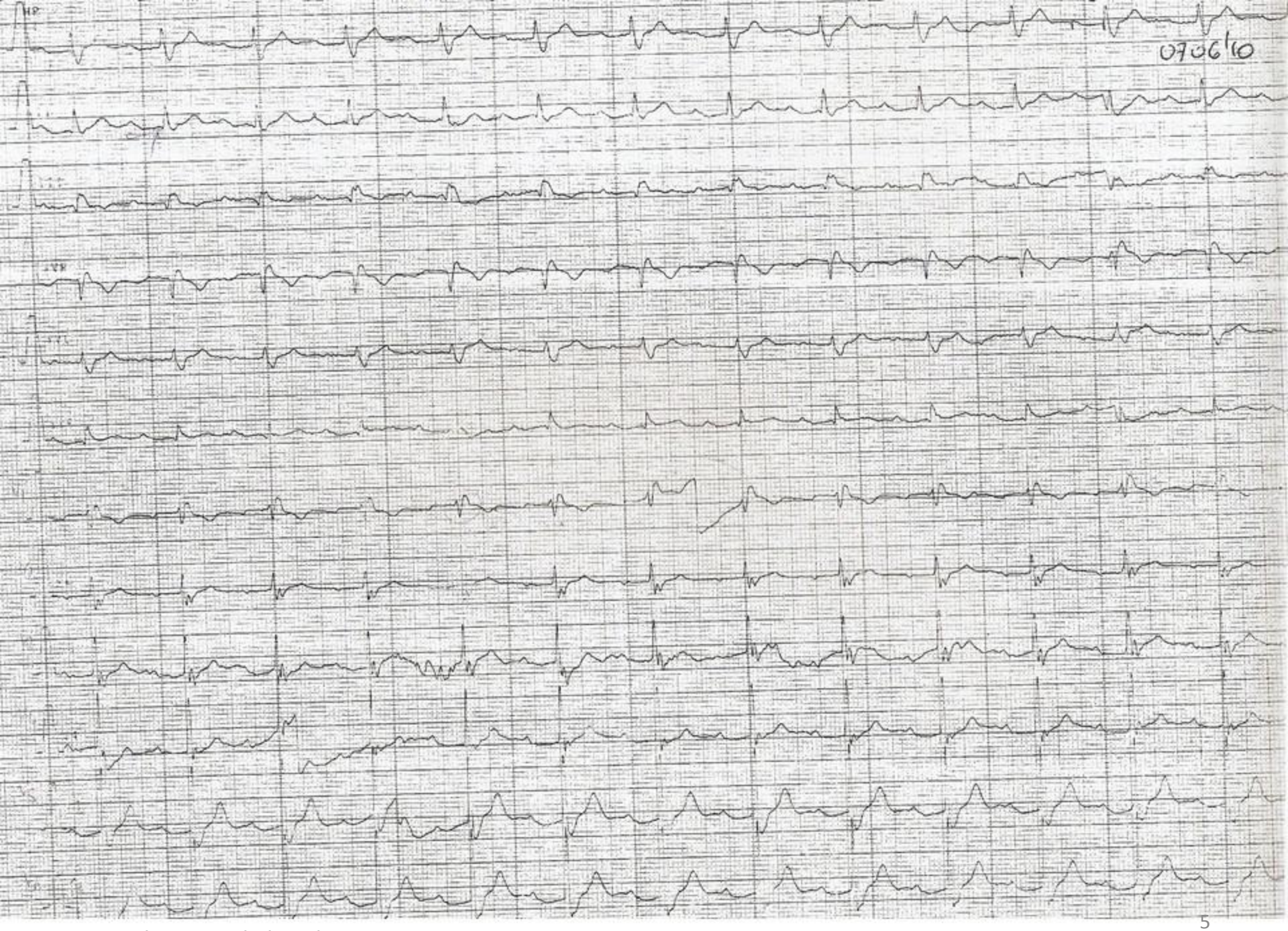

Rytm zatokowy, Blok p-k I stopnia, RBBB

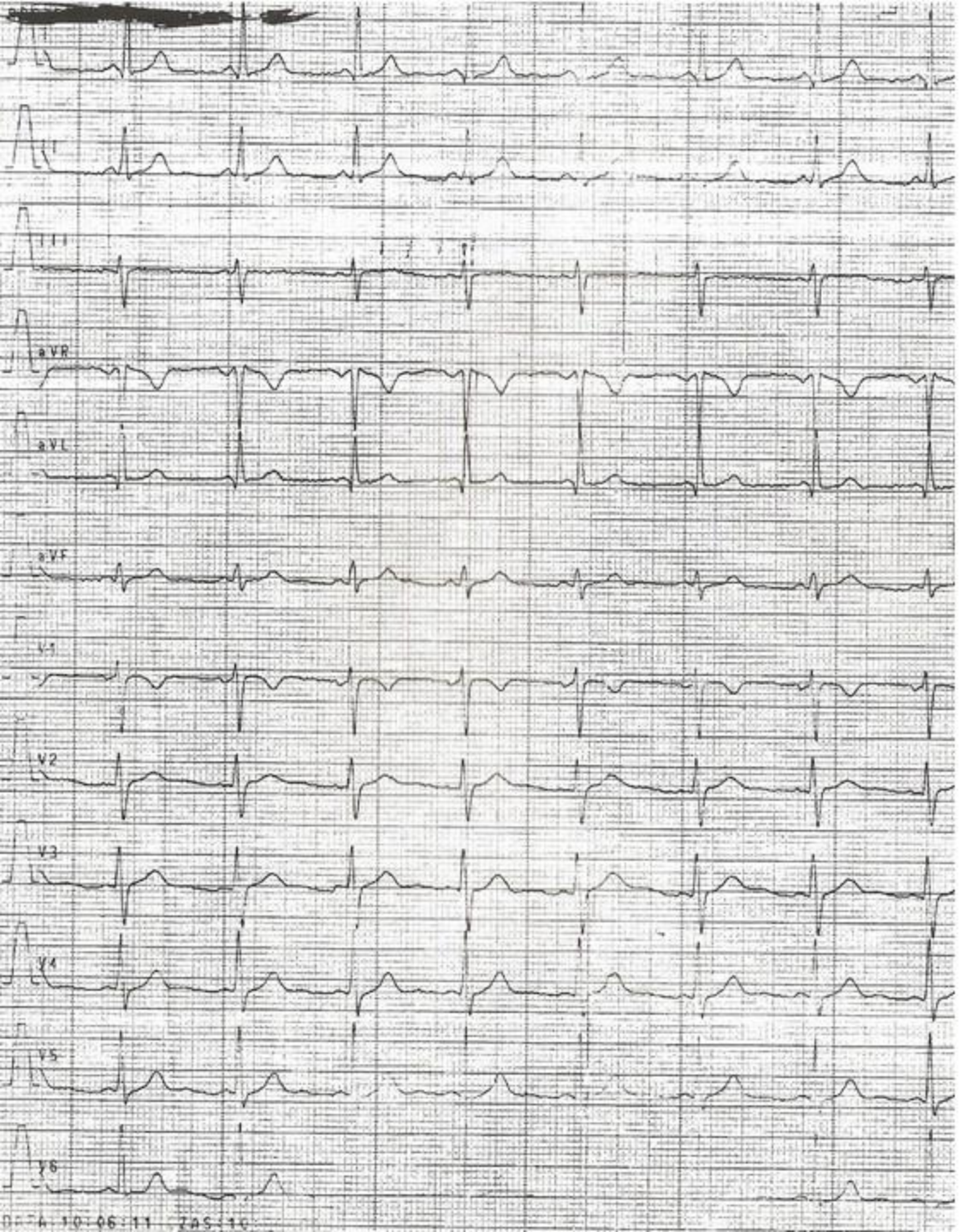

Zespół preekscytacji

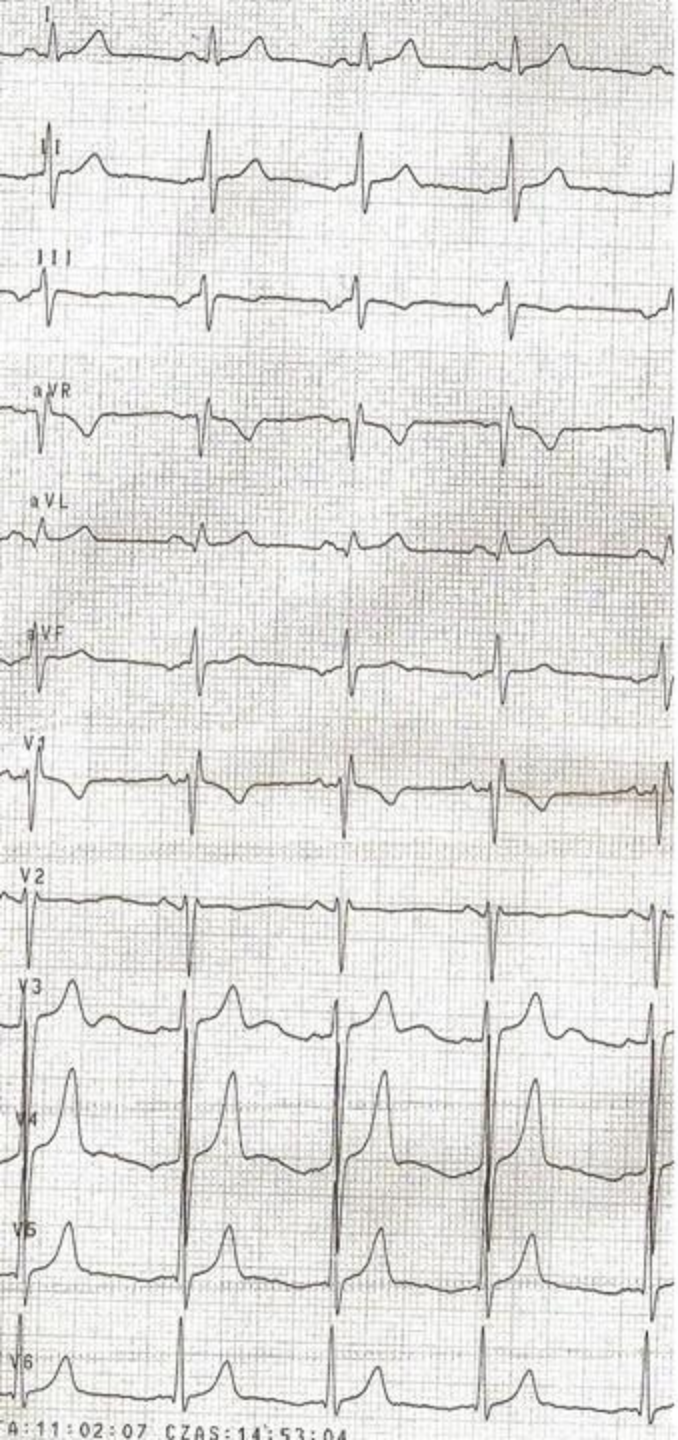

Rytm przedsionkowy, RBBB

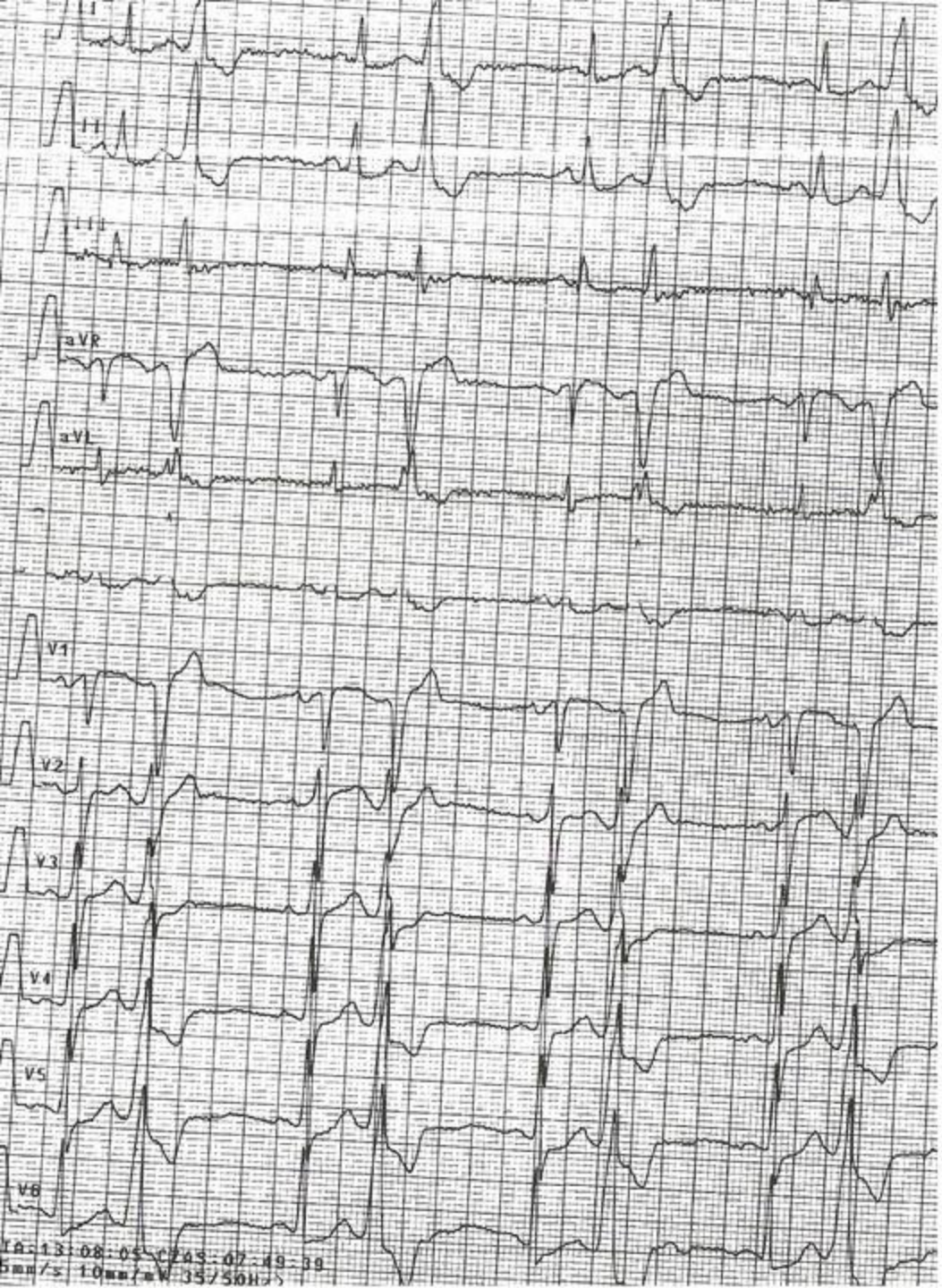

Rytm zatokowy, bigeminia komorowa

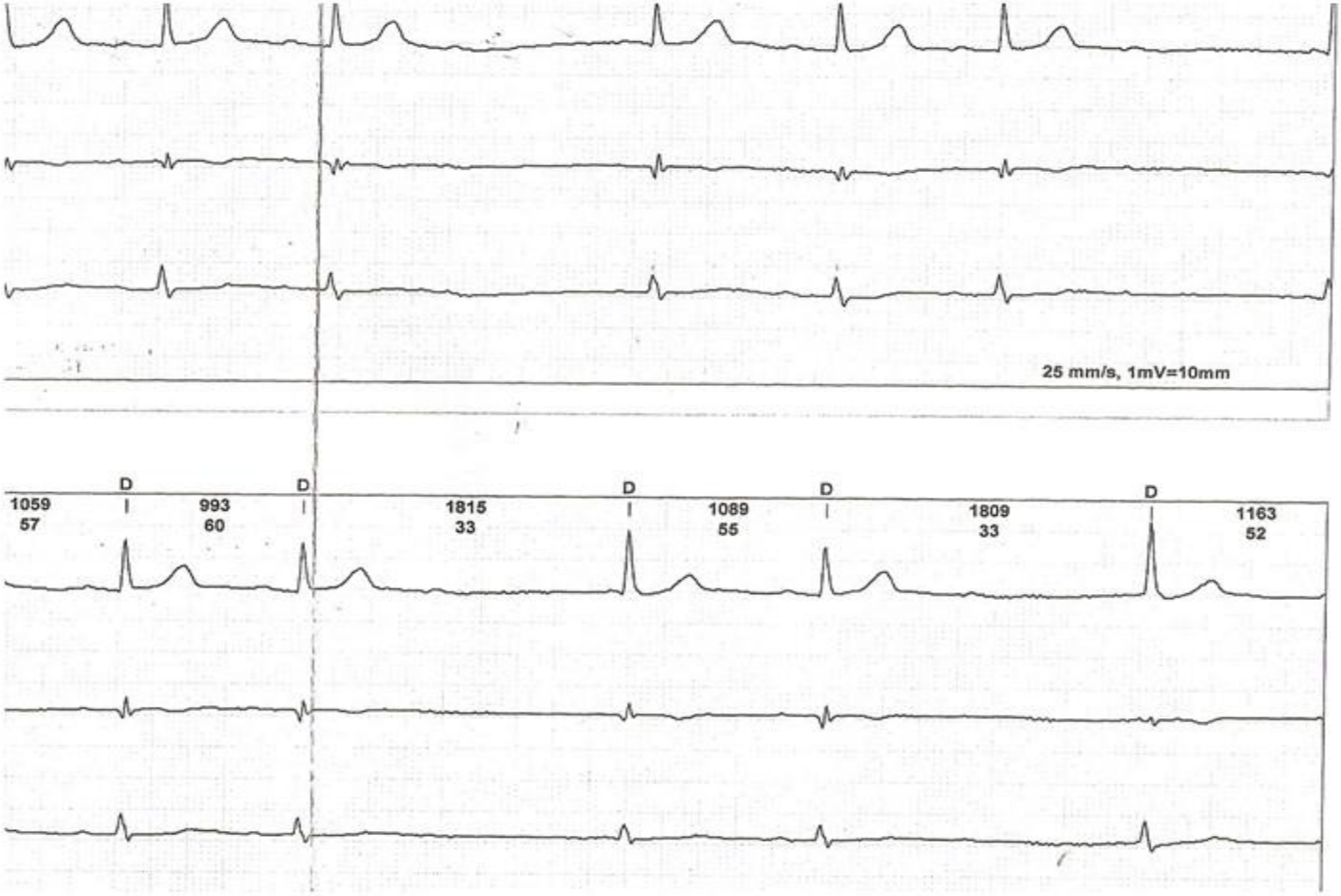

Rytm zatokowy, Blok p-k II stopnia

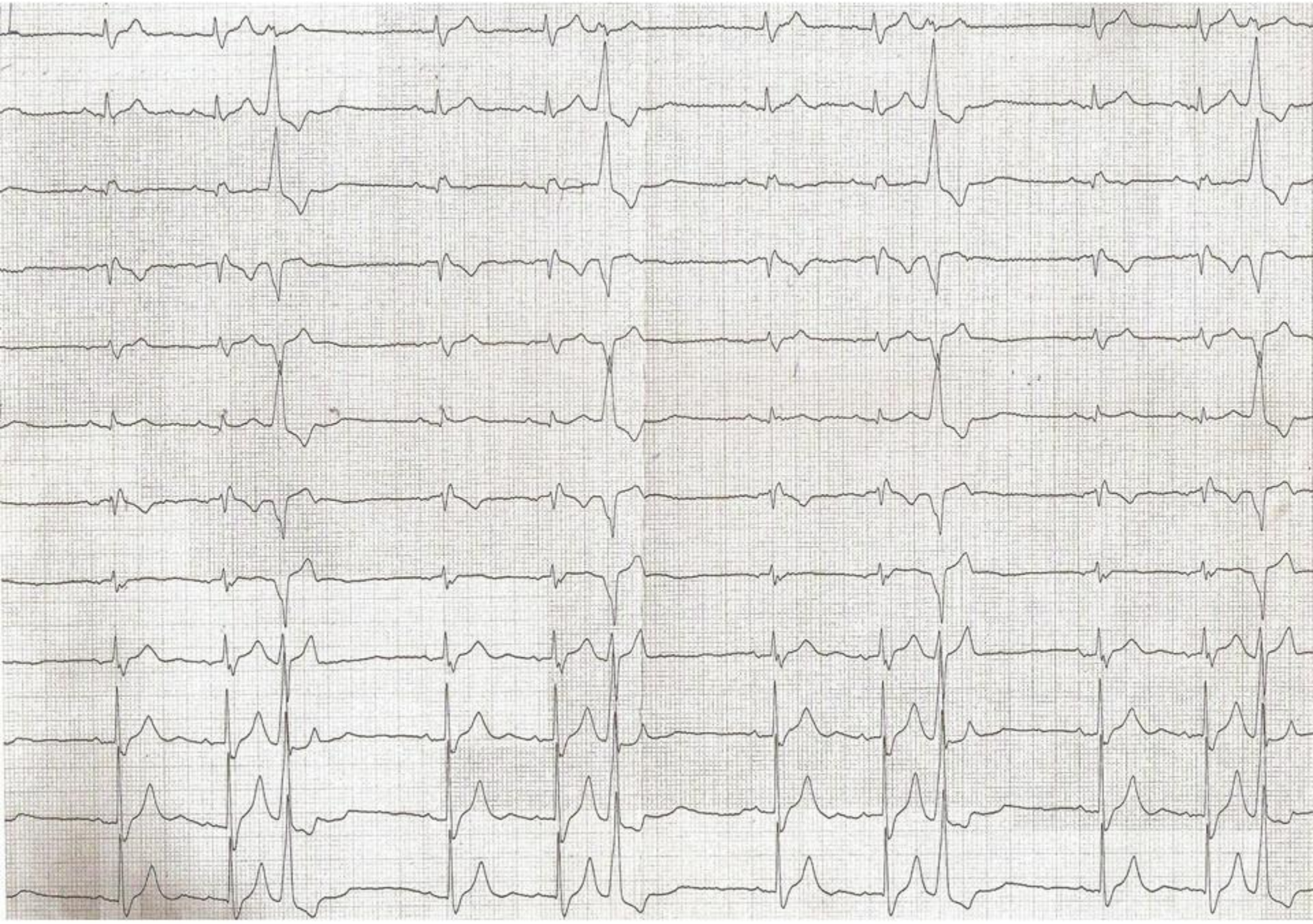

Rytm zatokowy, Trigeminia komorowa

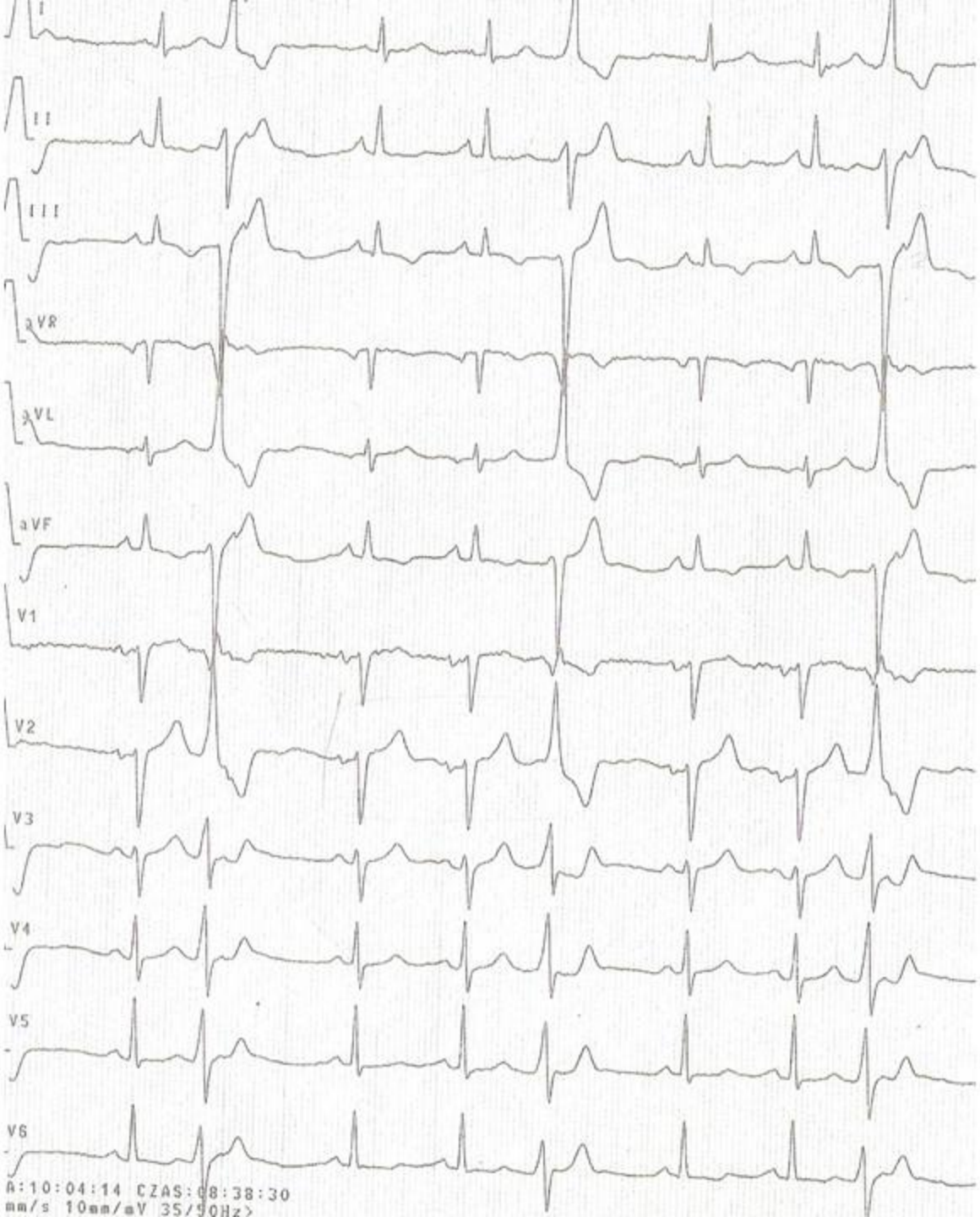

Rytm zatokowy,
Trigeminia komorowa

OZW

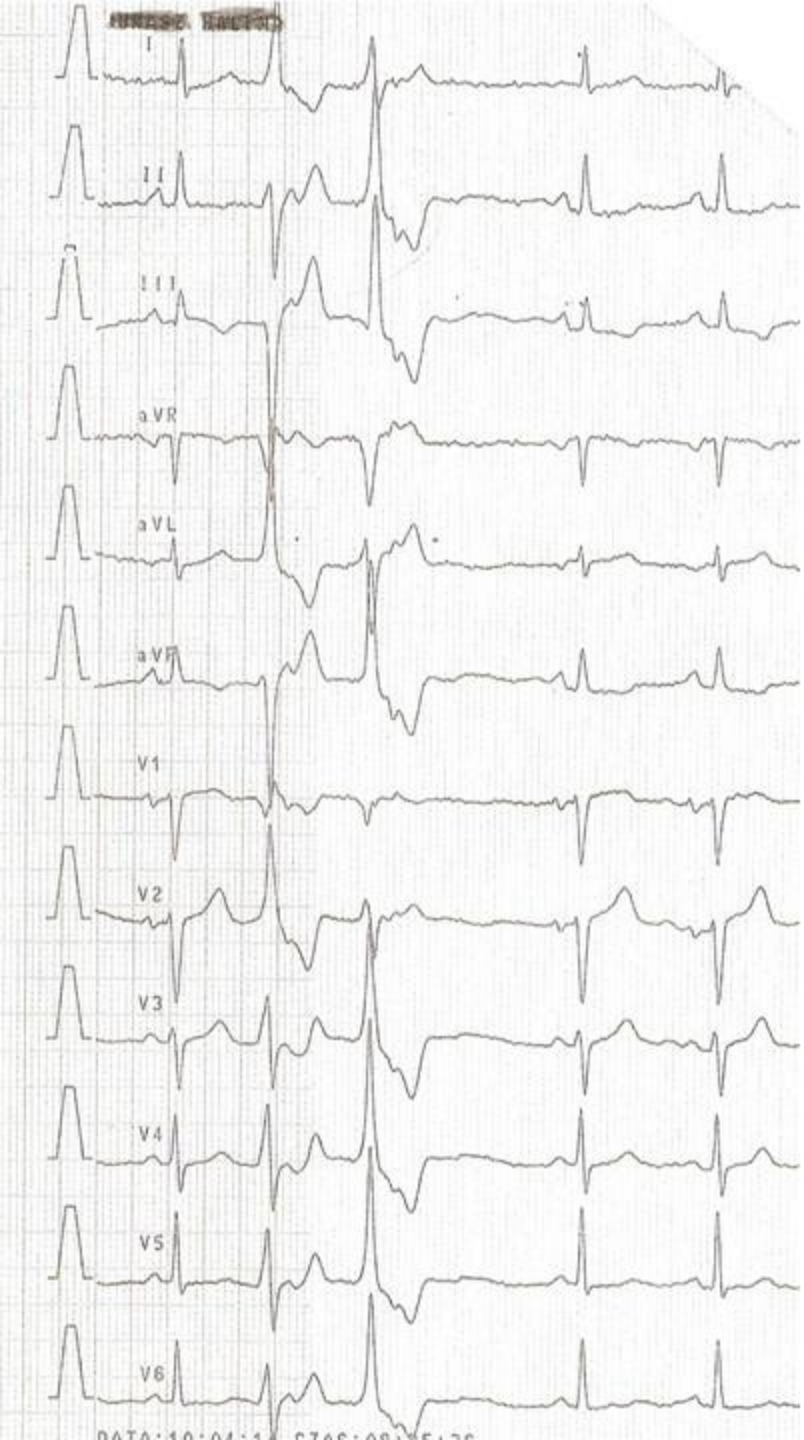

Rytm zatokowy, Para pobudzeń komorowych

Rytm komorowy

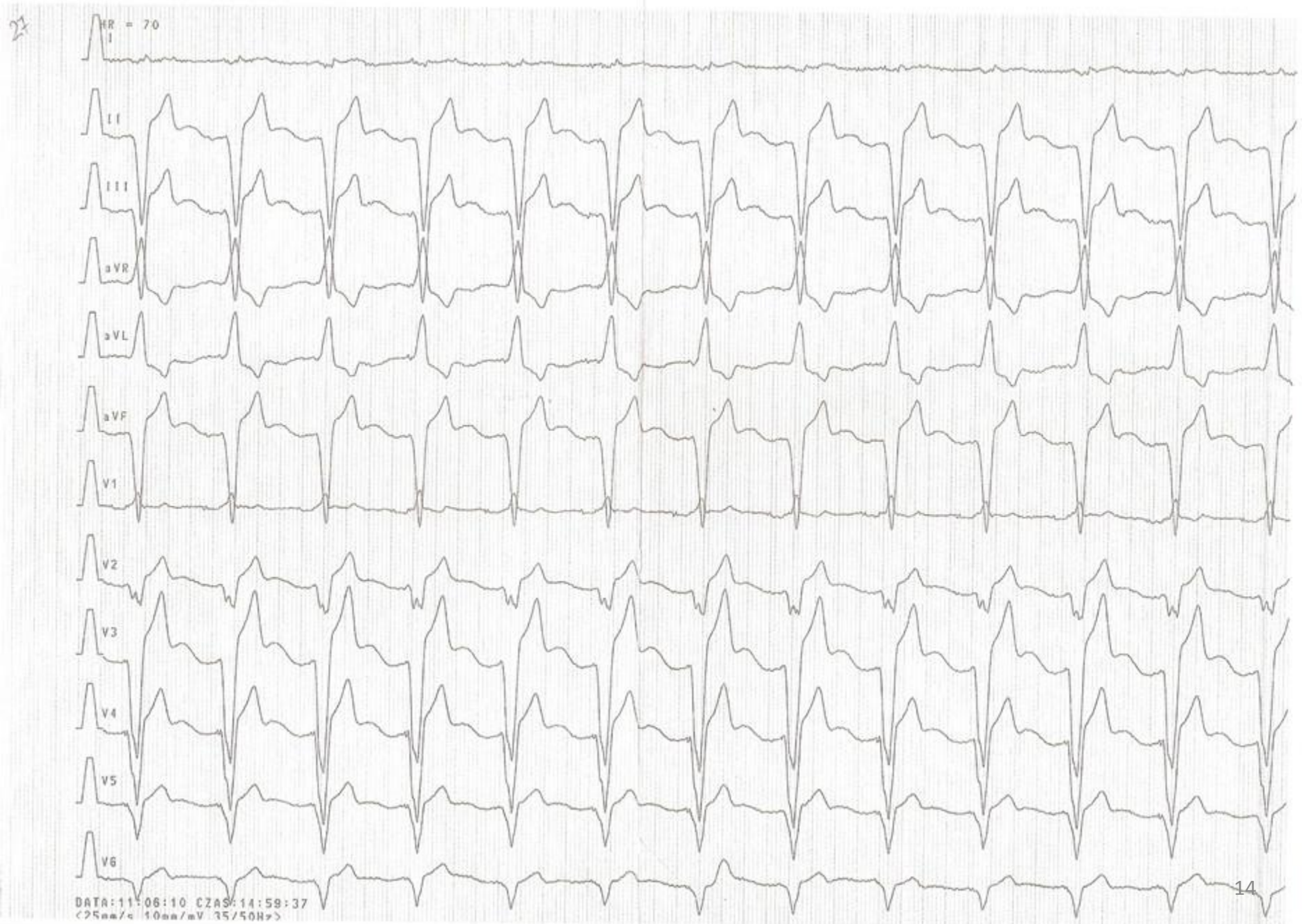

Rytm zatokowy, Trigeminia i bigeminia komorowa

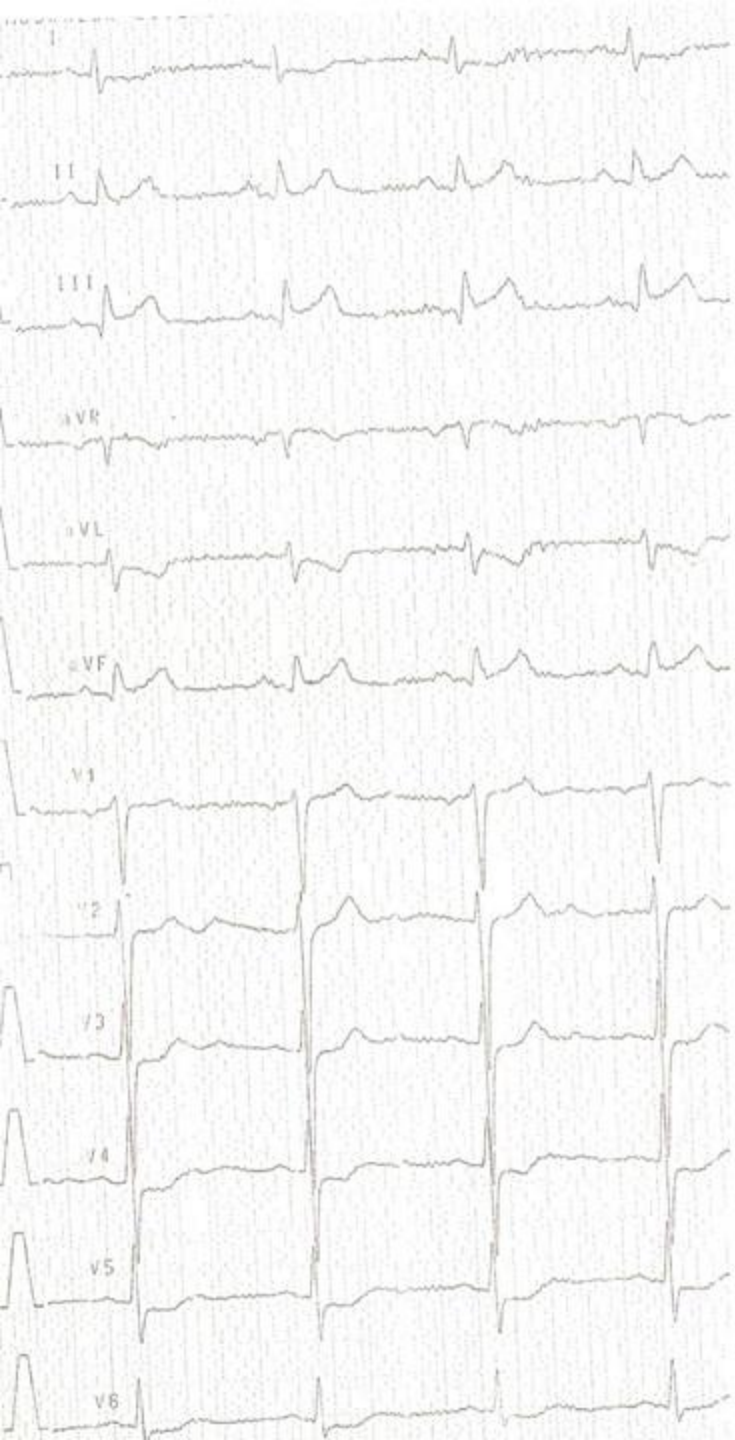

Rytm zatokowy, OZW

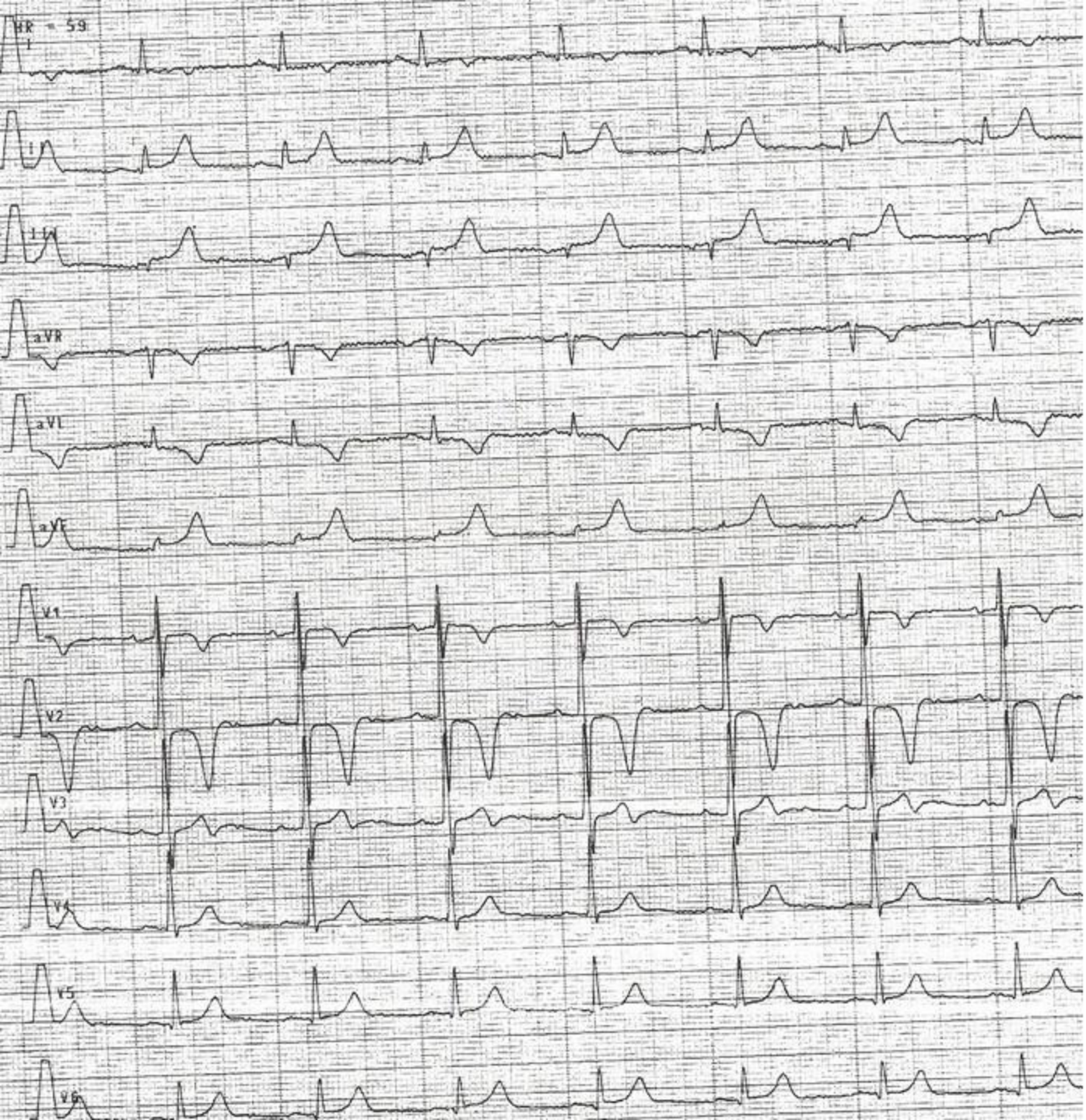

Rytm zatokowy,
OZW

Zespół preekscytacji (wg. prelekcji – nie!),
Niedokrwienie,
RBBB

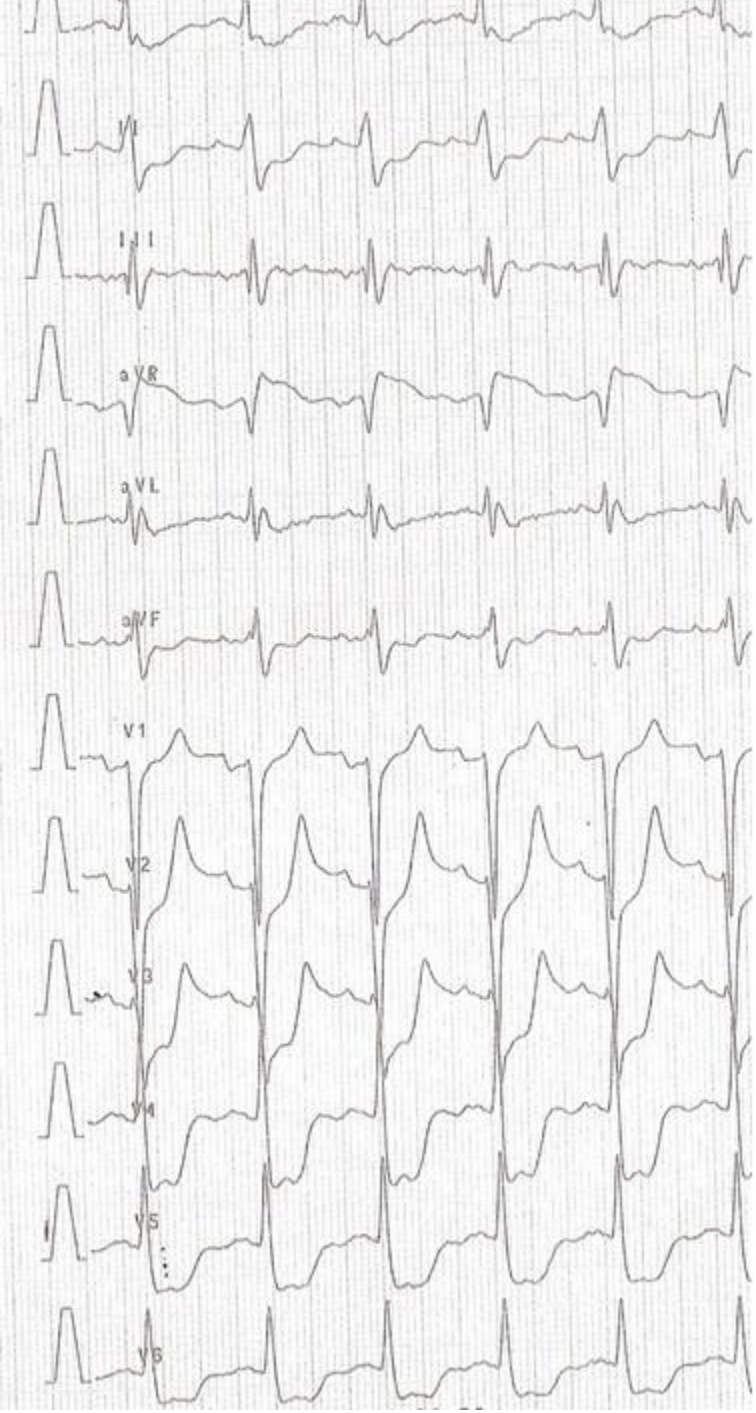

Rytm zatokowy, niedokrwienie

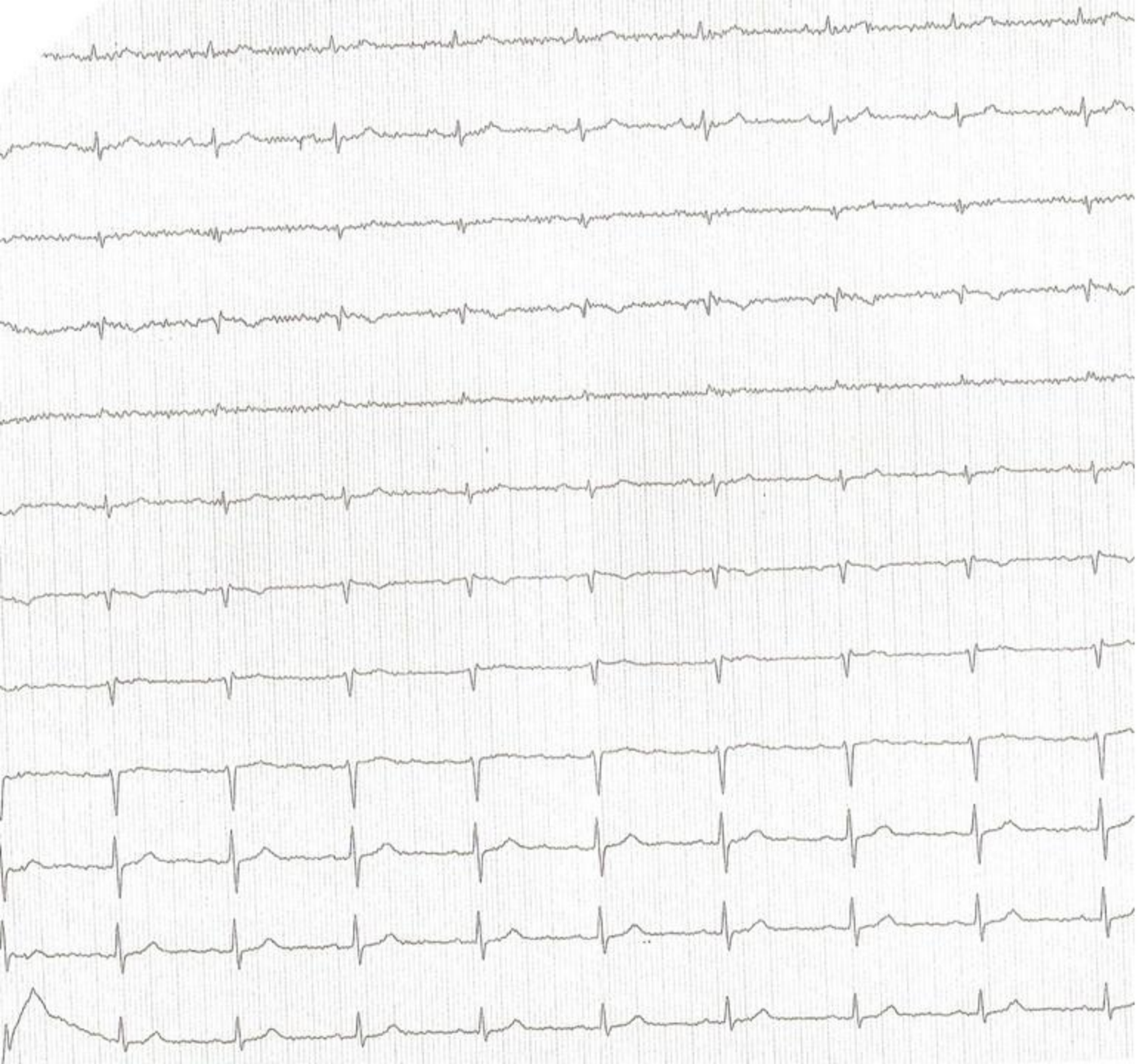

Rytm zatokowy,
Niski woltaż QRS

Rytm z rozrusznika

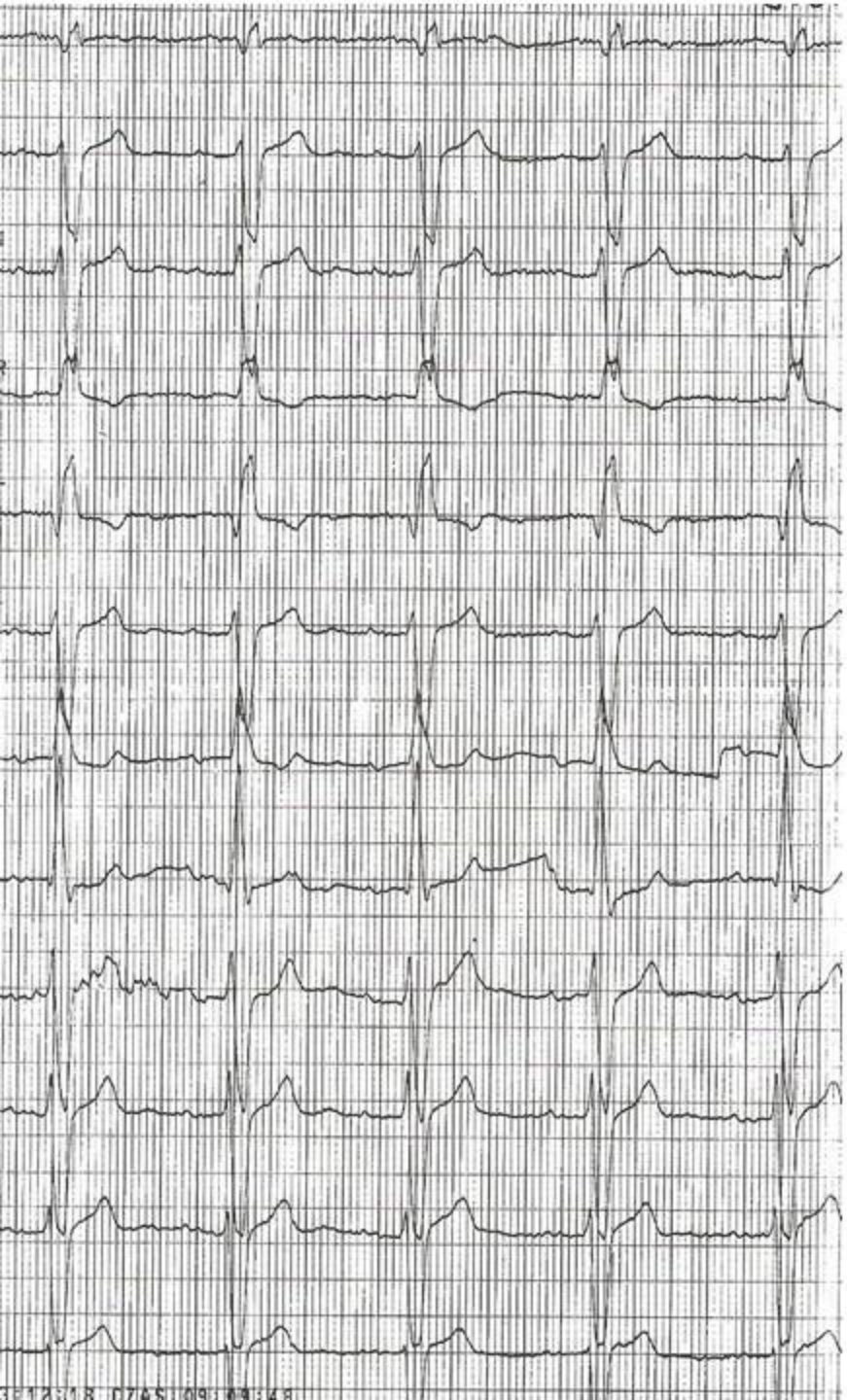

Rytm zatokowy, LBBB (podobno unieważnione???)

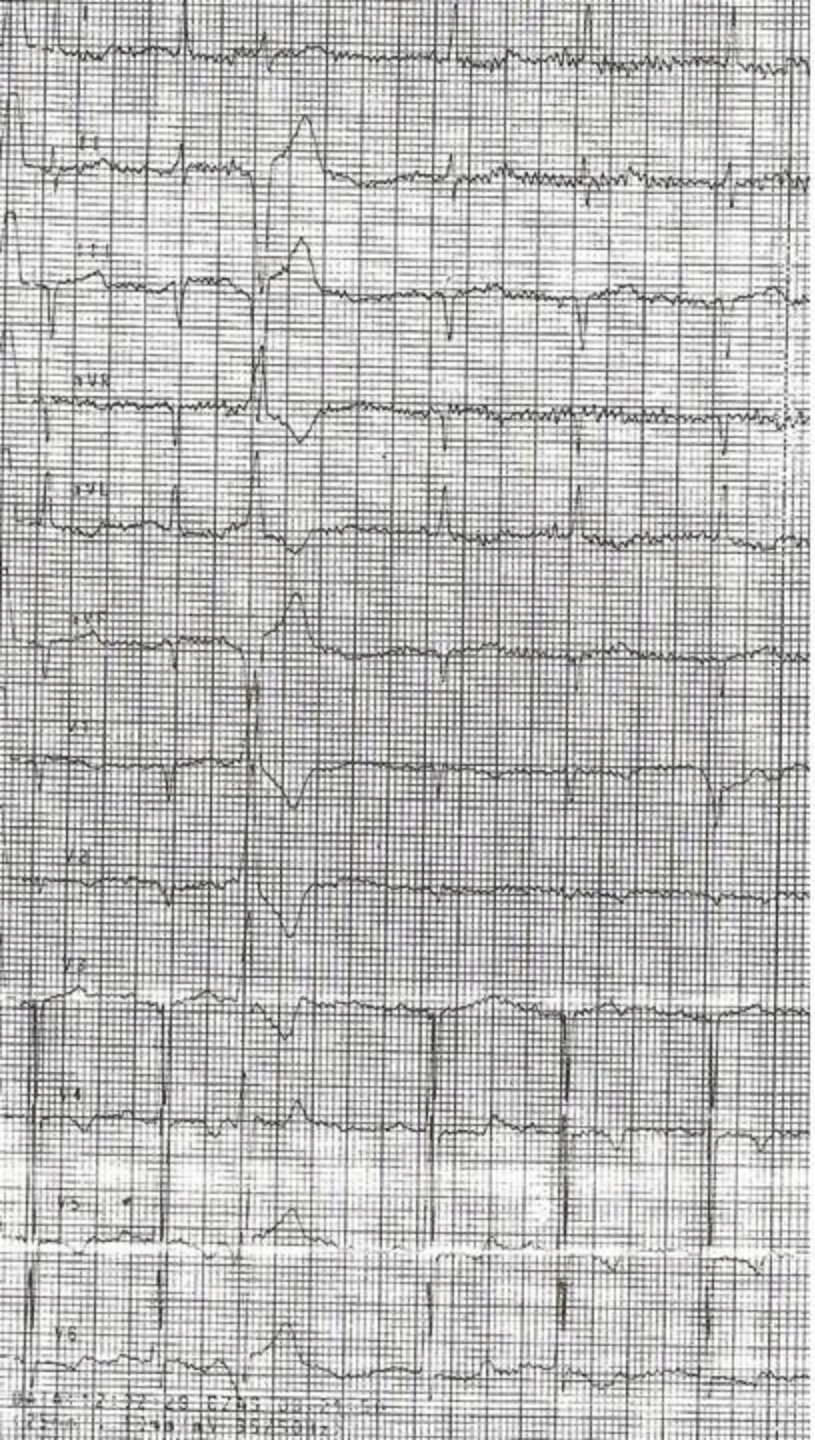

Rytm zatokowy, Dodatkowe pobudzenie komorowe

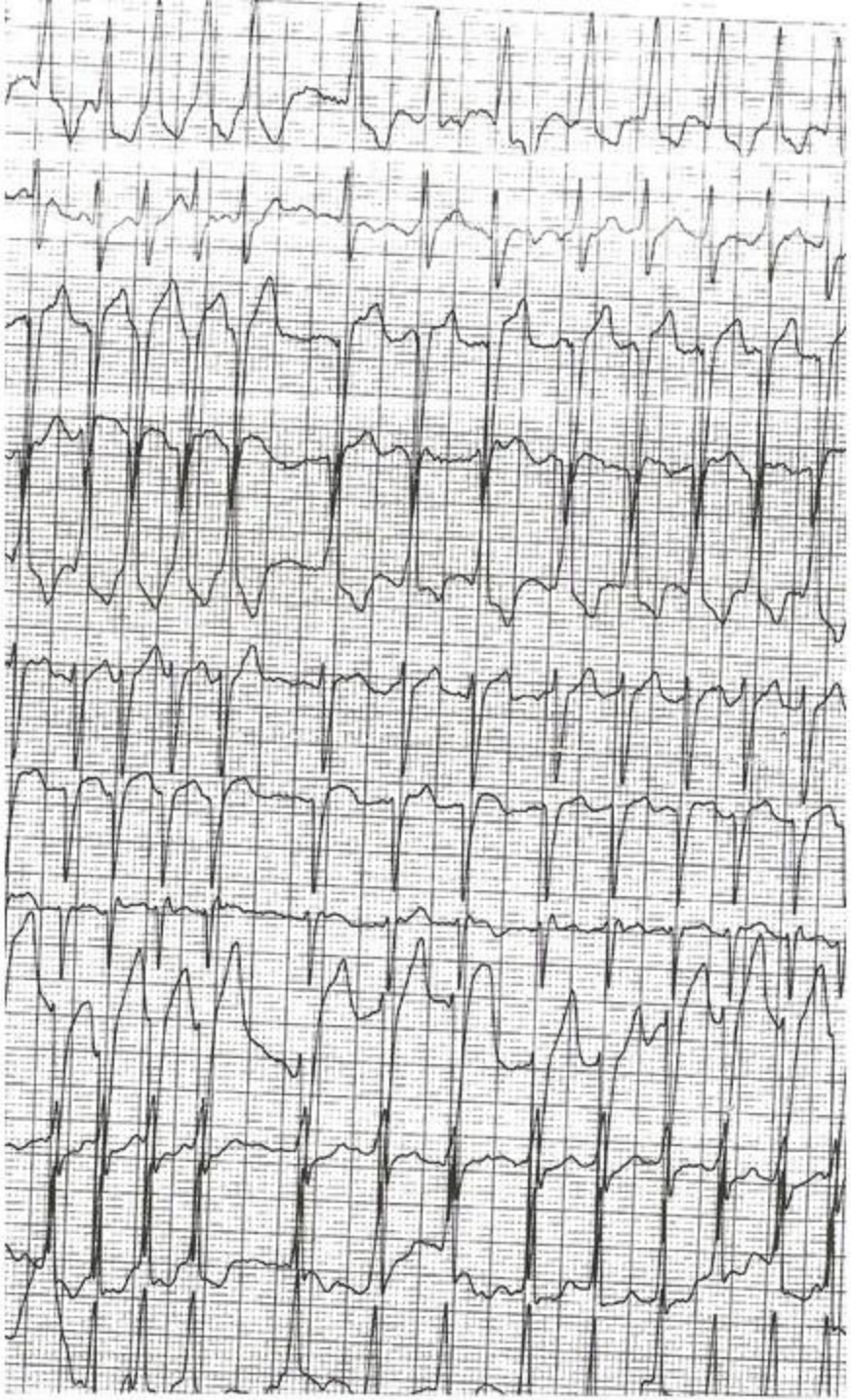

Migotanie przedsionków, Niedokrwienie

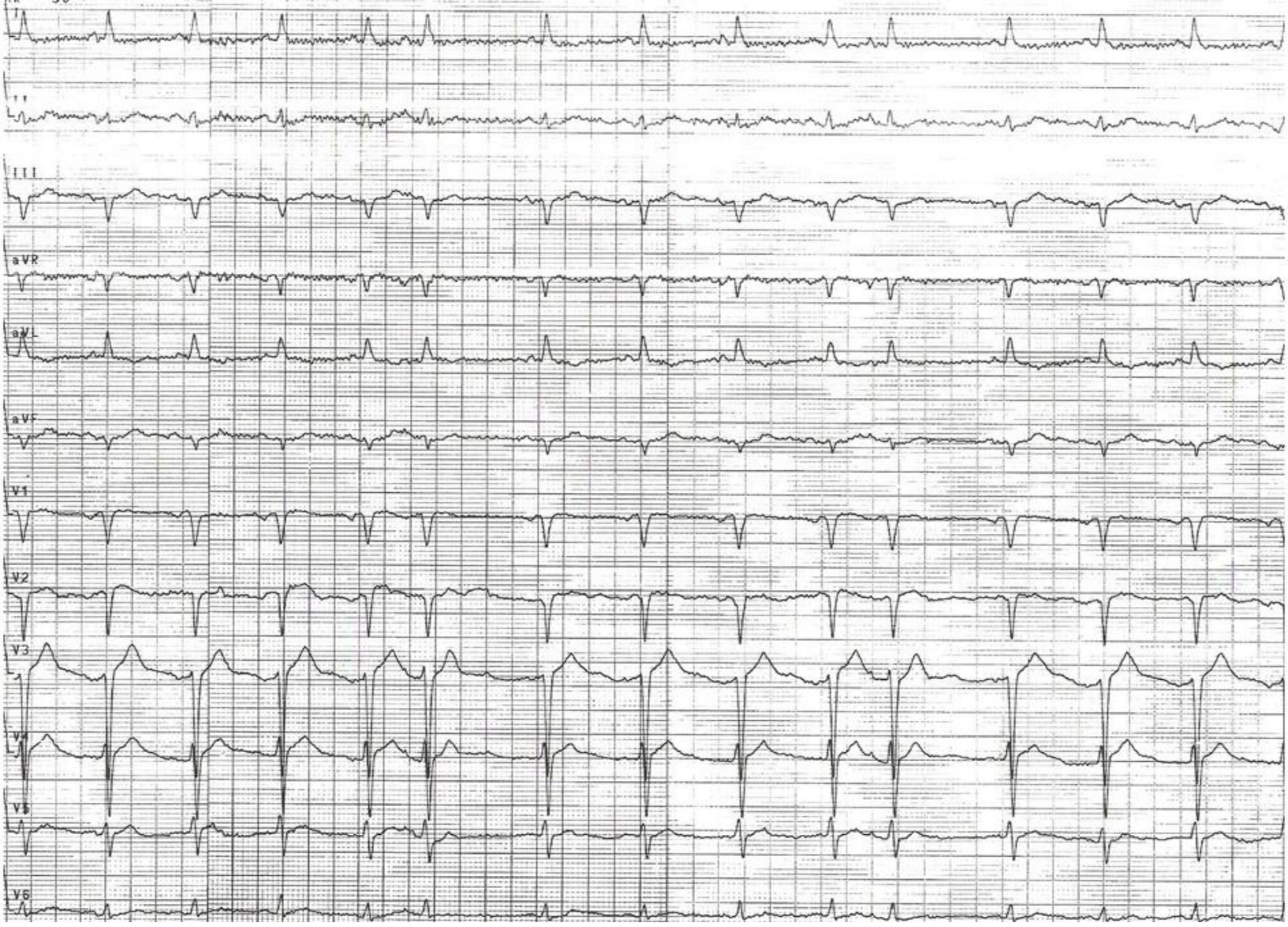

Rytm zatokowy, Dodatkowe pobudzenie nadkomorowe

Rytm zatokowy, P pulmonale

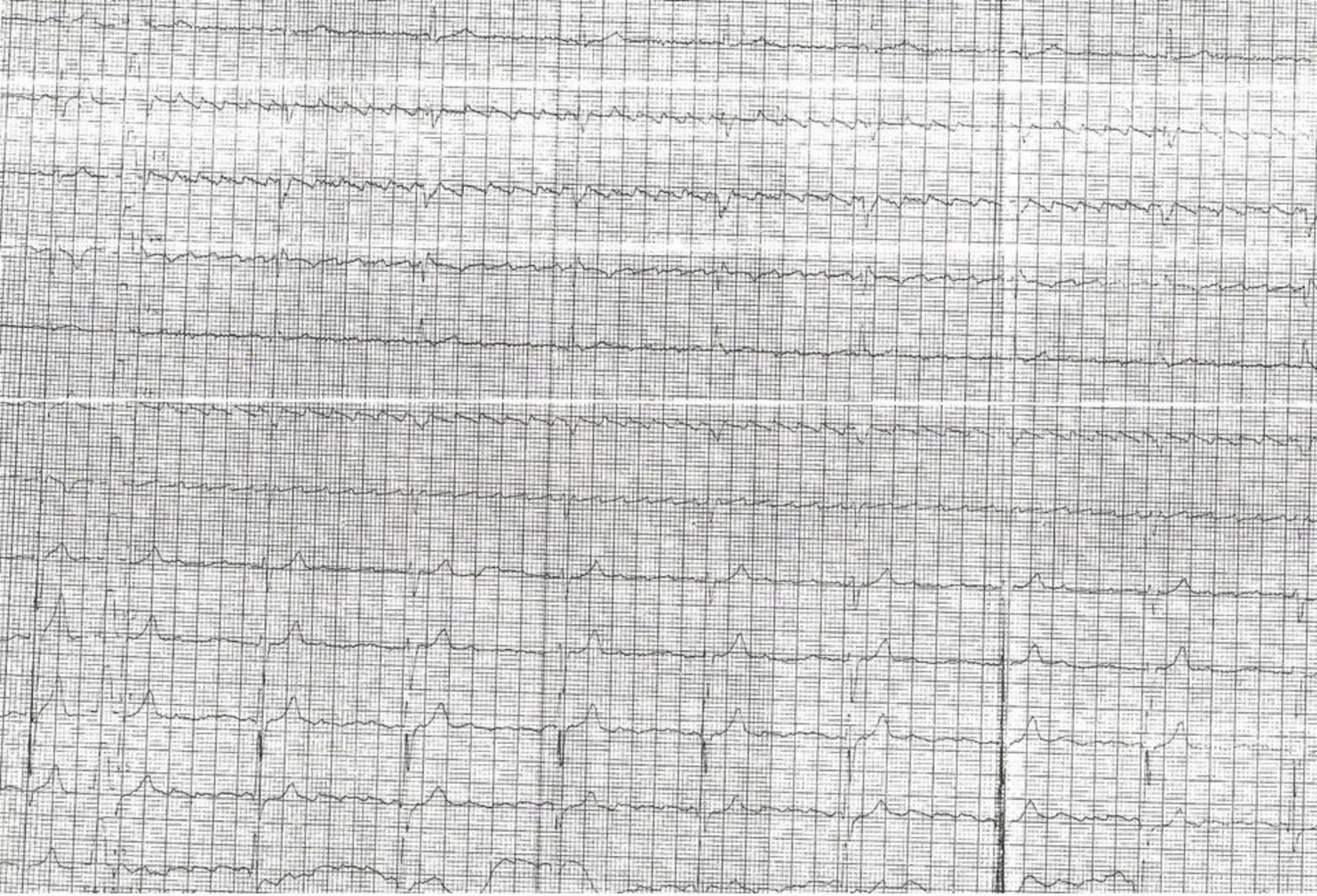

Trzepotanie przedsionków

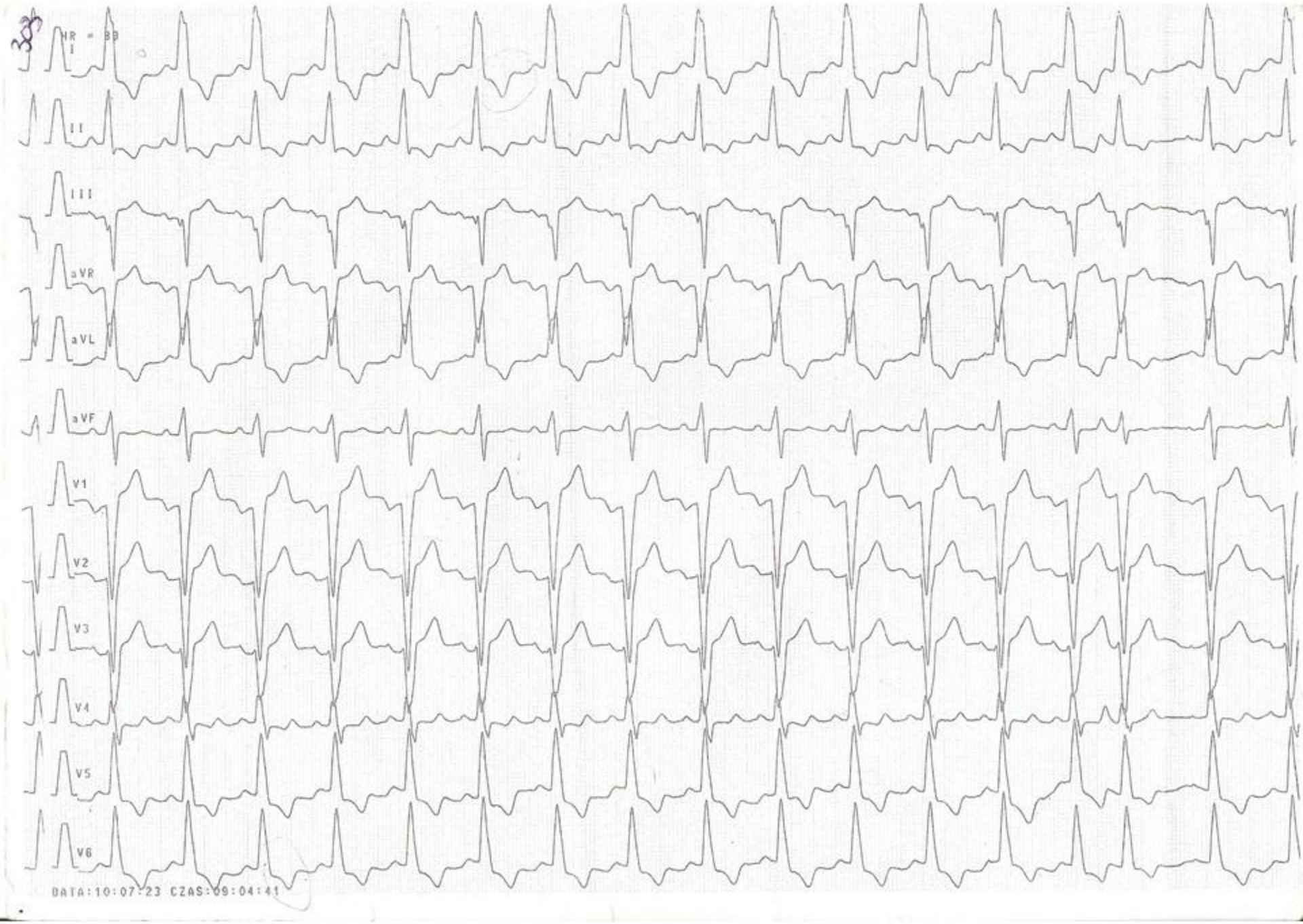

Rytm zatokowy, LBBB

Migotanie przedsionków

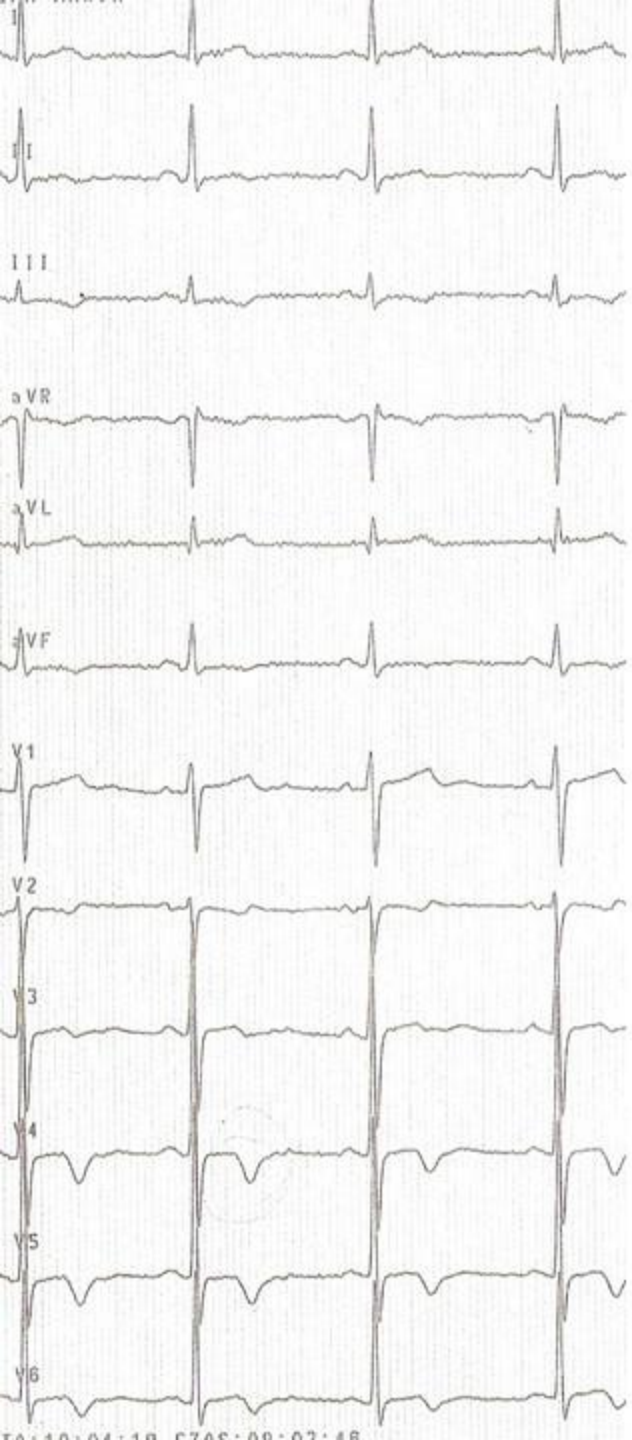

Rytm zatokowy, niedokrwienie

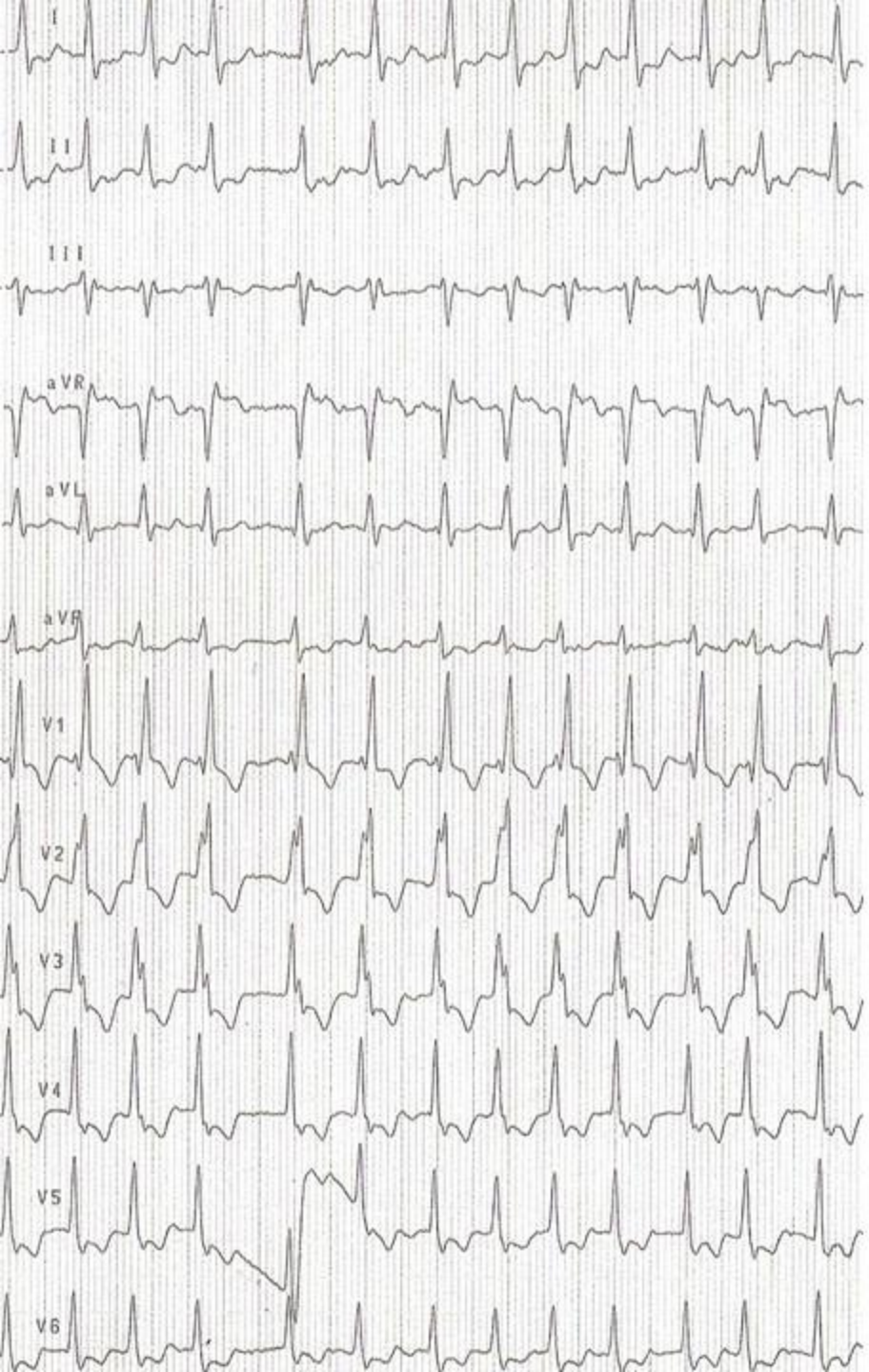

Migotanie przedsionków, RBBB, niedokrwienie

Rytm zatokowy, LBBB

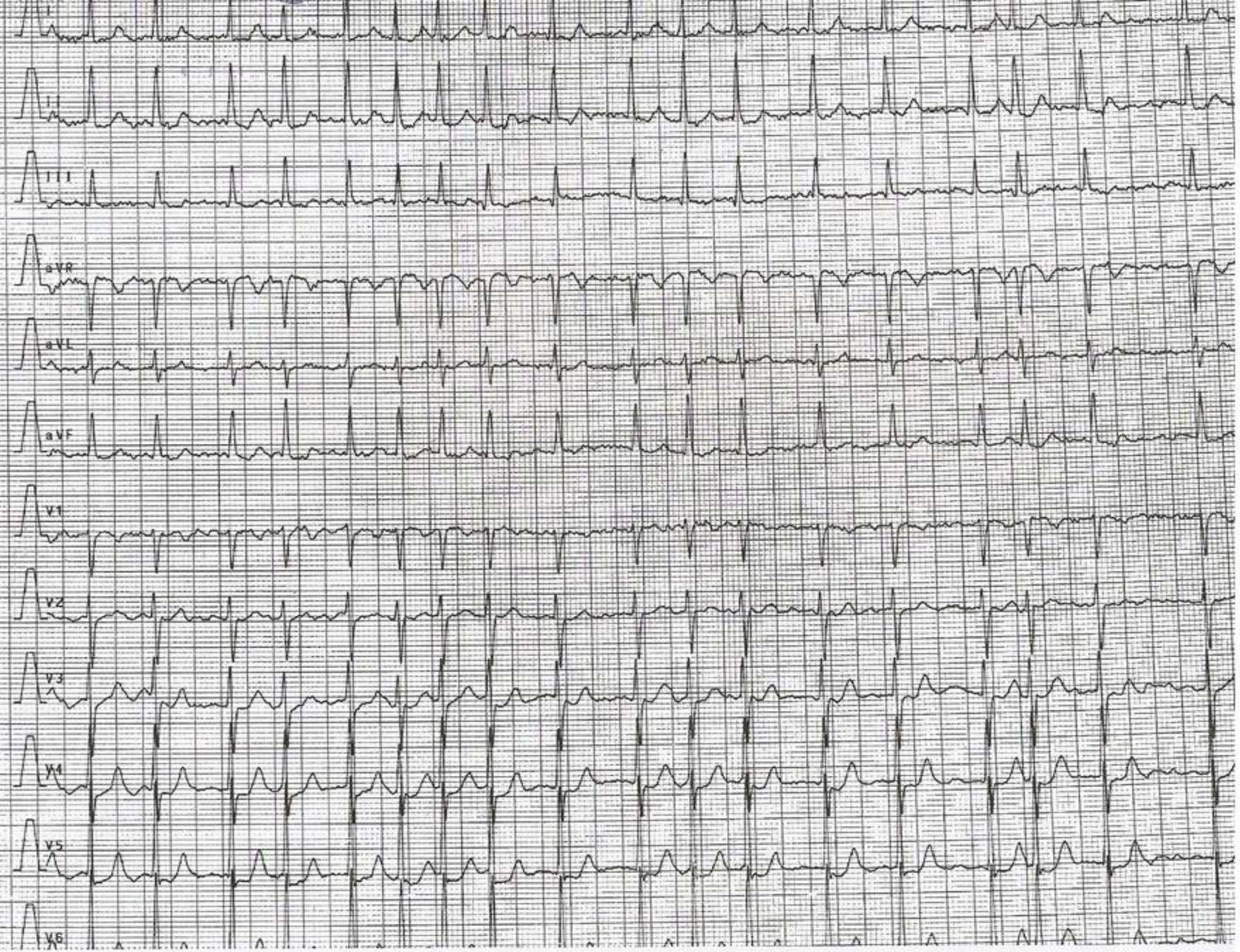

Migotanie przedsionków

Rytm zatokowy, Bigeminia komorowa

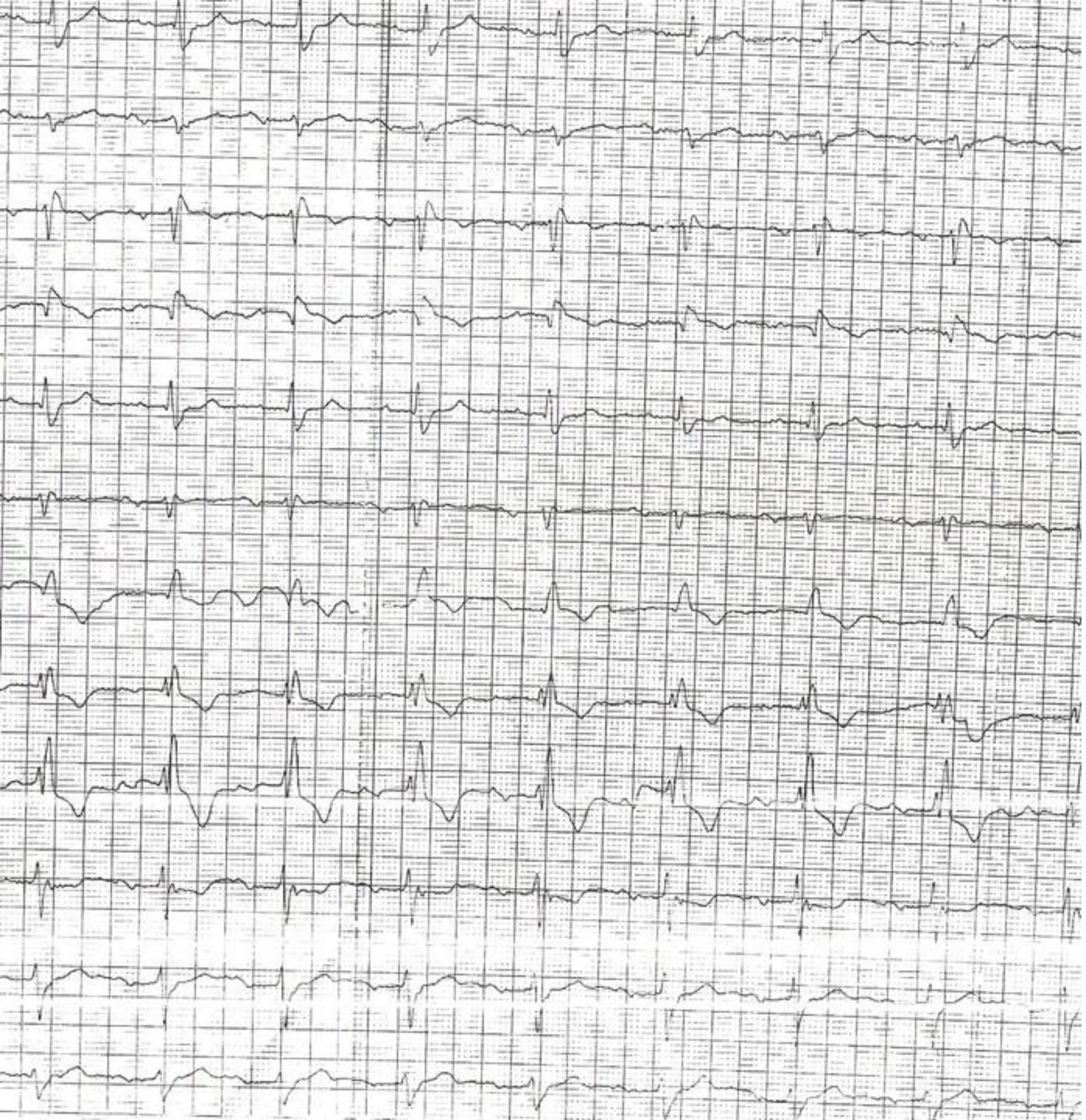

Rytm zatokowy,
Blok p-k I stopnia,
RBBB

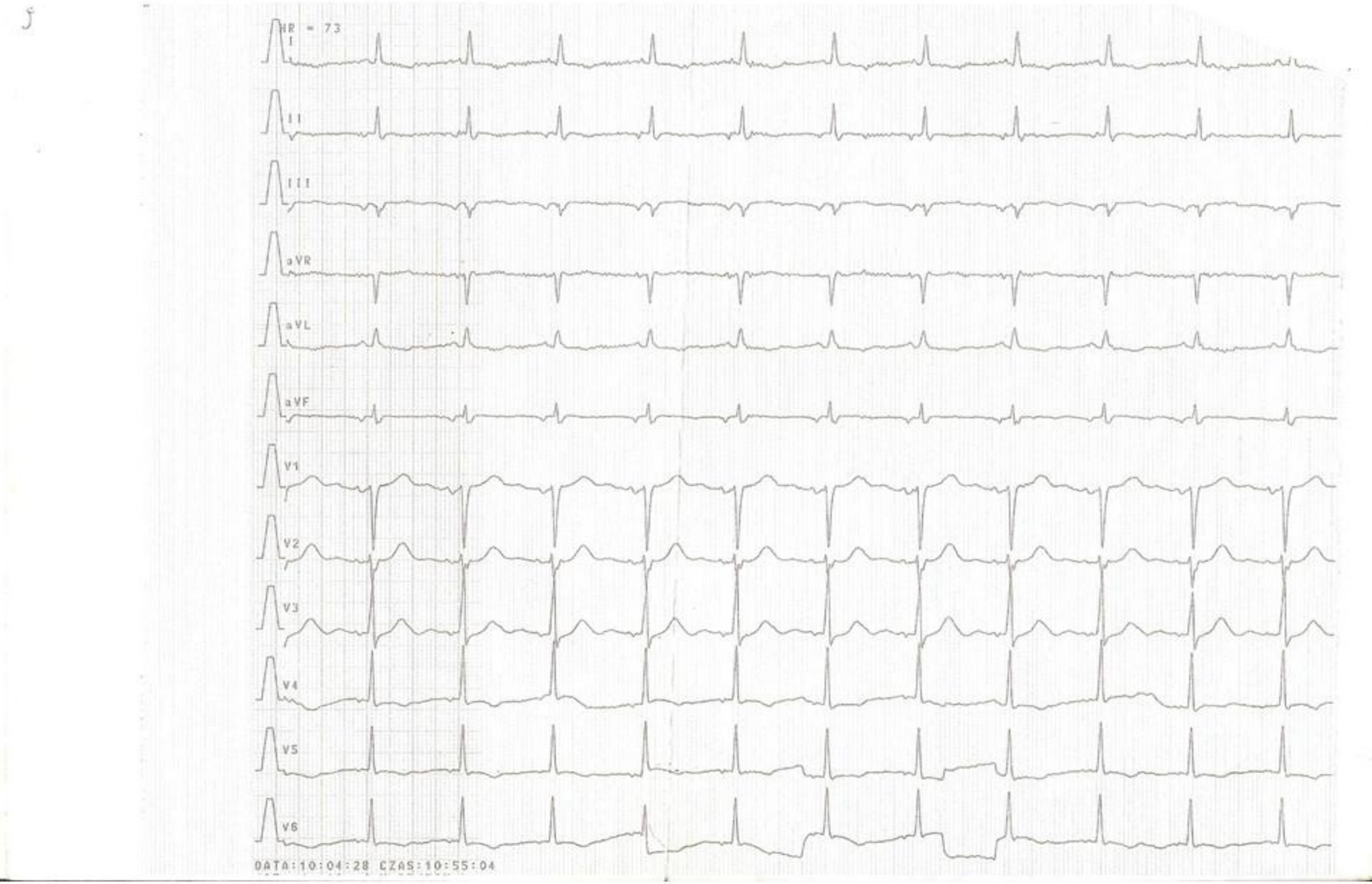

Rytm przedsionkowy, Niedokrwienie

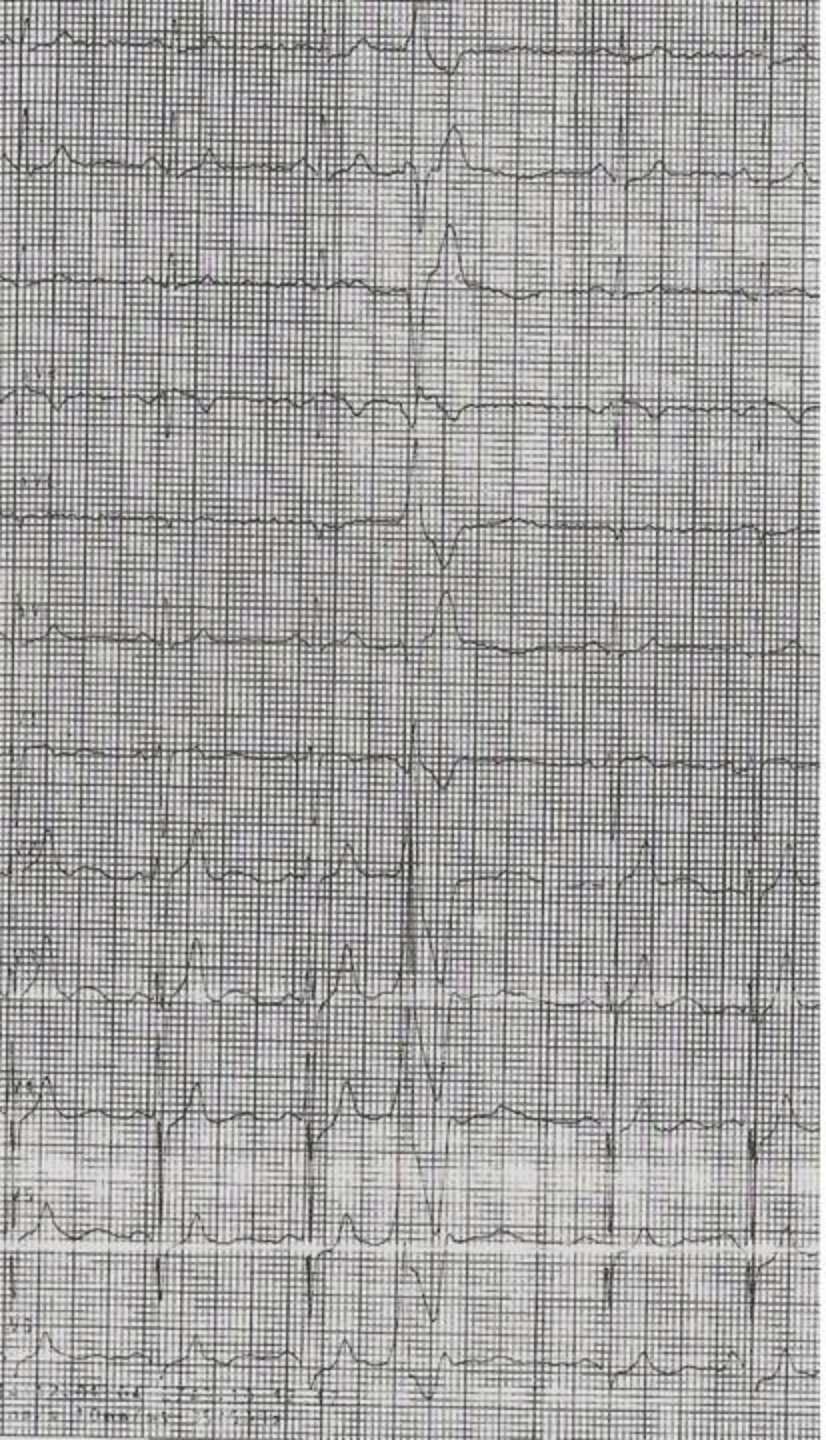

Rytm zatokowy,
Dodatkowe pobudzenie komorowe

Rytm zatokowy, Częstoskurcz, Niedokrwienie (wg. prelekcji bez niedokrwienia!!!)

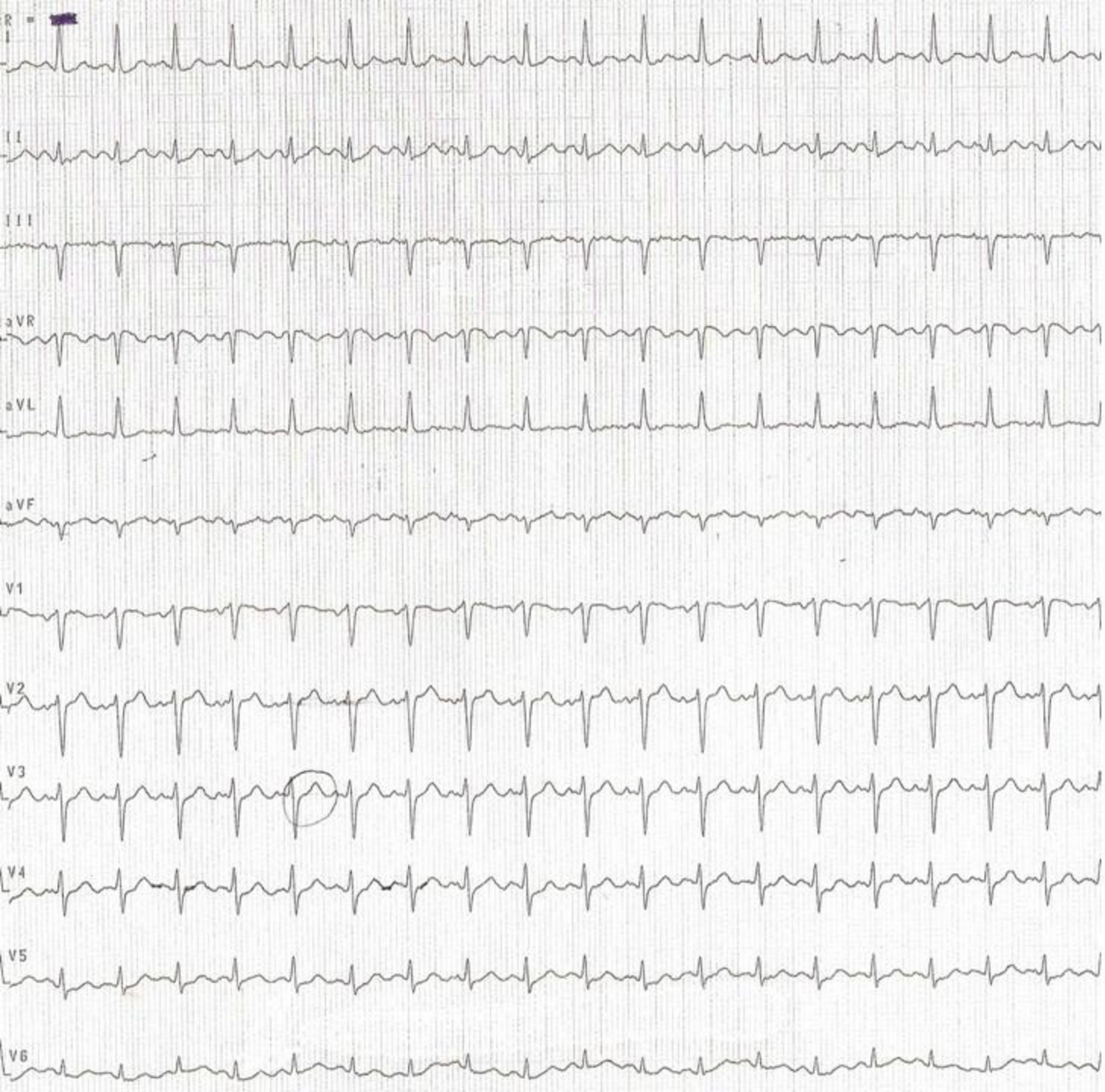

Rytm zatokowy,
Częstoskurcz

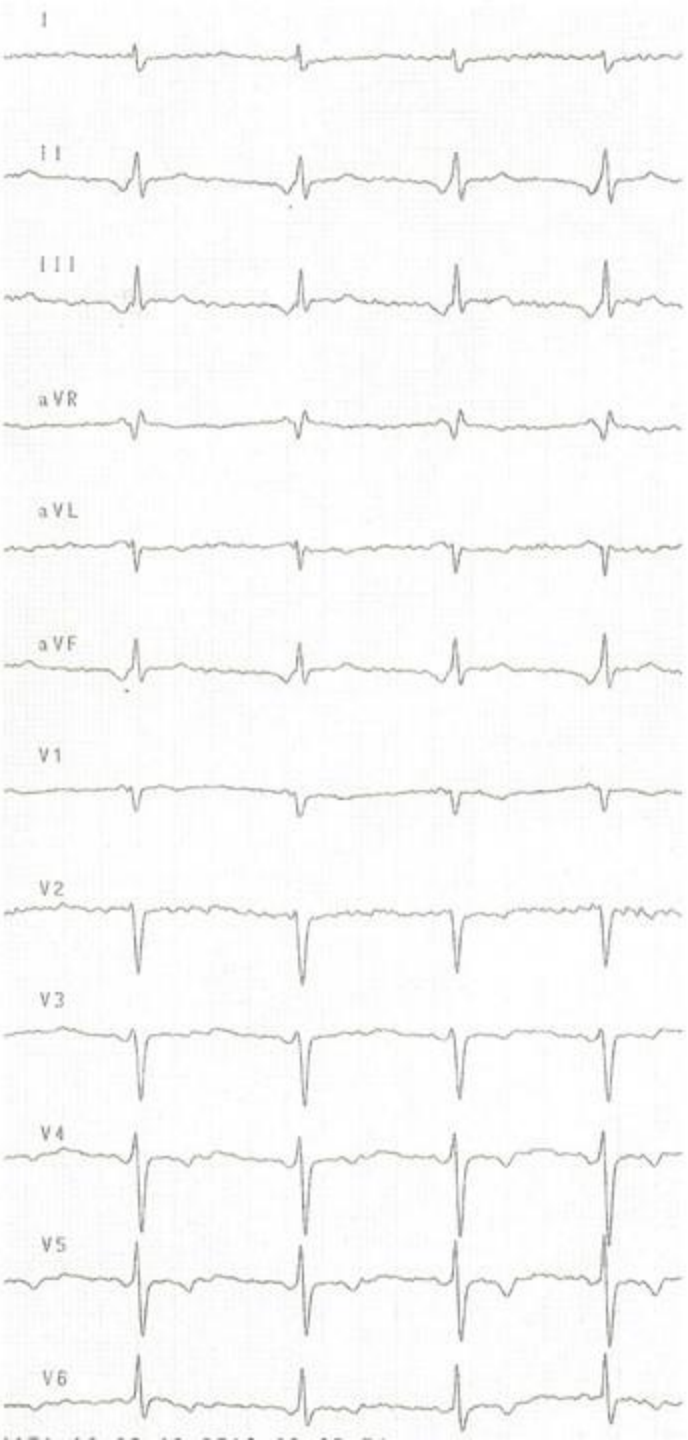

Rytm przedsionkowy, Niedokrwienie

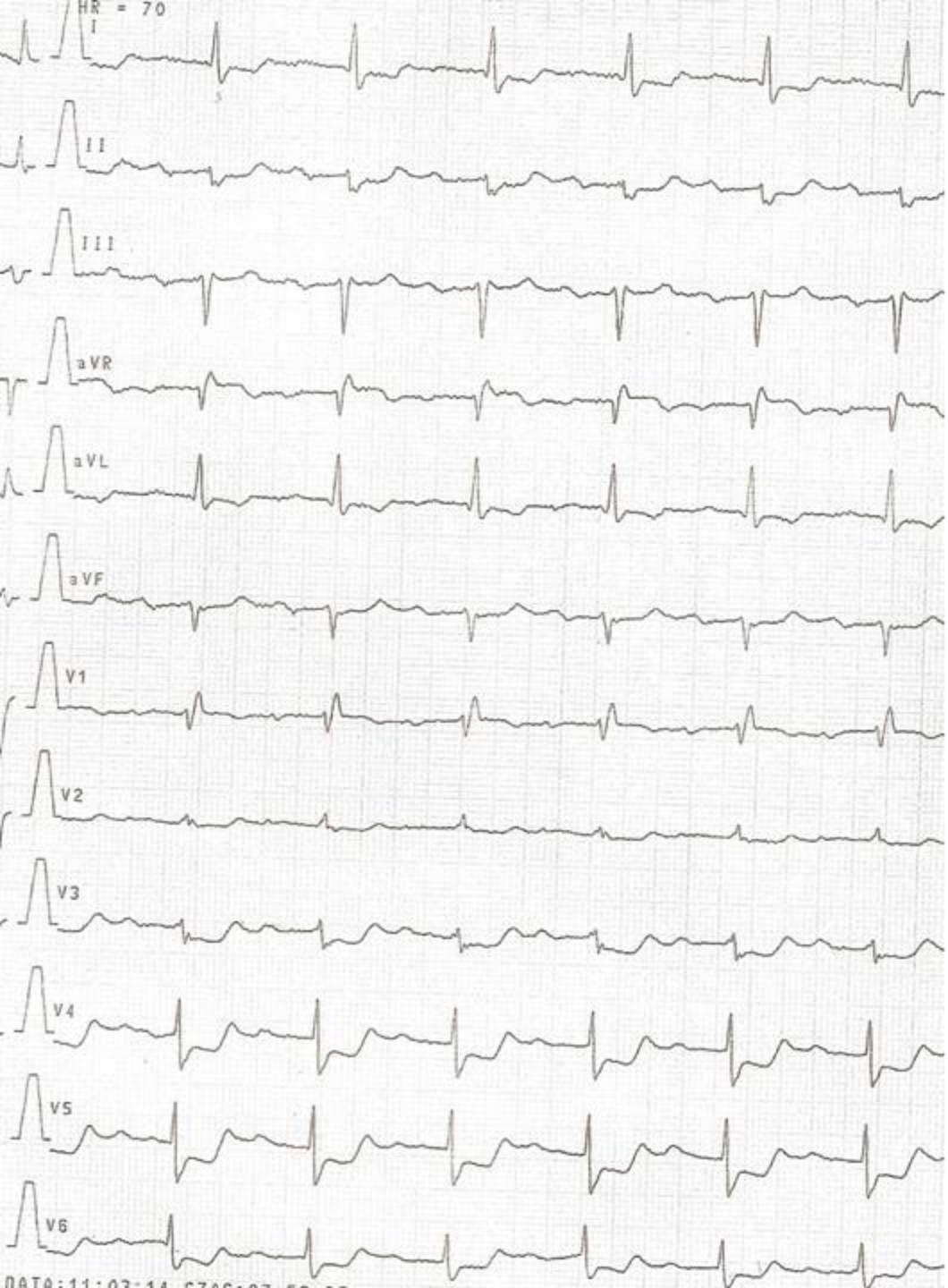

Rytm zatokowy, Blok p-k I stopnia, Niedokrwienie

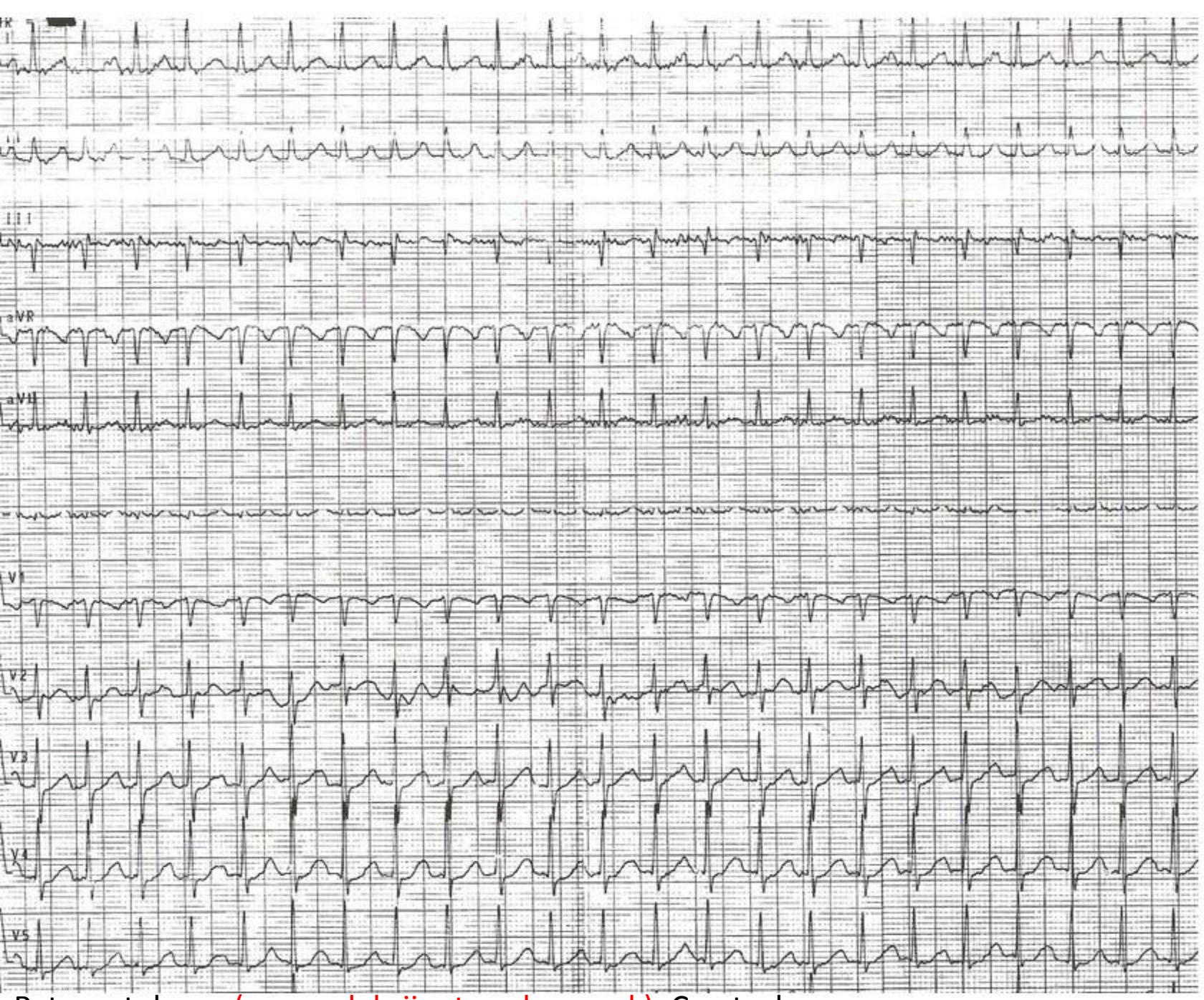

Rytm zatokowy (wg. prelekcji rytm z łącza p-k), Częstoskurcz

Rytm komorowy, Częstoskurcz

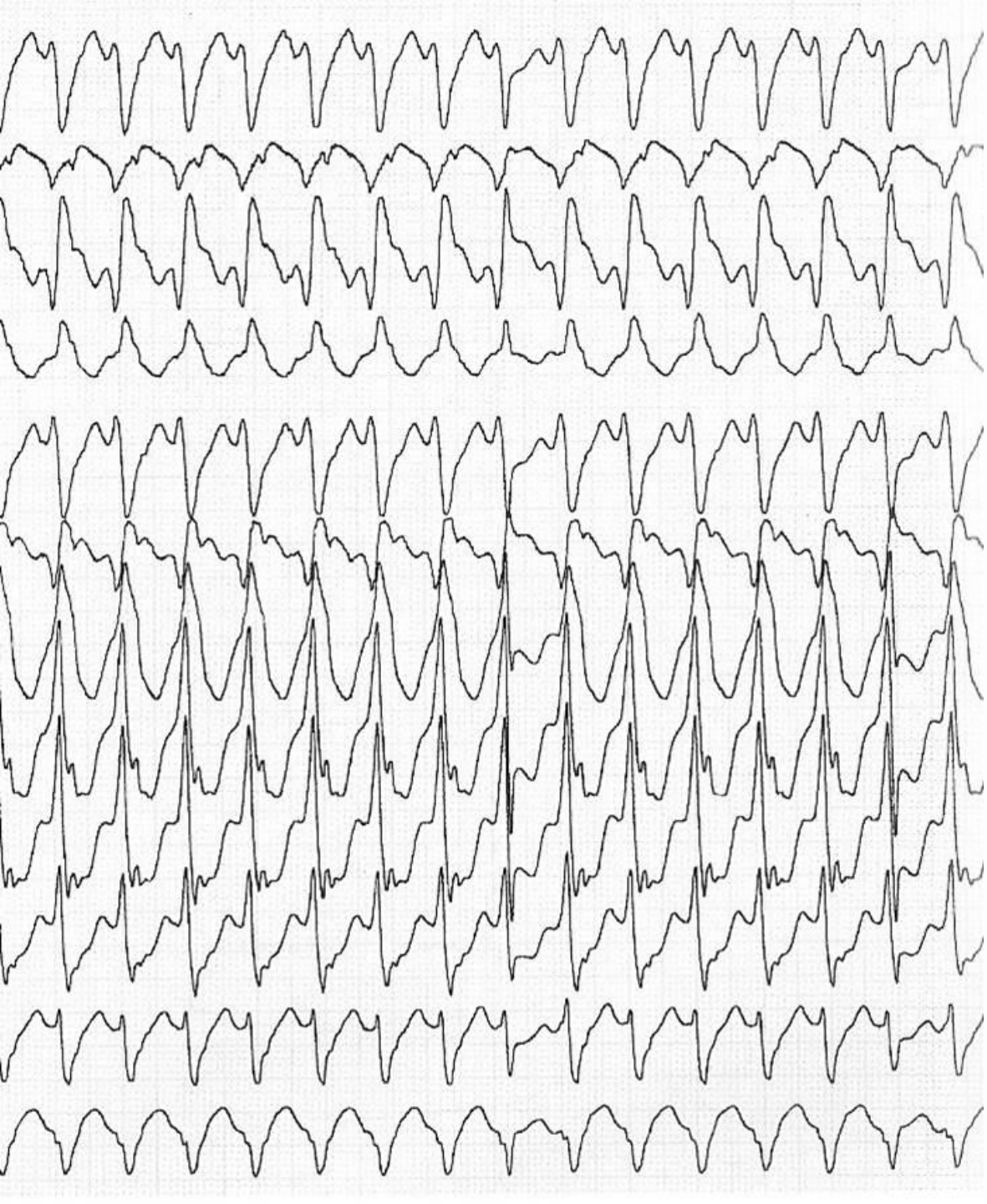

Rytm komorowy,
Częstoskurcz

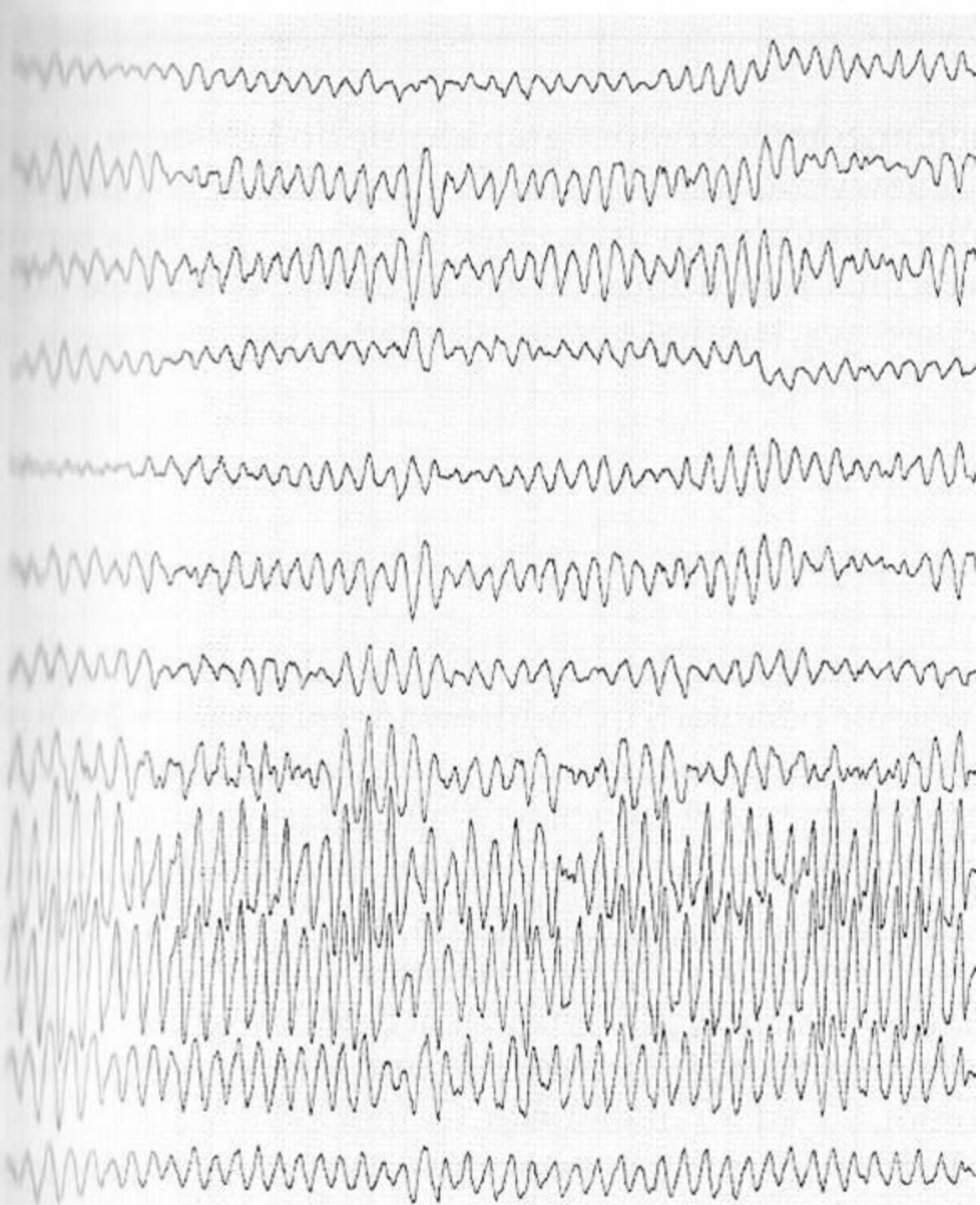

Migotanie komór

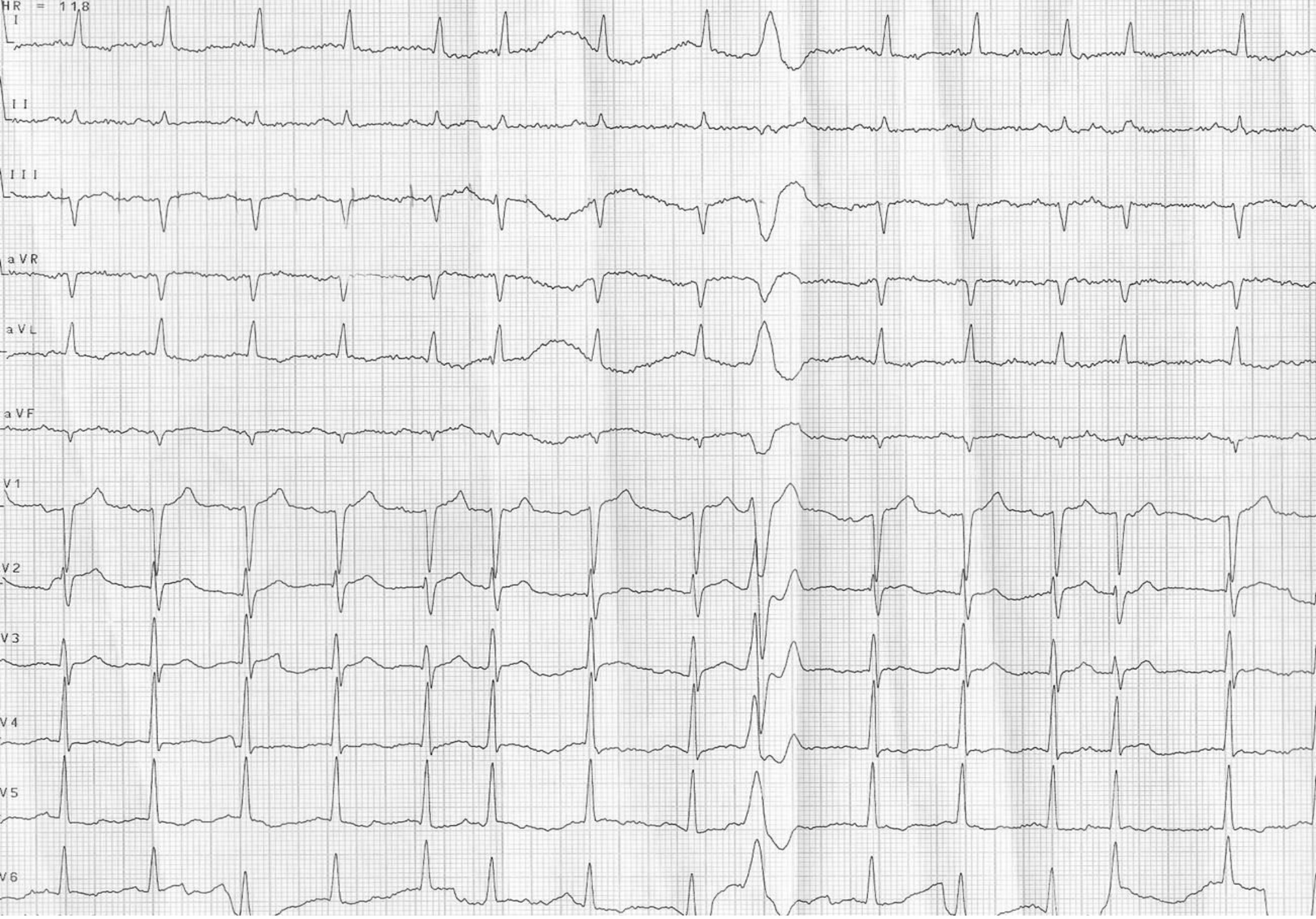

Rytm zatokowy, Dodatkowe pobudzenie nadkomorowe z aberracją

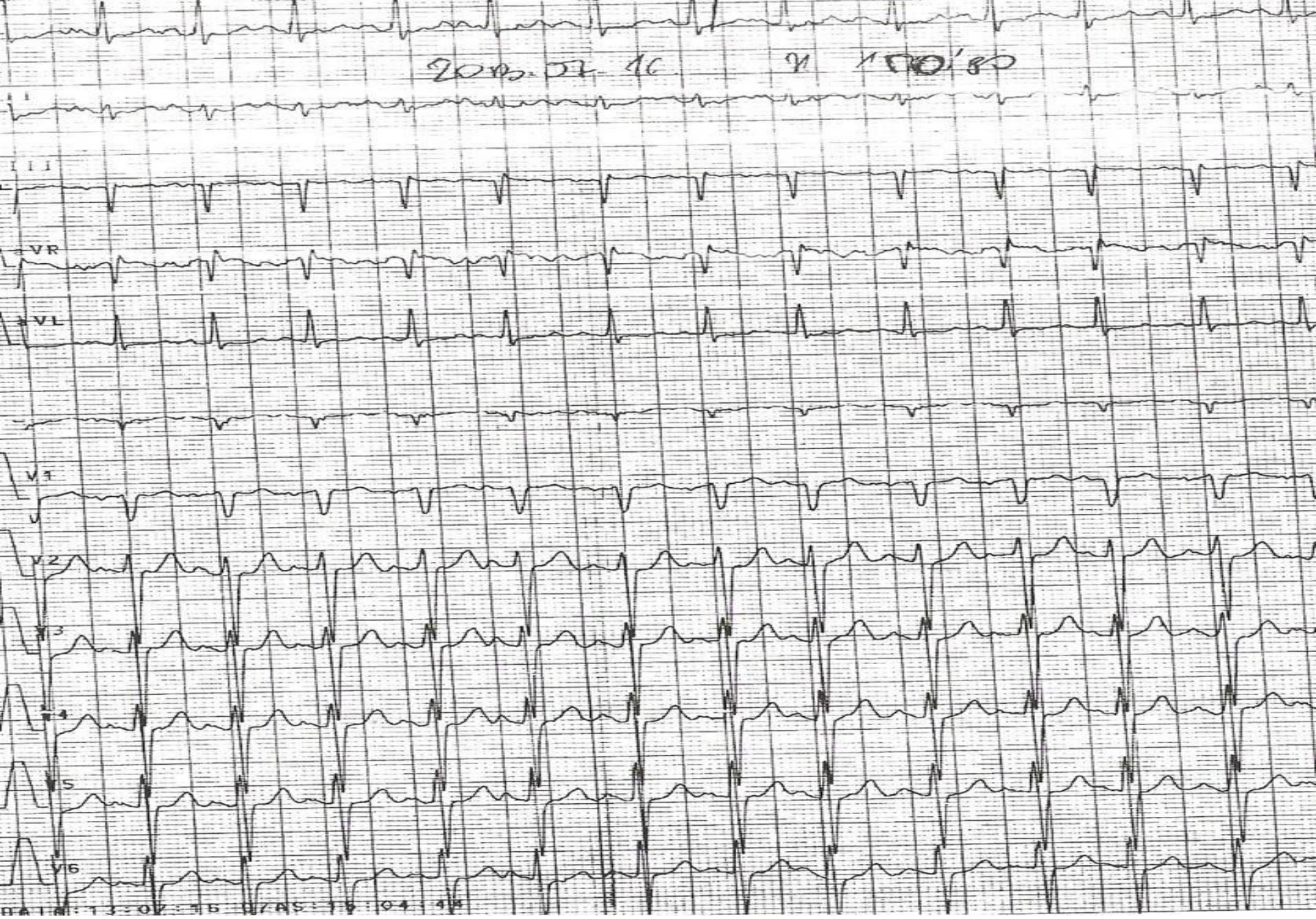

Rytm zatokowy, Częstoskurcz

Zespół preekscytacji

Migotanie przedsionków, Para pobudzeń komorowych (PRZESUŃ PASEK!!!)

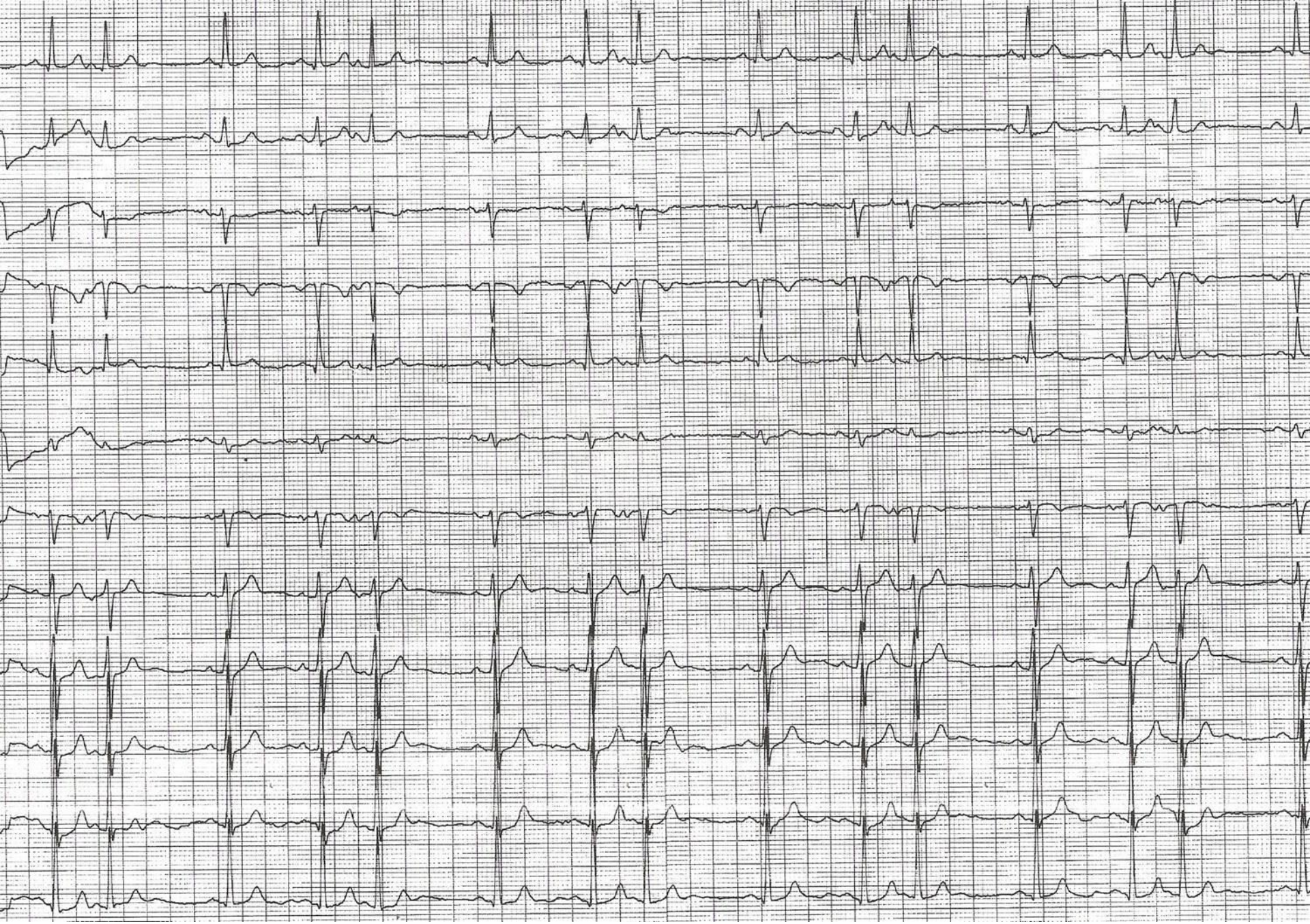

Pobudzenie dodatkowe nadkomorowe

Pobudzenie dodatkowe nadkomorowe

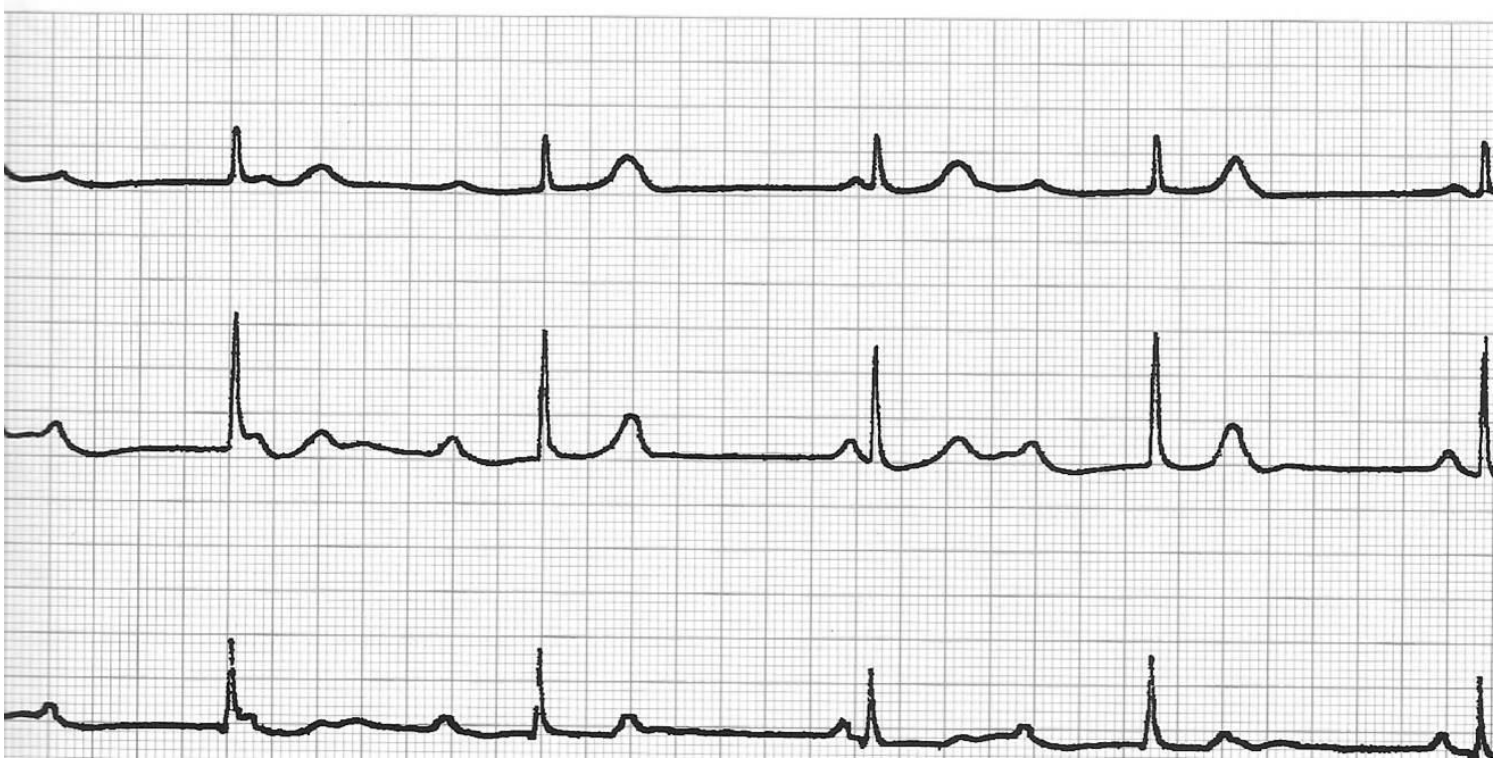

Rytm z łącza p-k, Bradykardia, Blok p-k III stopnia

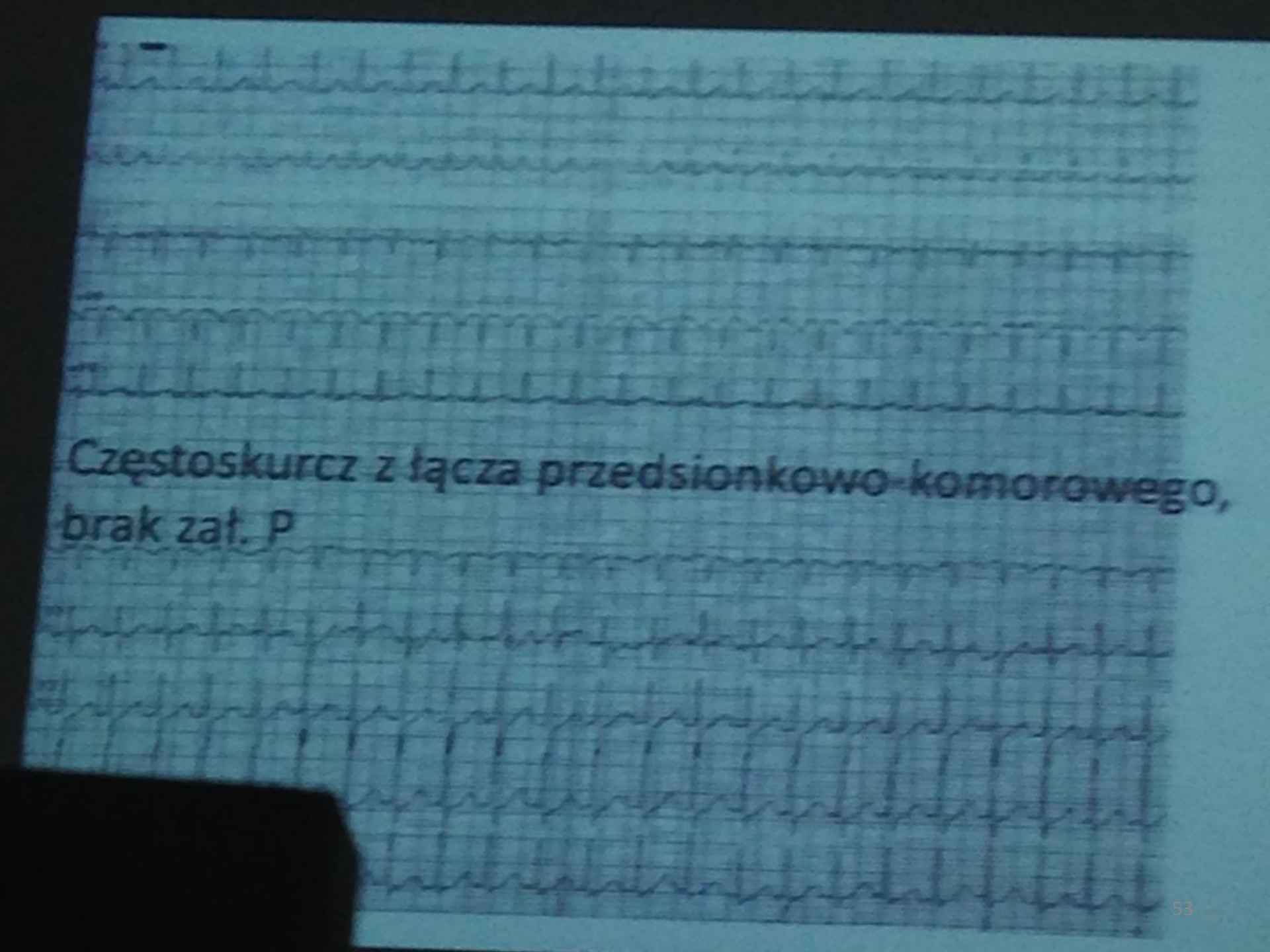

Częstoskurcz z łącza przedsionkowo-komorowego, brak zał. P

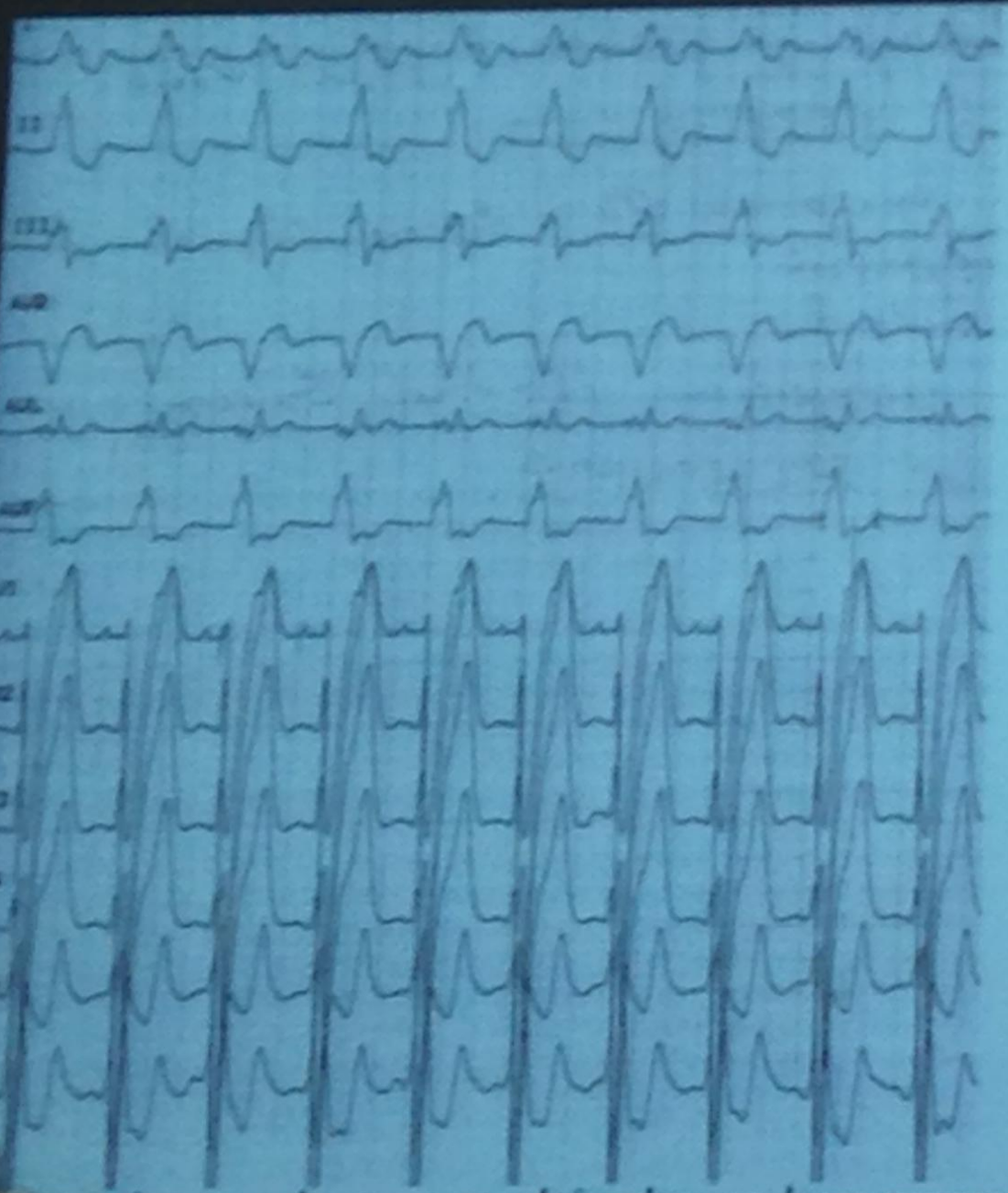

toskurcz z łącza przedsionkowo-komorowego + blok lewej odnogi p. Hisa

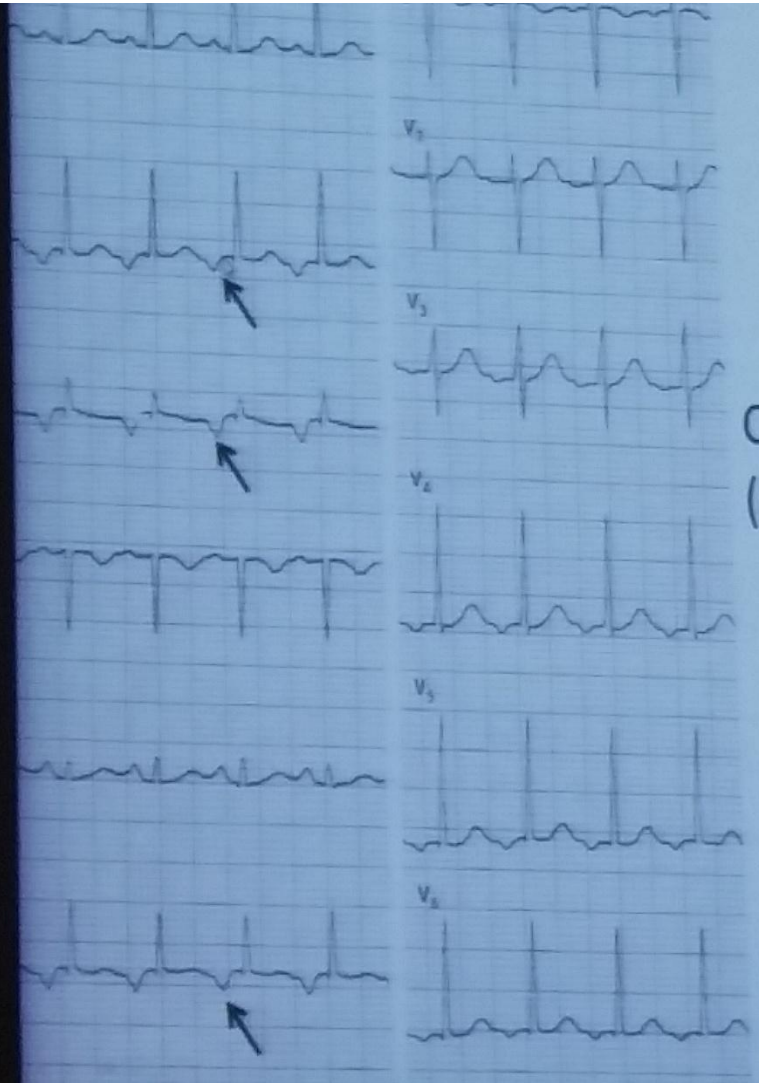

Częstoskurcz przedsionkowy
(dolnoprzedsionkowy)

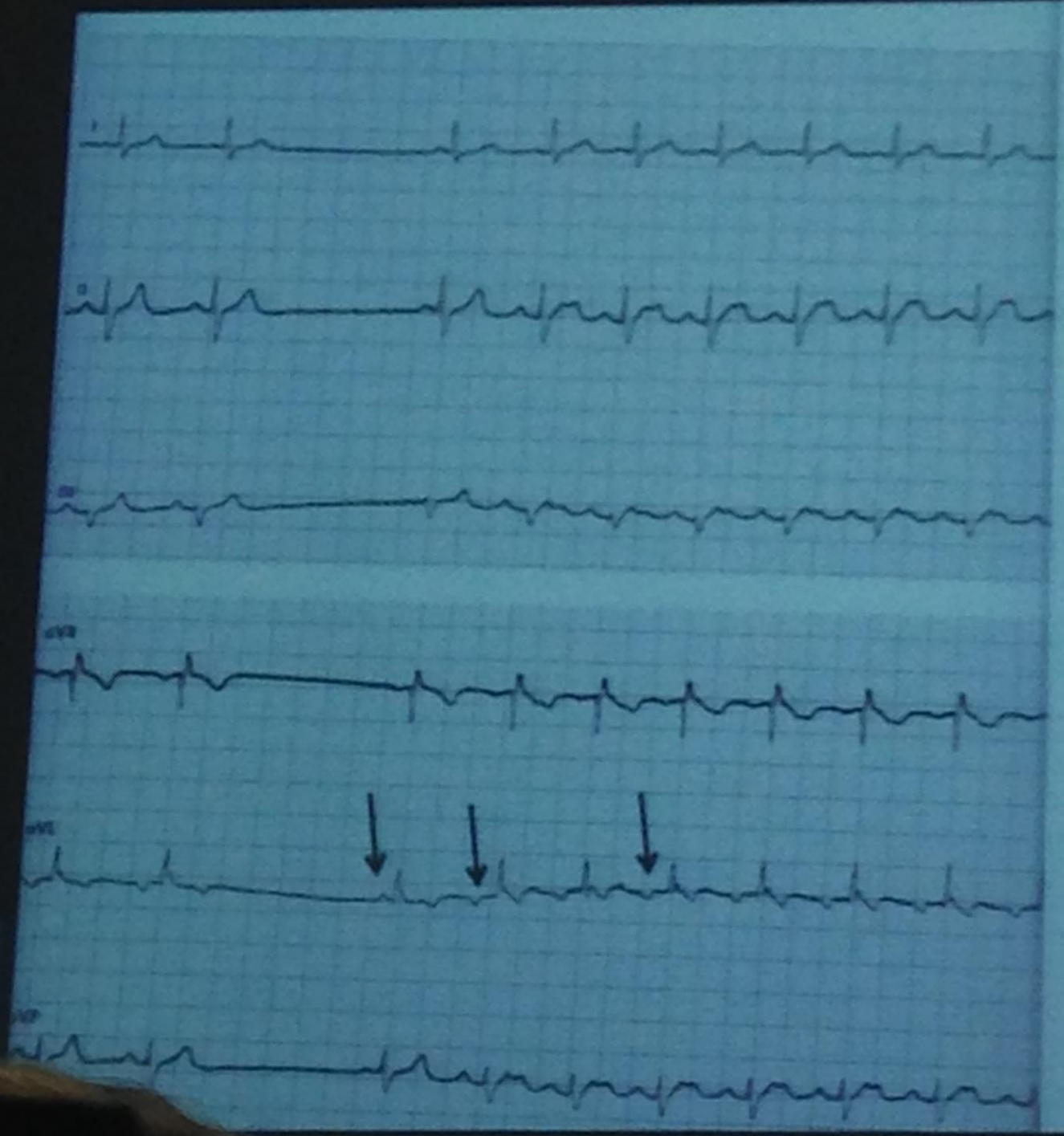

Częstoskurcz przedsionkowy

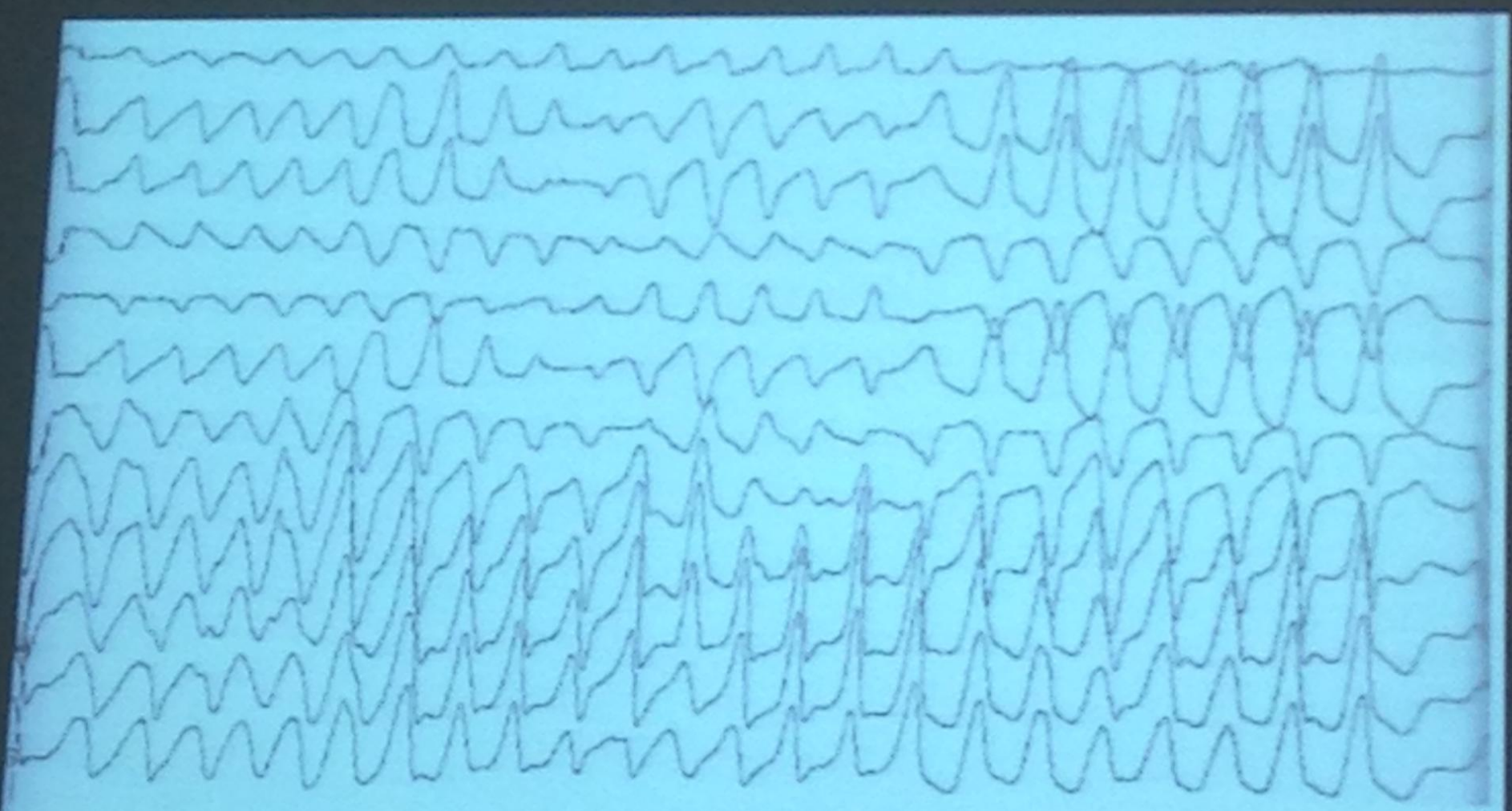

Częstoskurcz komorowy polimorficzny

Trzepotanie przedsionków

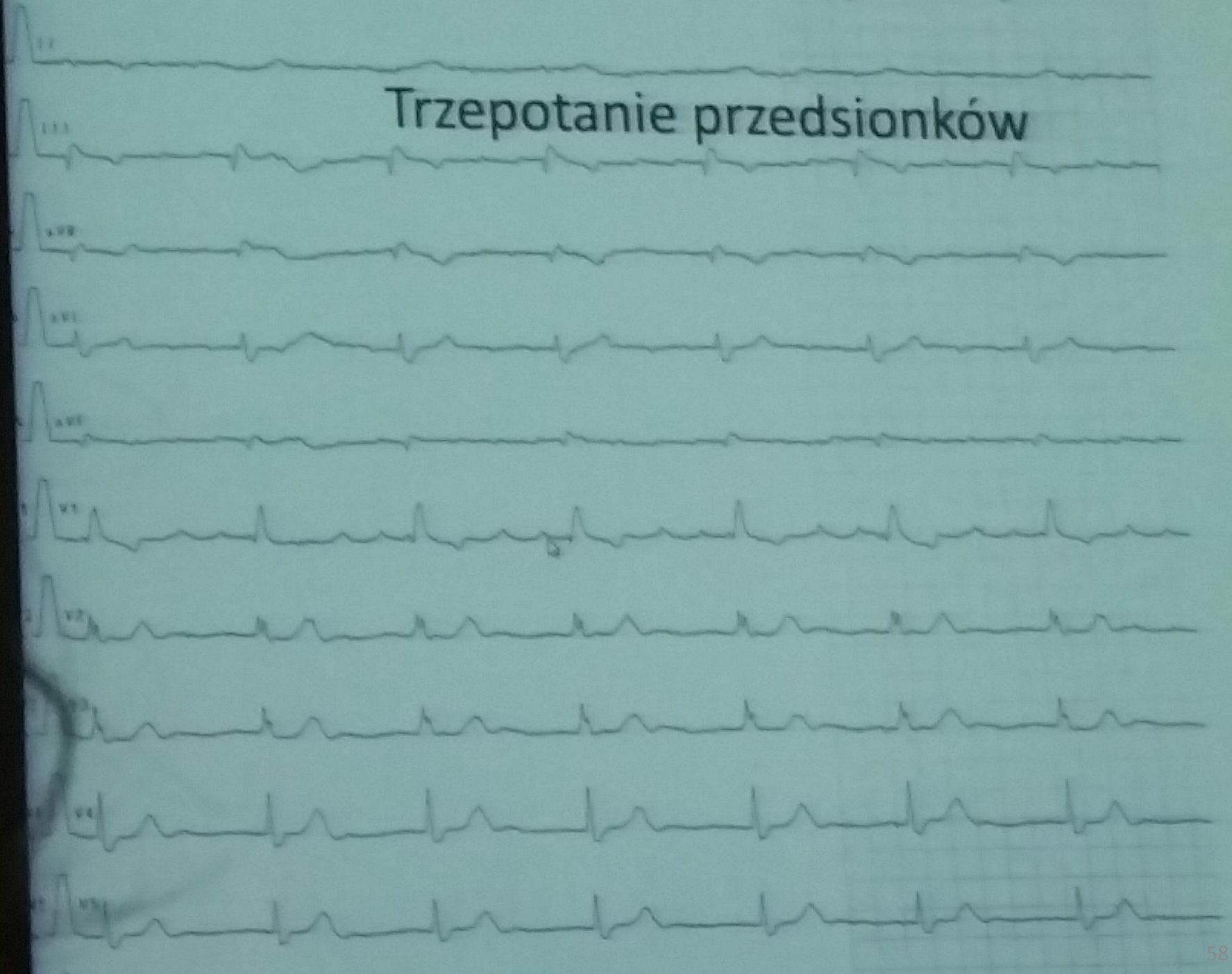

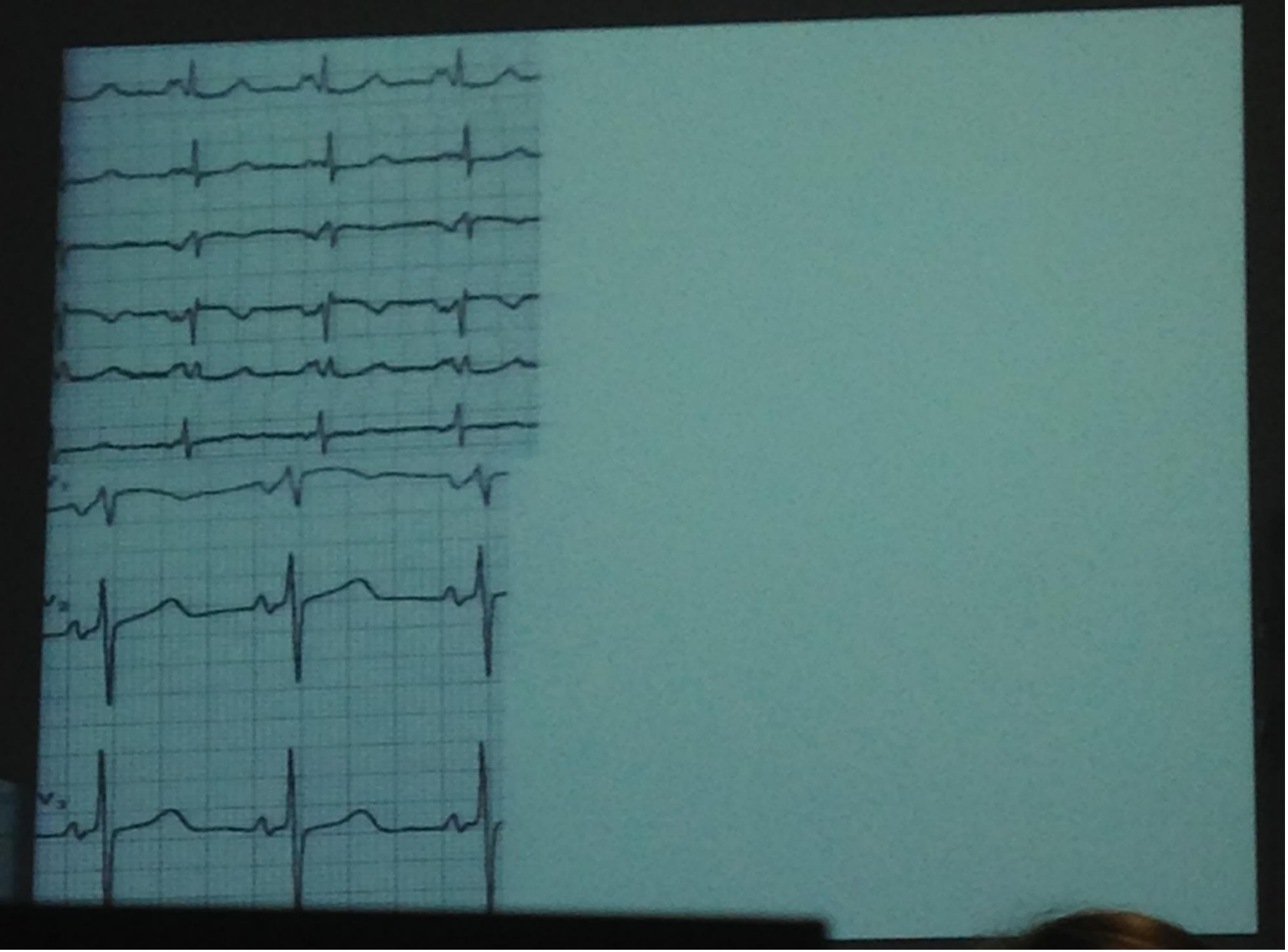

P mitrale

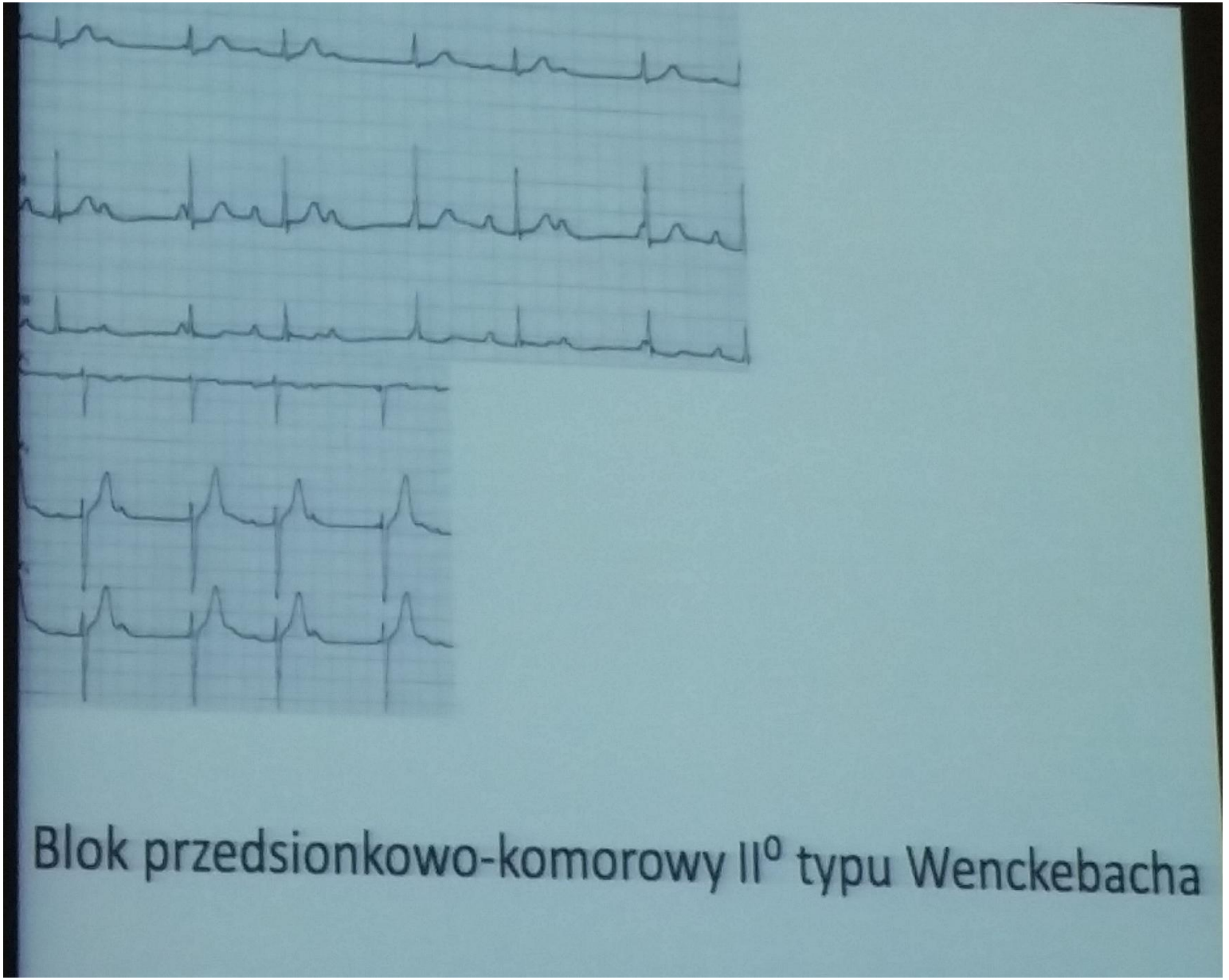

Blok przedsionkowo-komorowy II^{o} typu Wenckebacha

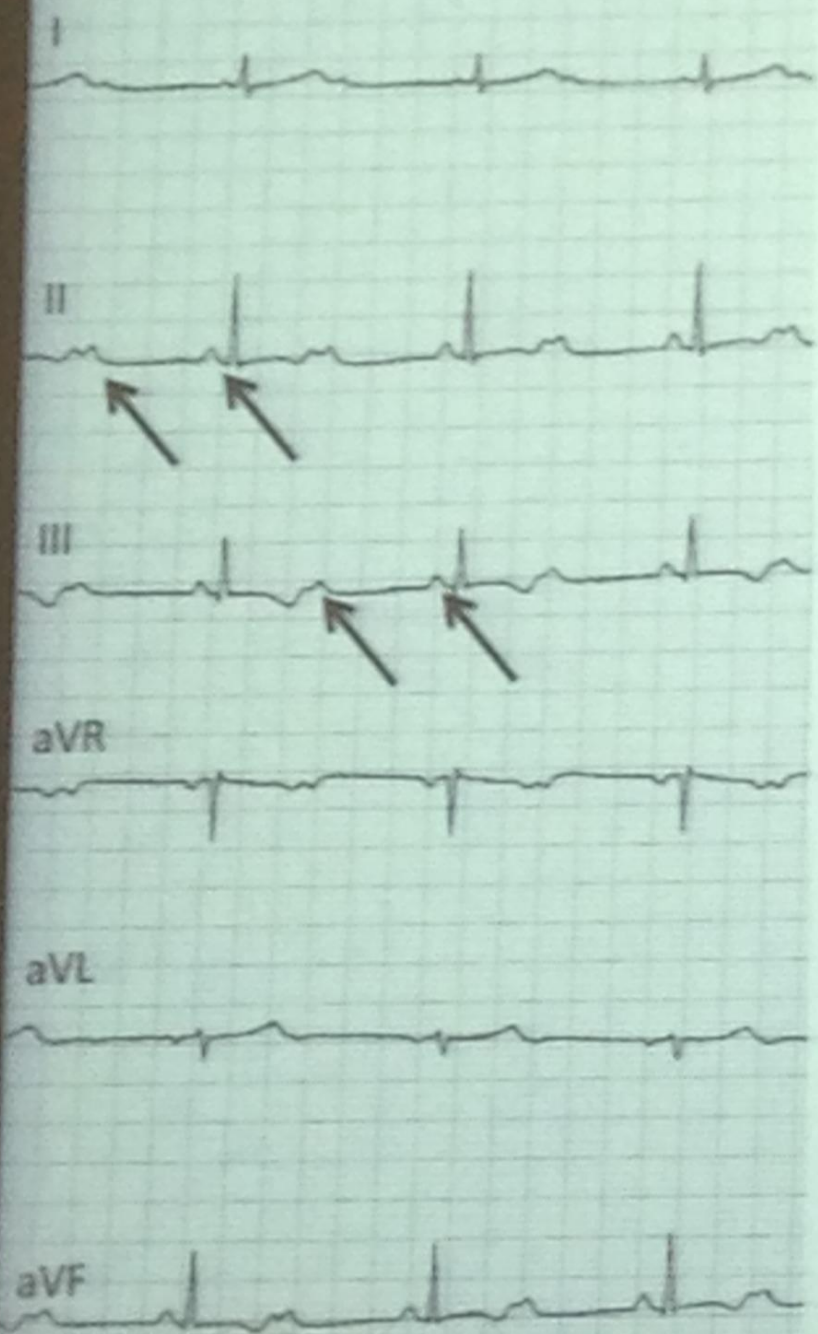

Blok p-k II^{o} typu Mobitz

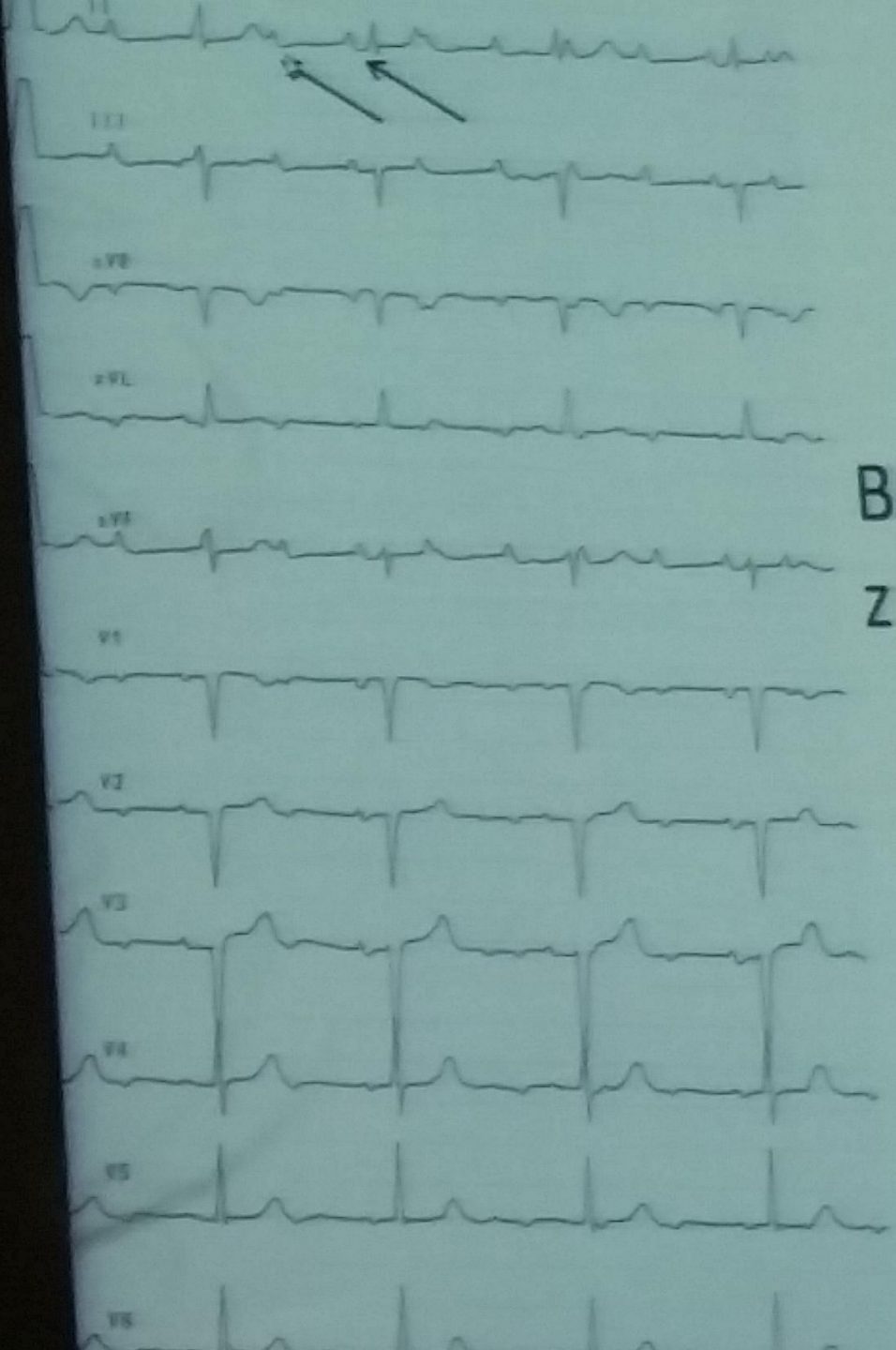

Blok p-k III^{0}. Zastępczy rytm z łącza p-k

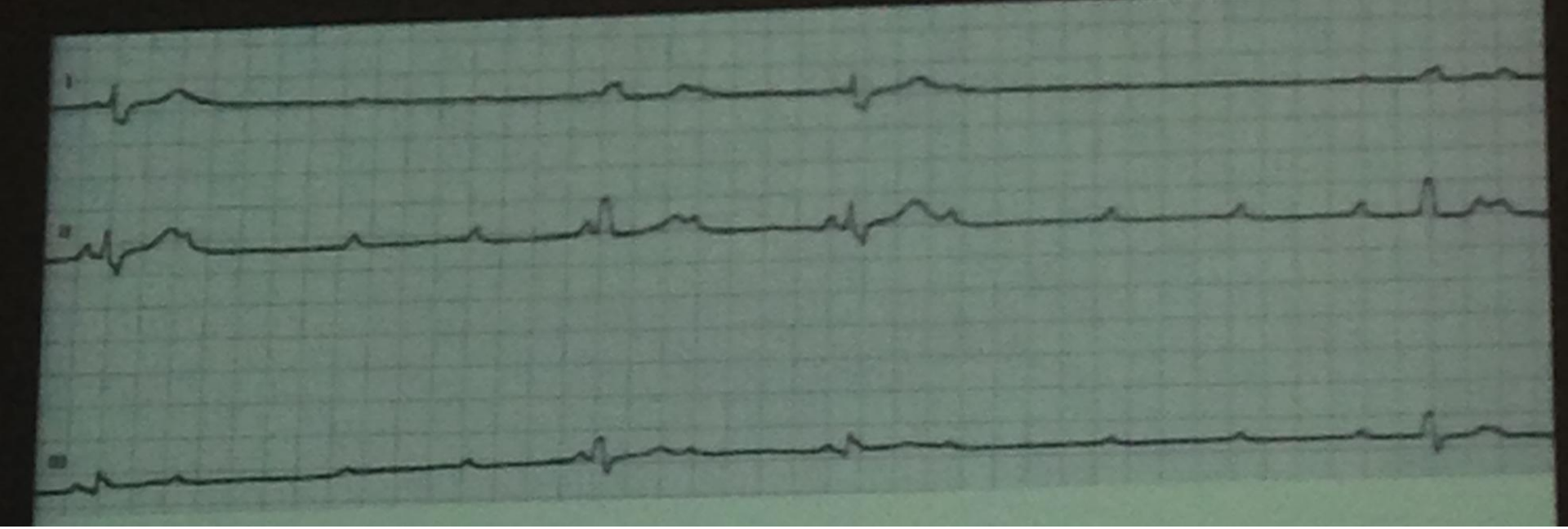

Rytm zatokowy, blok p-k II, Pobudzenie dodatkowe komorowe

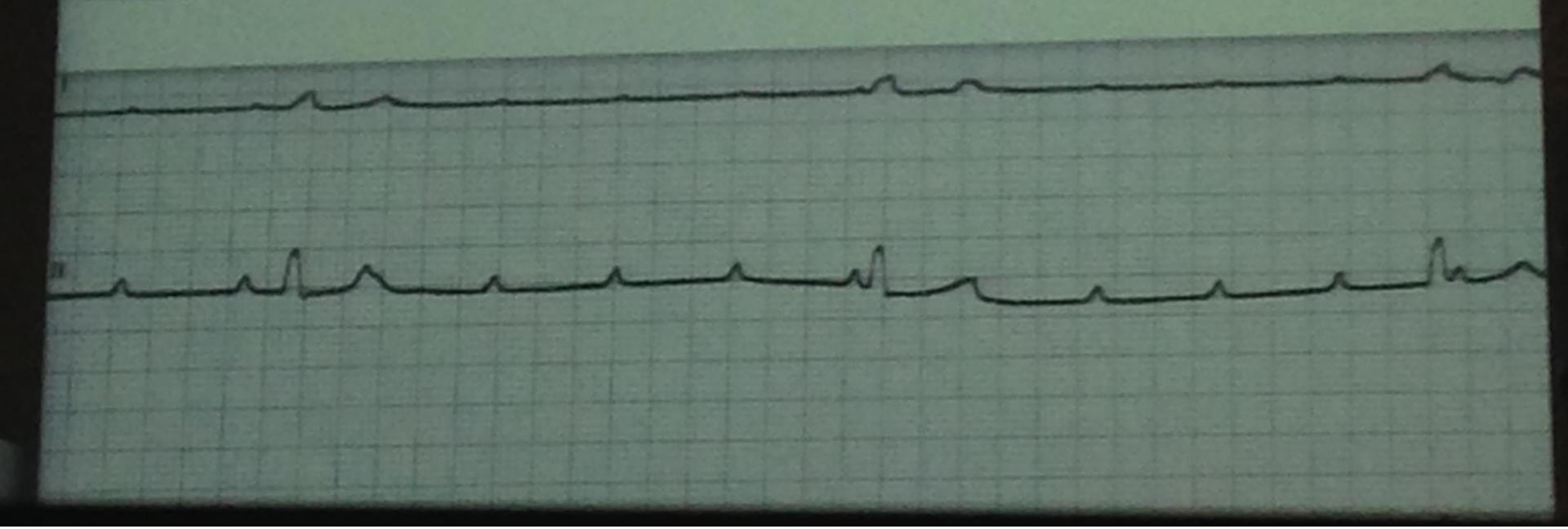

Rytm zatokowy, blok p-k III, Rytm komorowy

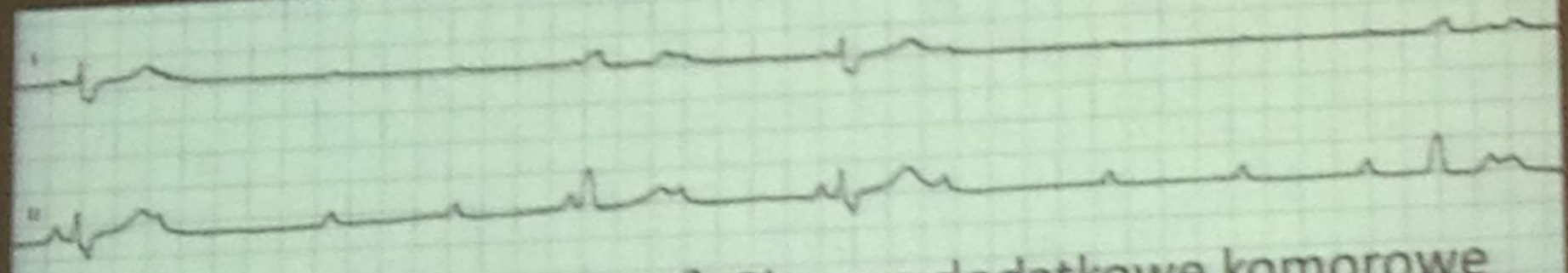

Rytm zatokowy. Blok p-k II °. Skurcze dodatkowe komorowe (zastępcze pobudzenia komorowe)

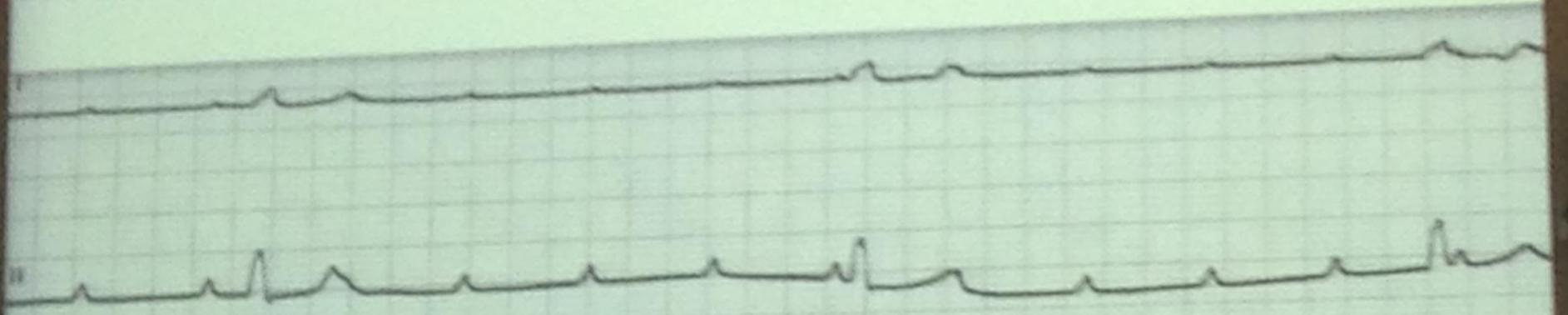

Rytm zatokowy. Blok p-k III°. Zastępczy rytm komorowy

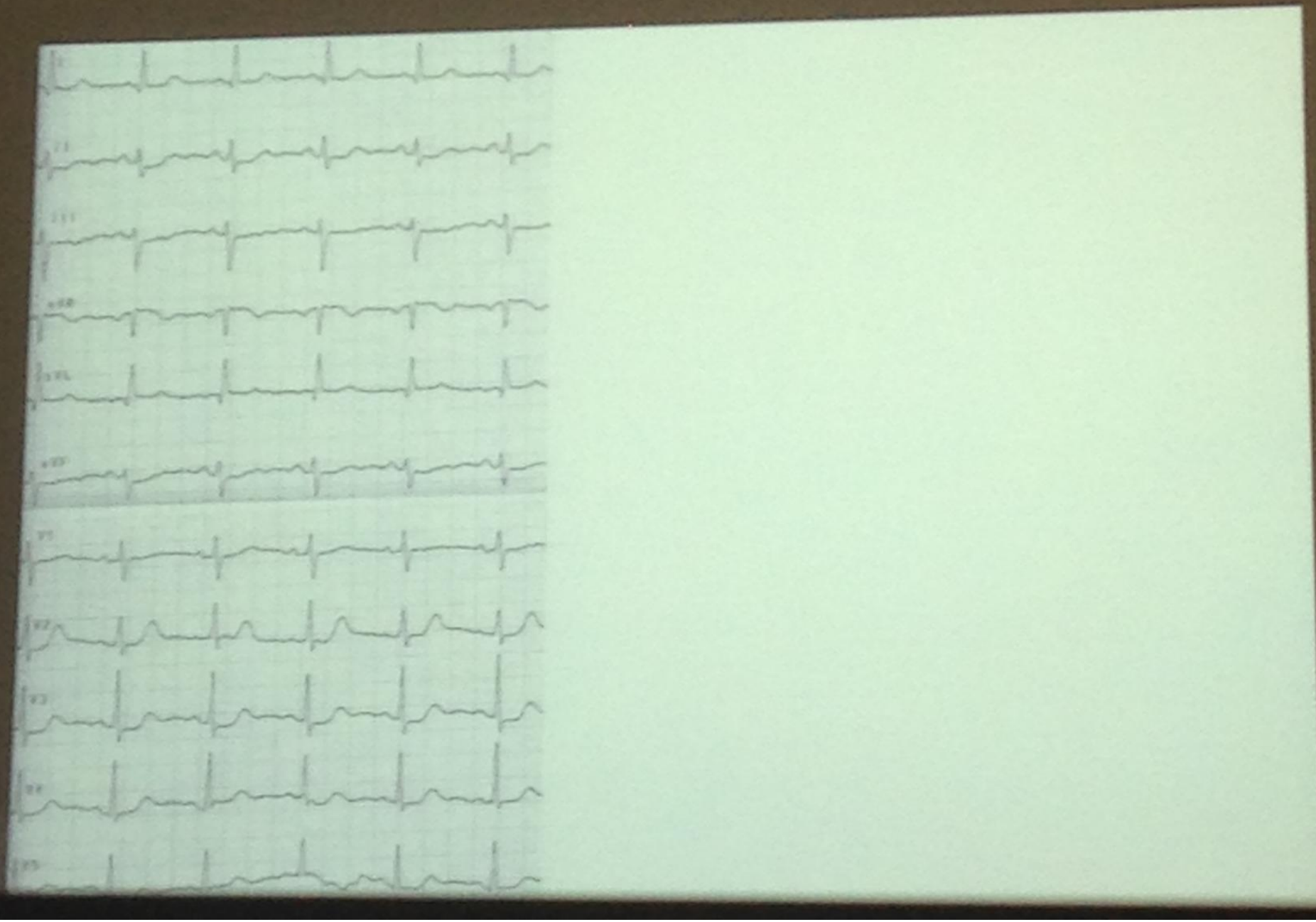

Blok przedniej wiązki lewej odnogi

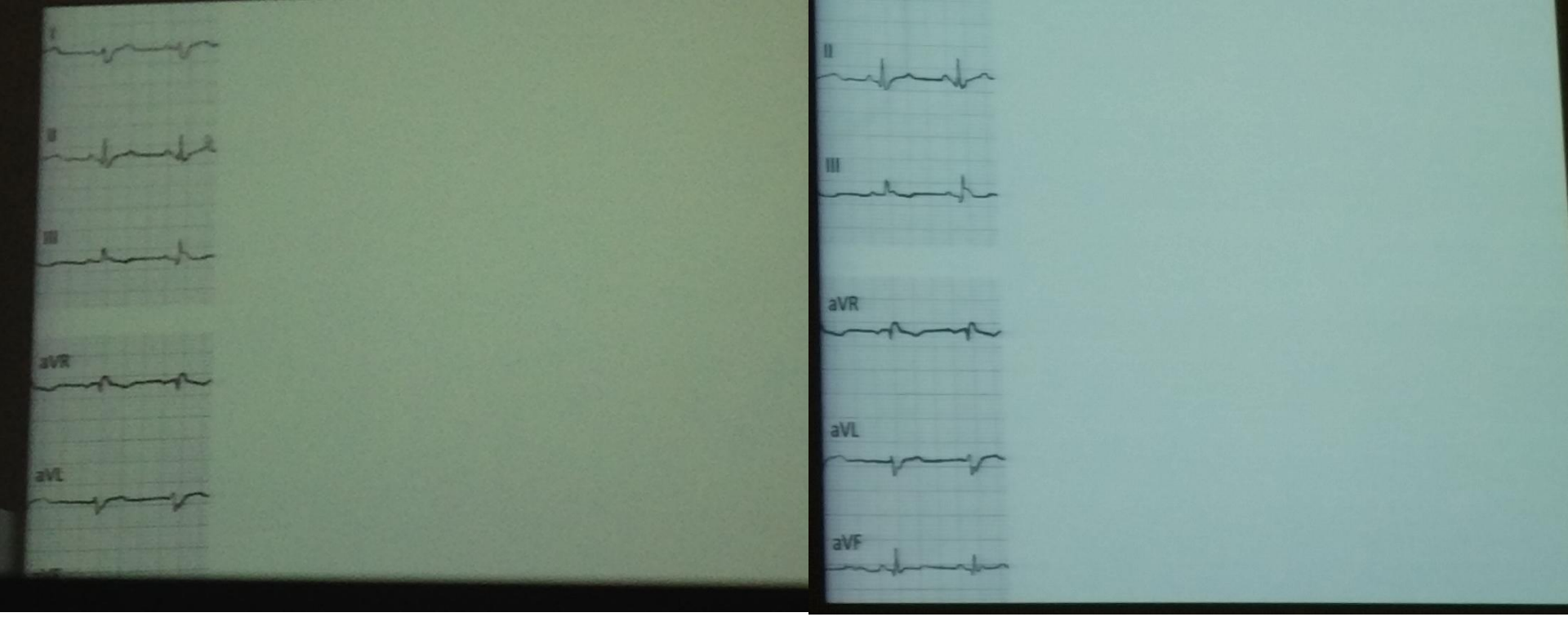

Blok tylnej wiązki lewej odnogi

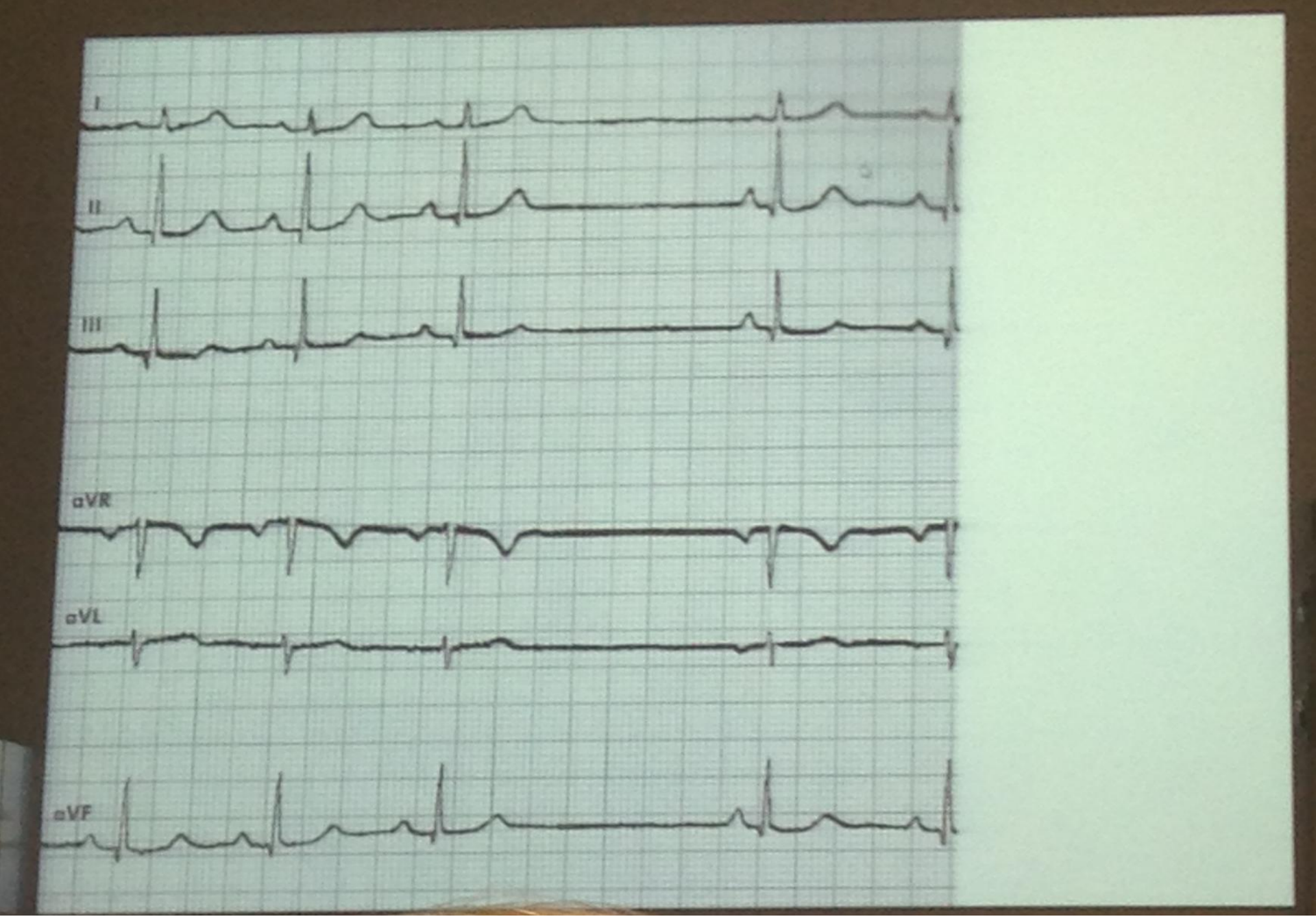

Rytm zatokowy, Blok zatokowo-przedsionkowy II stopnia

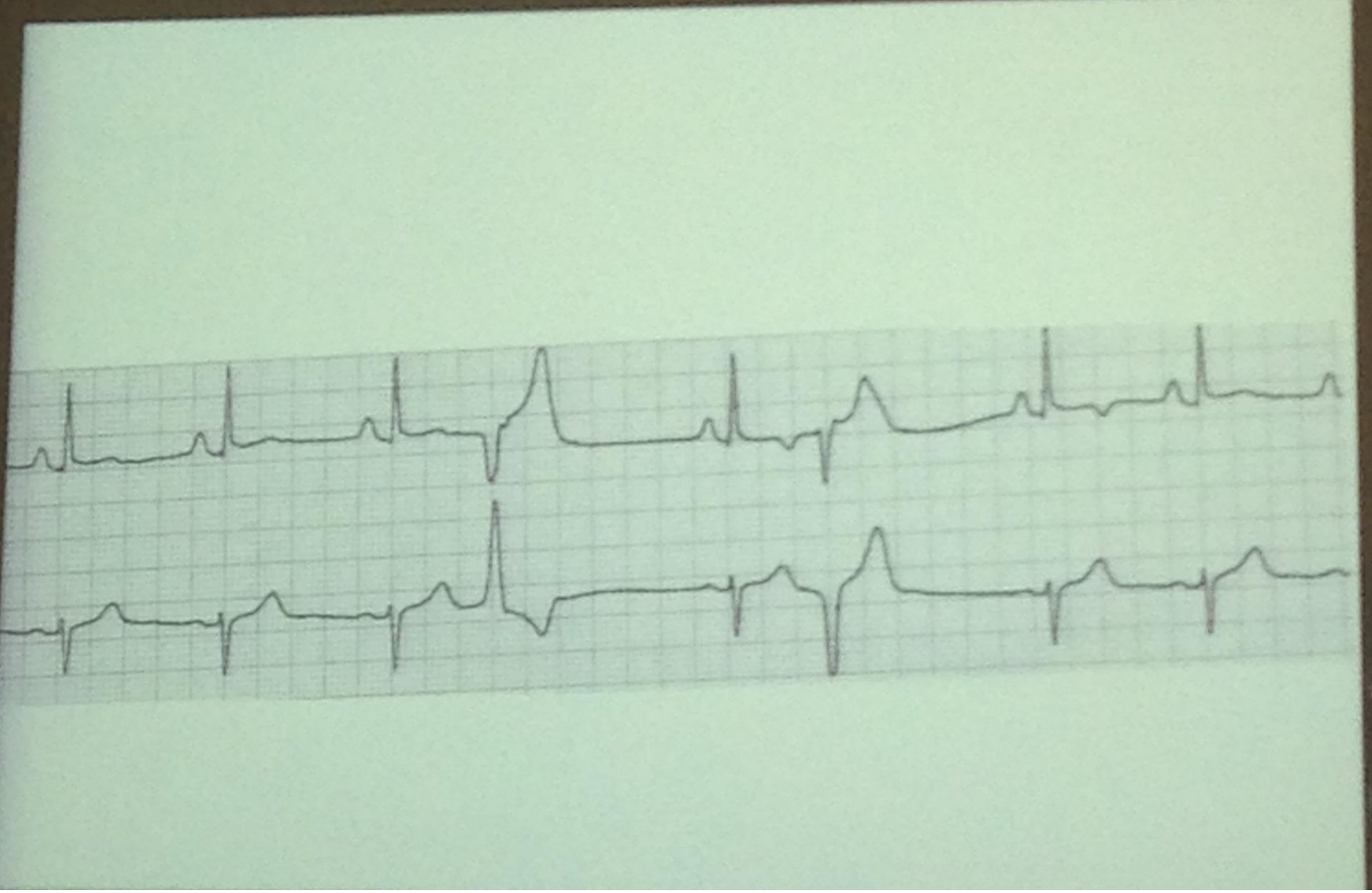

Dodatkowe pobudzenia komorowe (wielokształtne)

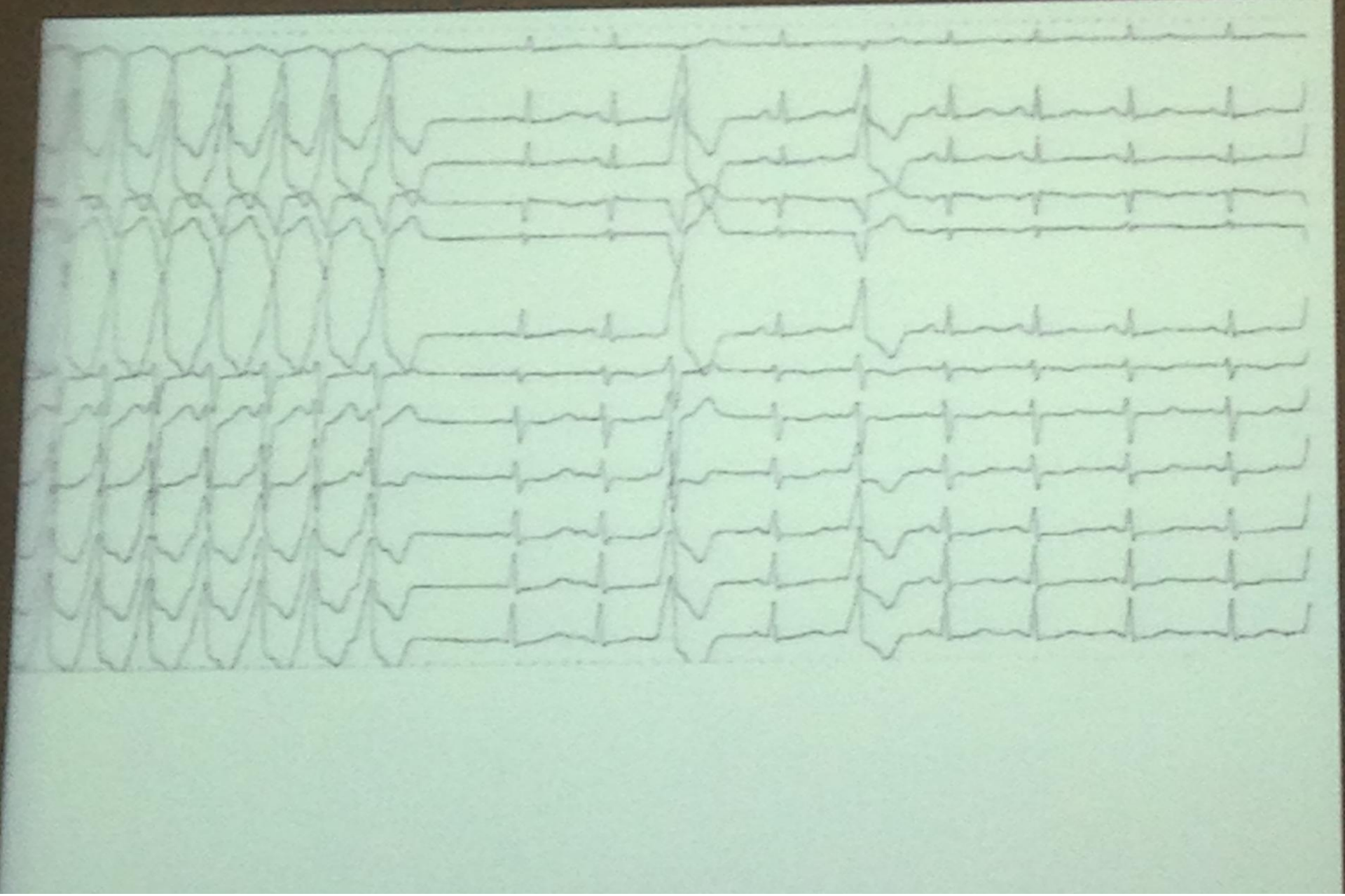

Rytm komorowy, Częstoskurcz, Rytm zatokowy, Dodatkowe pobudzenie komorowe

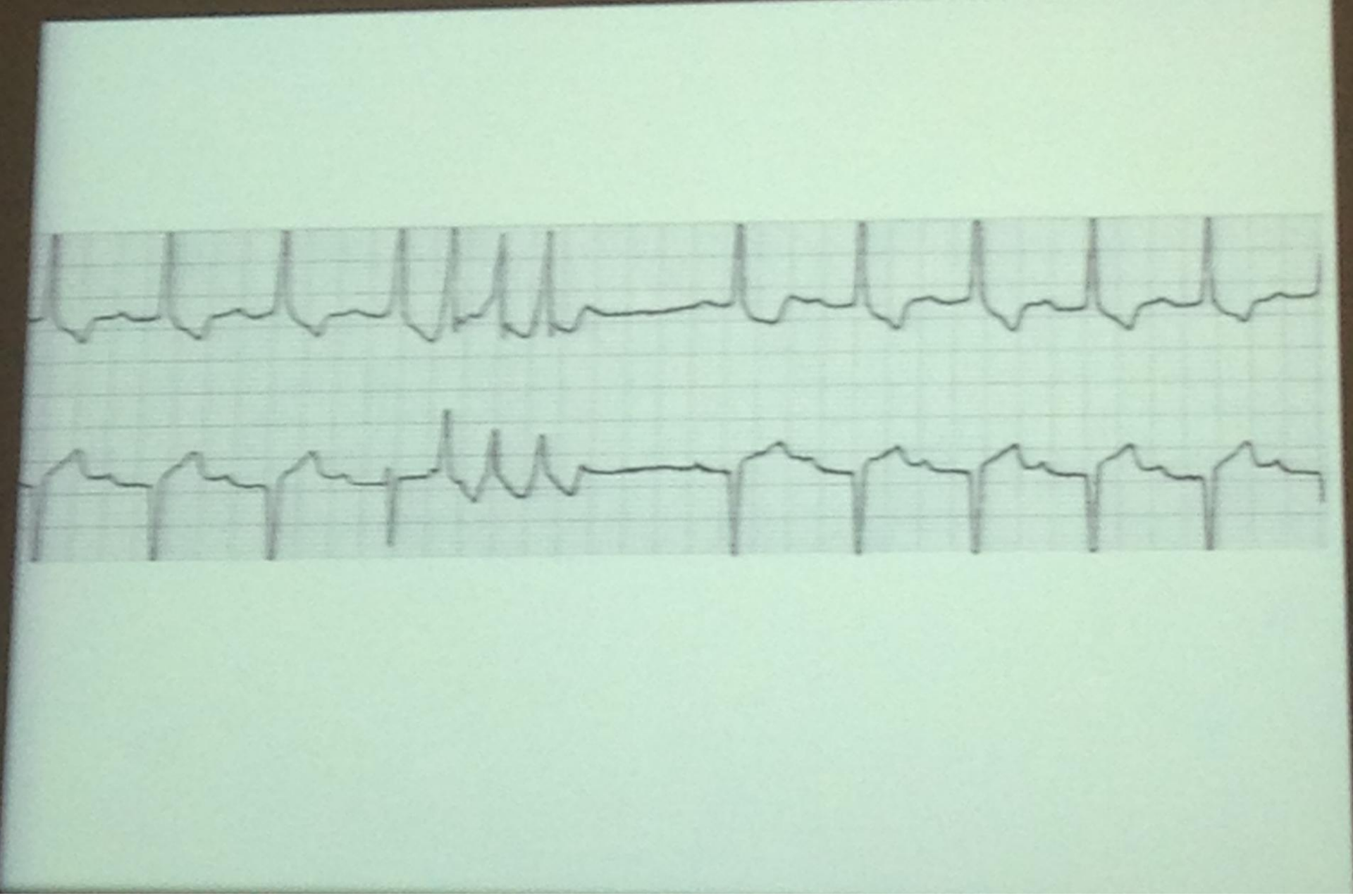

Rytm komorowy, Częstoskurcz (salwa)

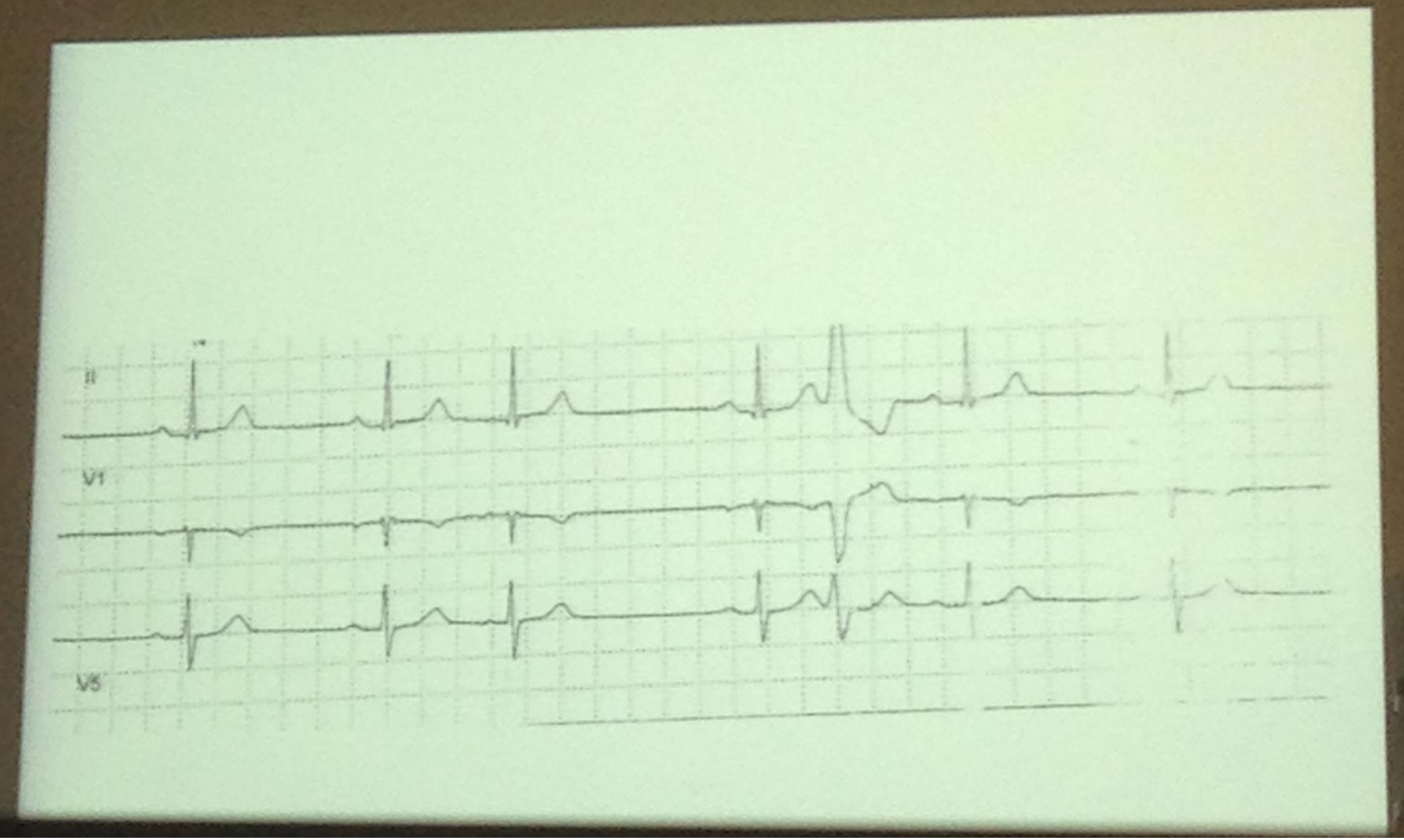

Przedwczesne pobudzenie komorowe typu R/T

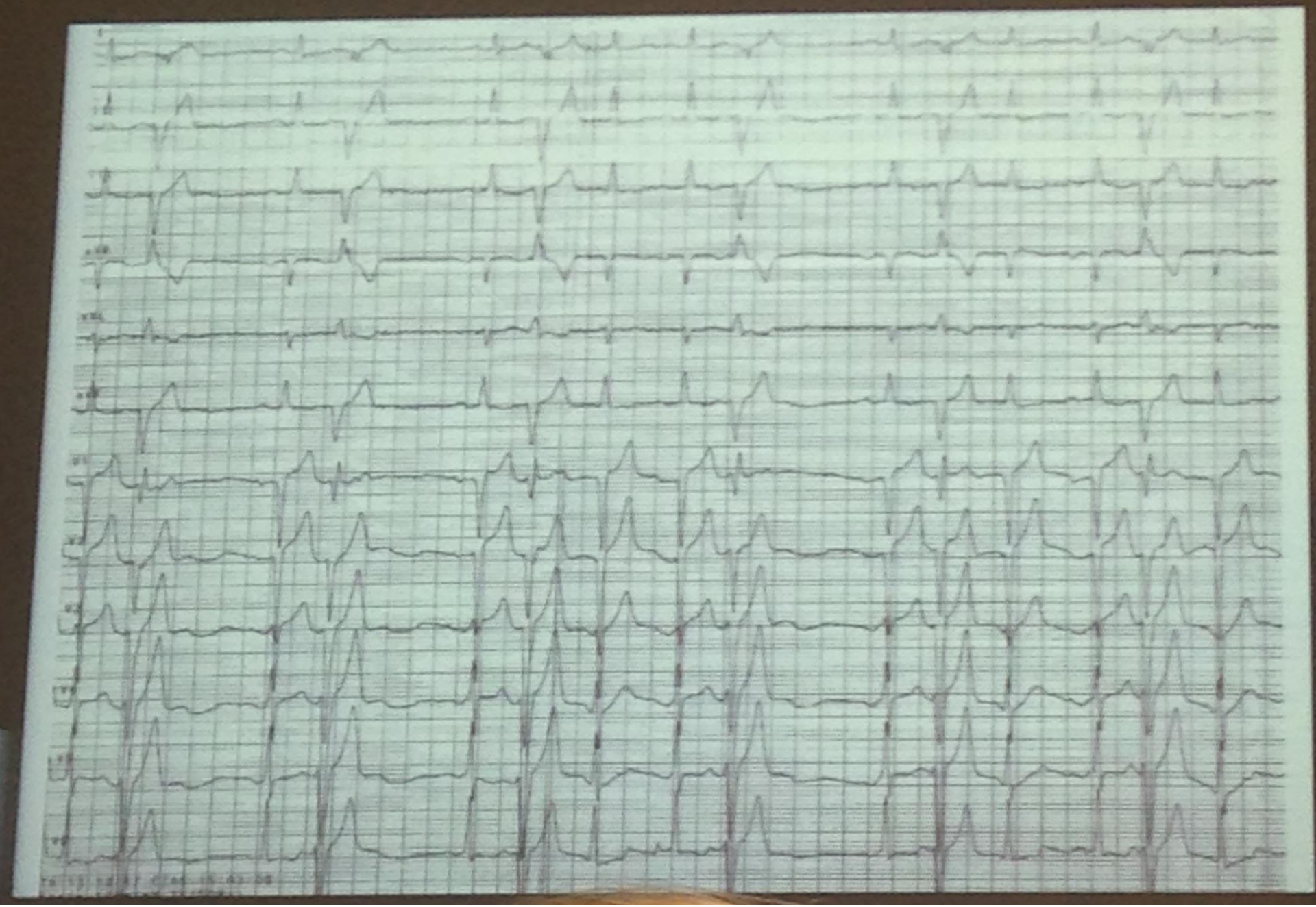

Pobudzenie dodatkowe komorowe: bigeminia i „wtrącone”

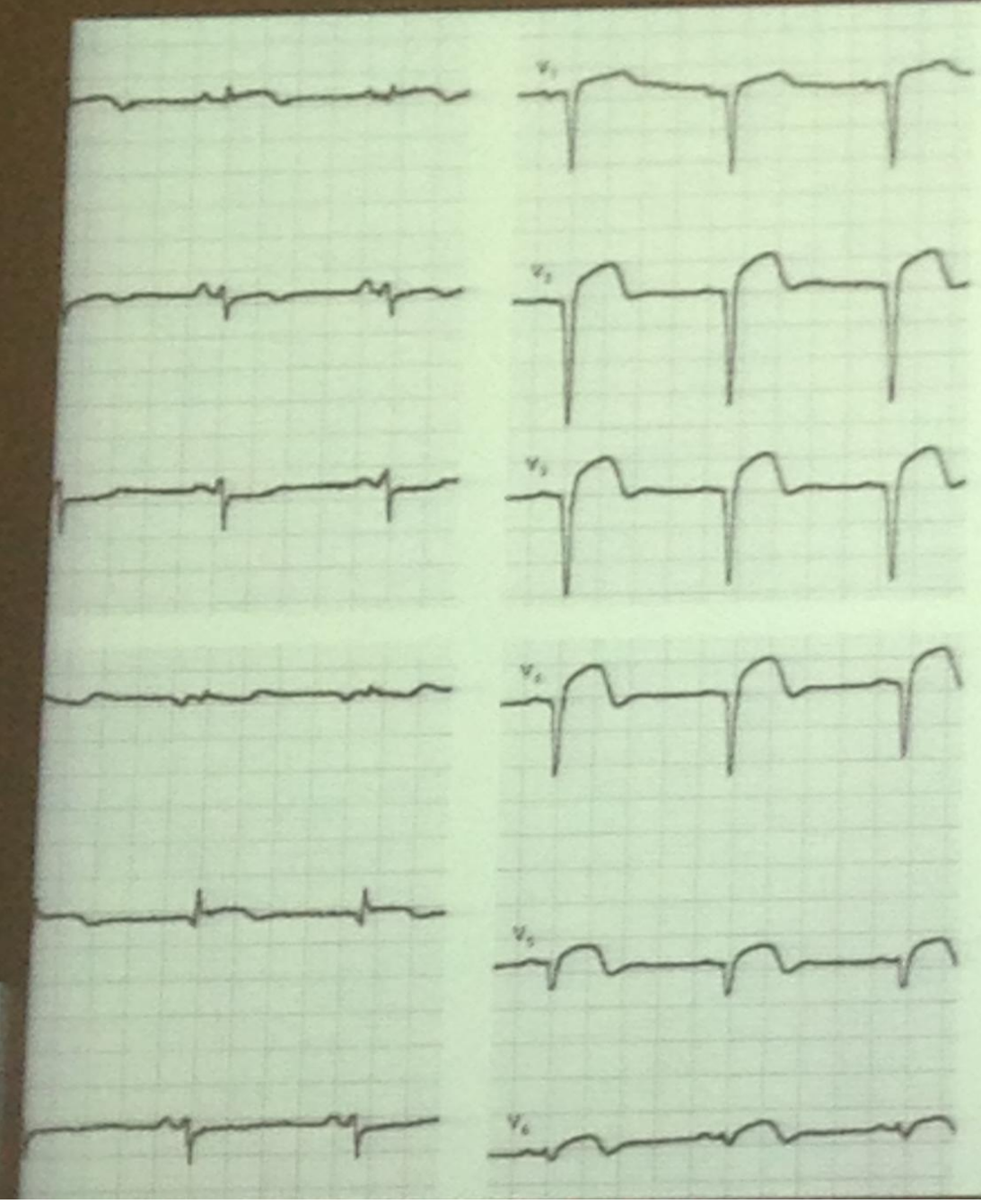

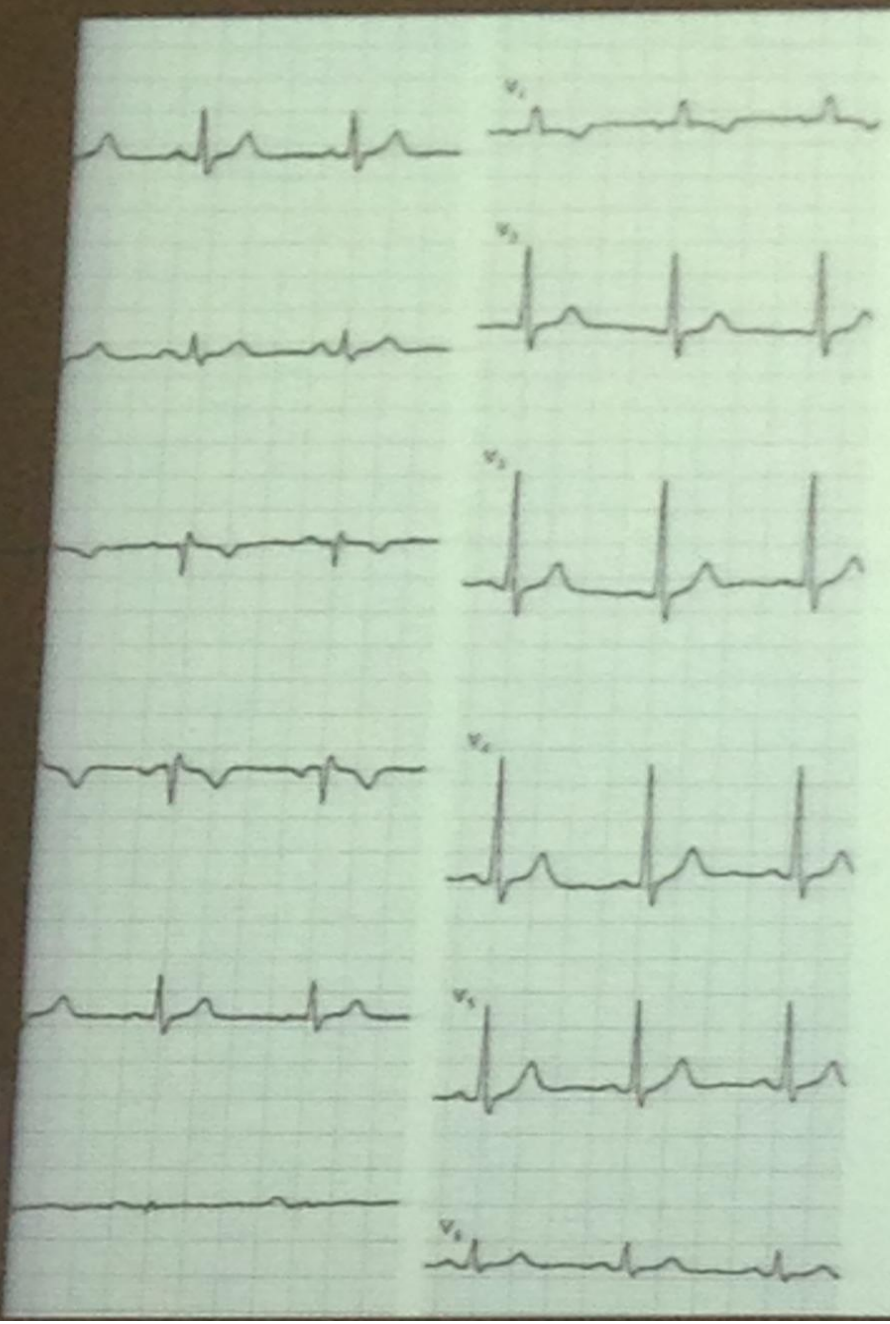

OZW – zawał ściany tylnej

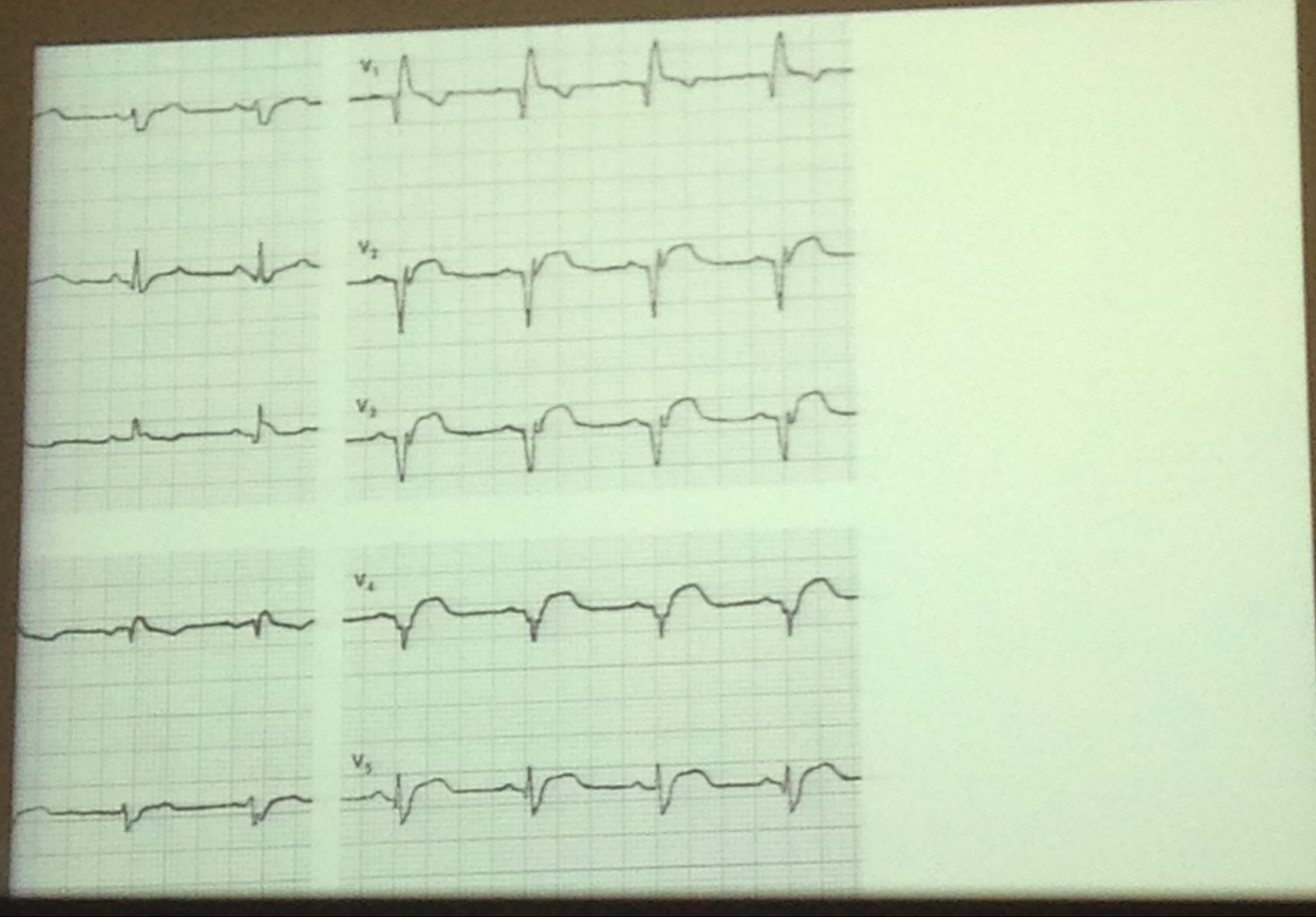

OZW, RBBB, blok tylnej wiązki lewej odnogi pęczka Hisa

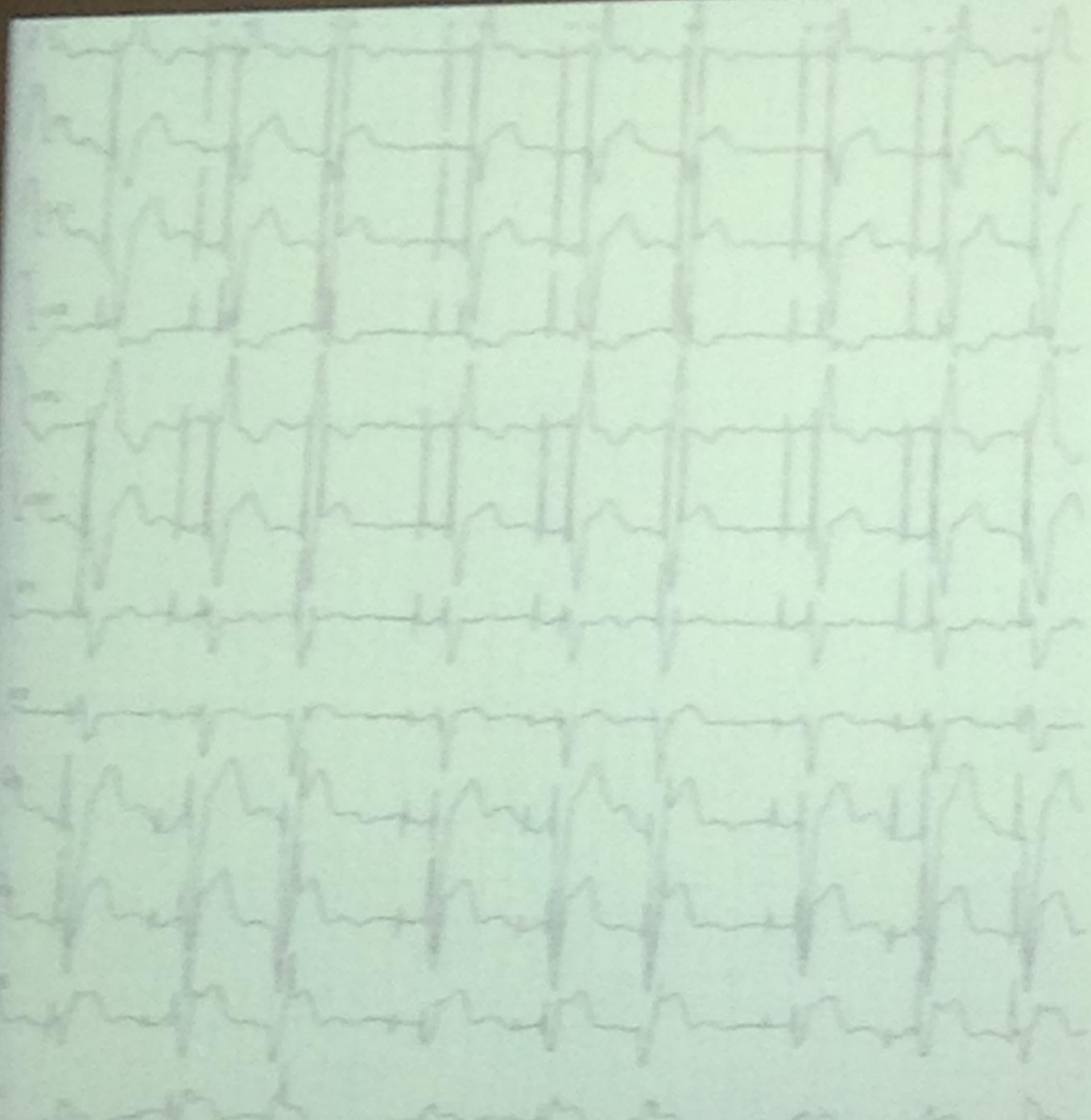

Rytm z rozrusznika

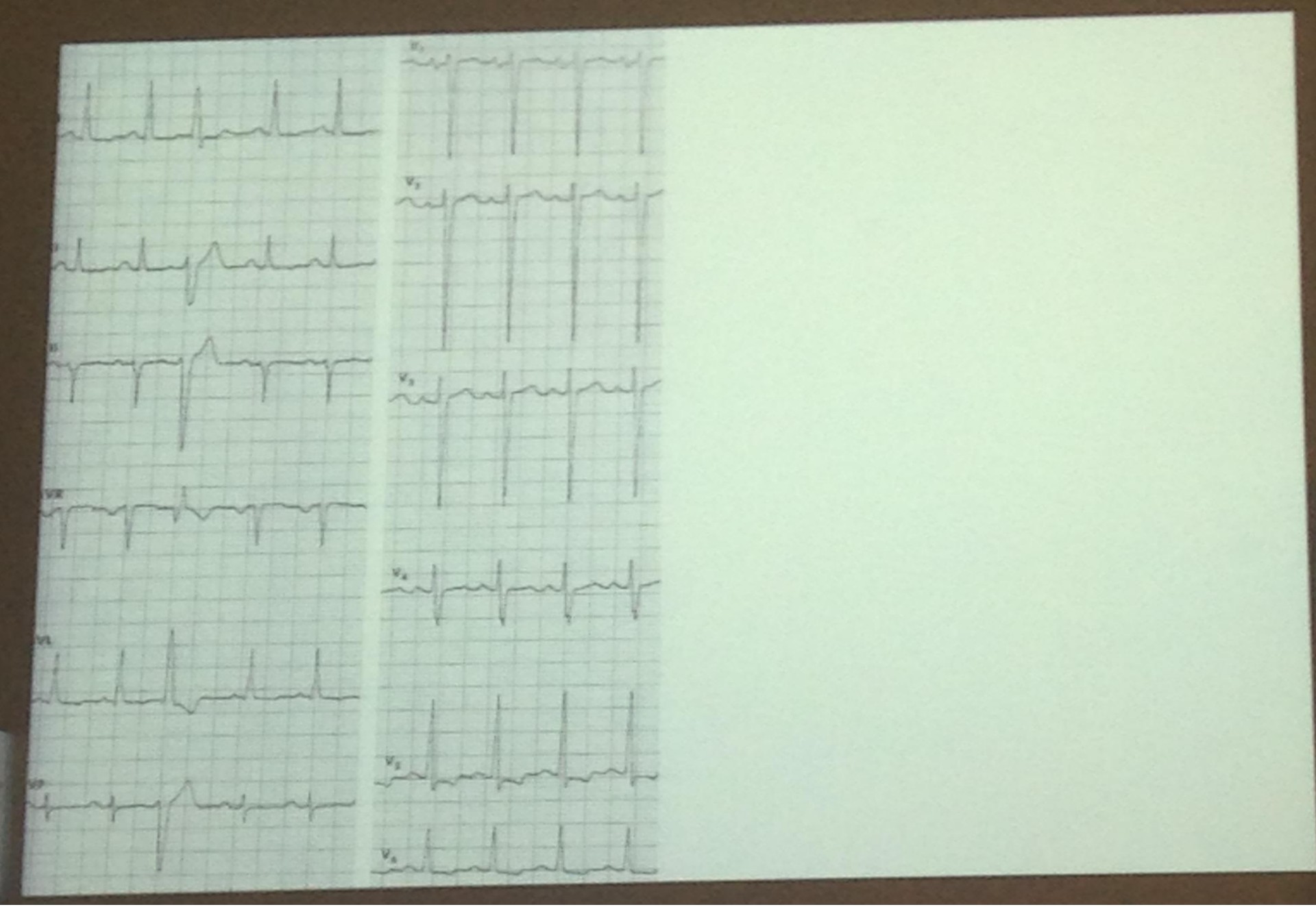

Przerost lewej komory, Rytm zatokowy, Dodatkowe pobudzenie komorowe

Przerost prawej komory

Trzepotanie przedsionków, Zahamowanie zatokowe, Rytm z łącza p-k